

Alopecia em paciente masculino: um diagnóstico inusitado

Hospital de Força Aérea do Galeão – HFAG

Fernando Alves de Araújo Neto

Natália de Oliveira Menezes

Elisabete Dias Rocha

Marina Nakao Calmeto

Ana Cristina Silva Carneiro Pitrez

Lidiane Pereira Marques

Caso Clínico



Masculino
40 anos



**"Queda de cabelo nas
costeletas há 6 meses"**



Prurido
Queimação



Hipotireoidismo



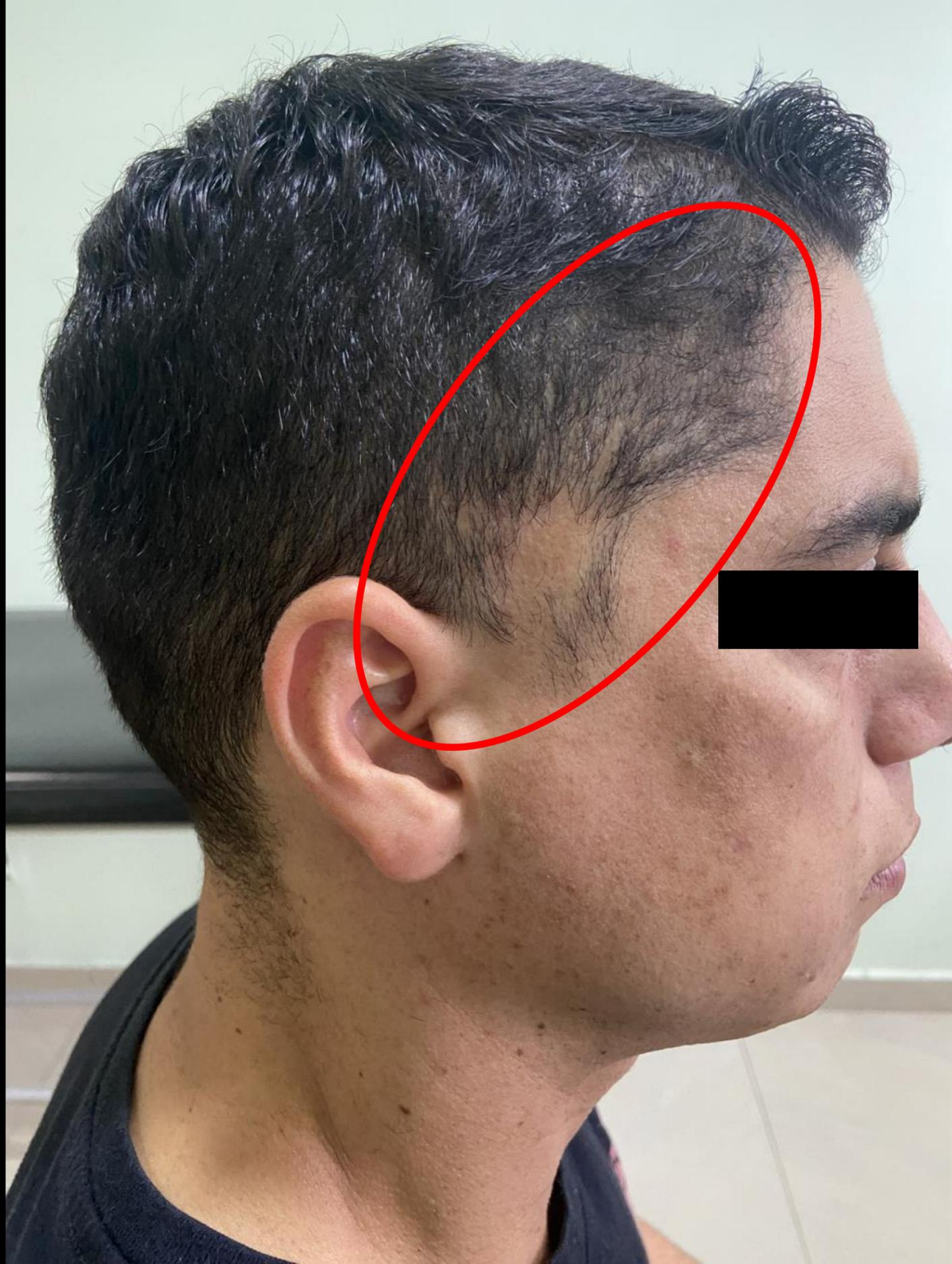

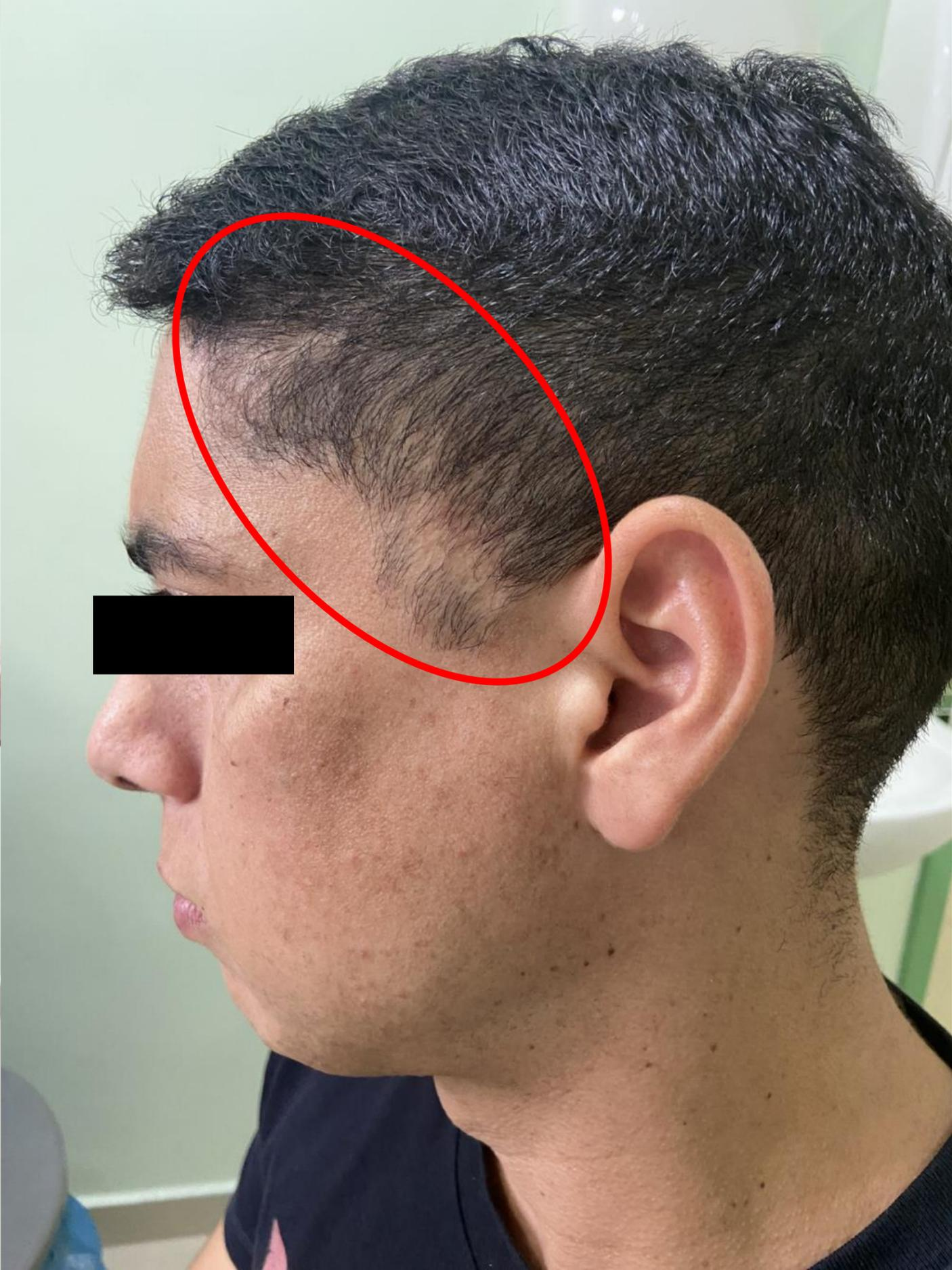

Hipótesis diagnósticas

Alopecia areata?

Alopecia fibrosante frontal?

Líquen plano pilar?











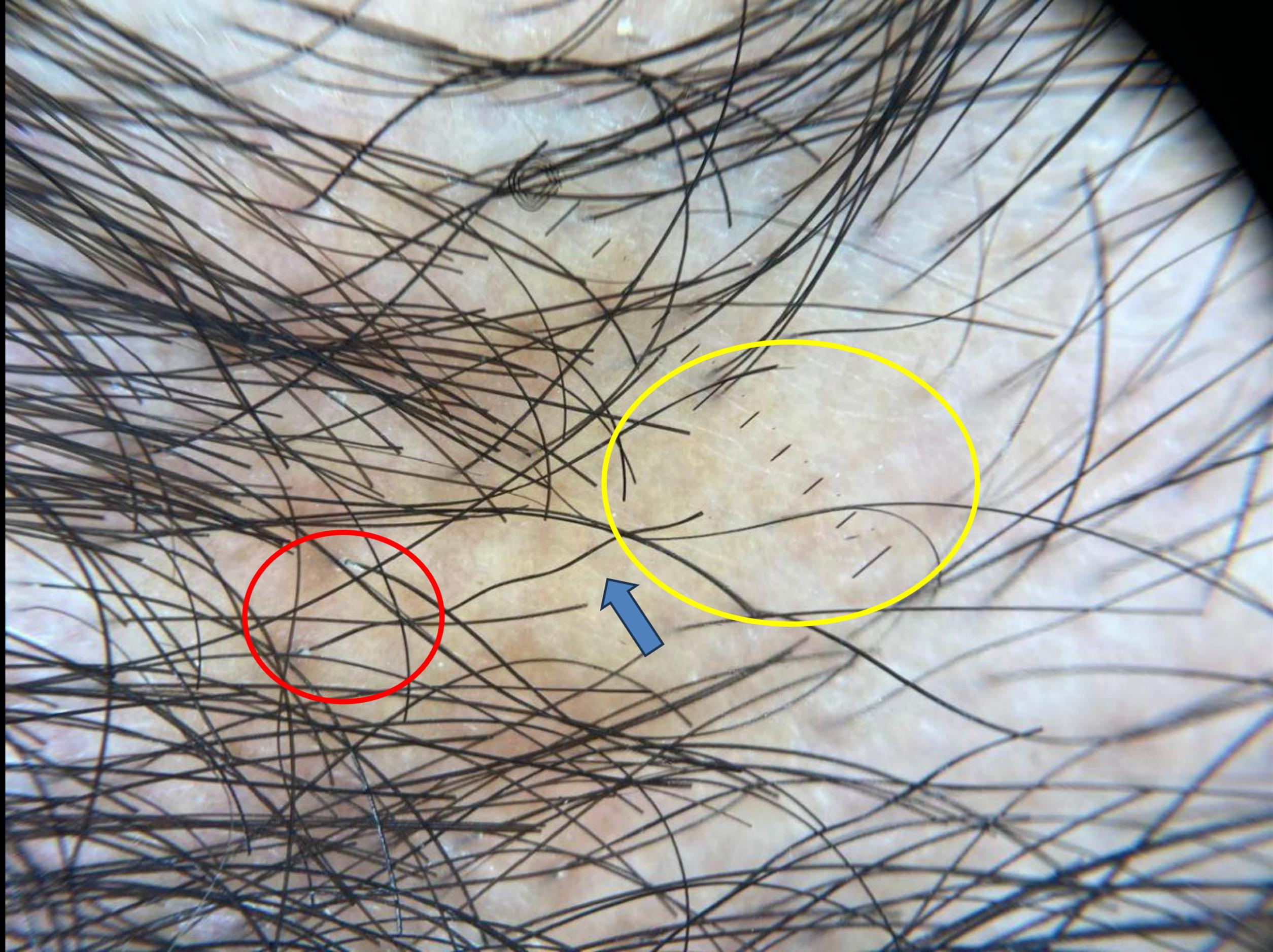

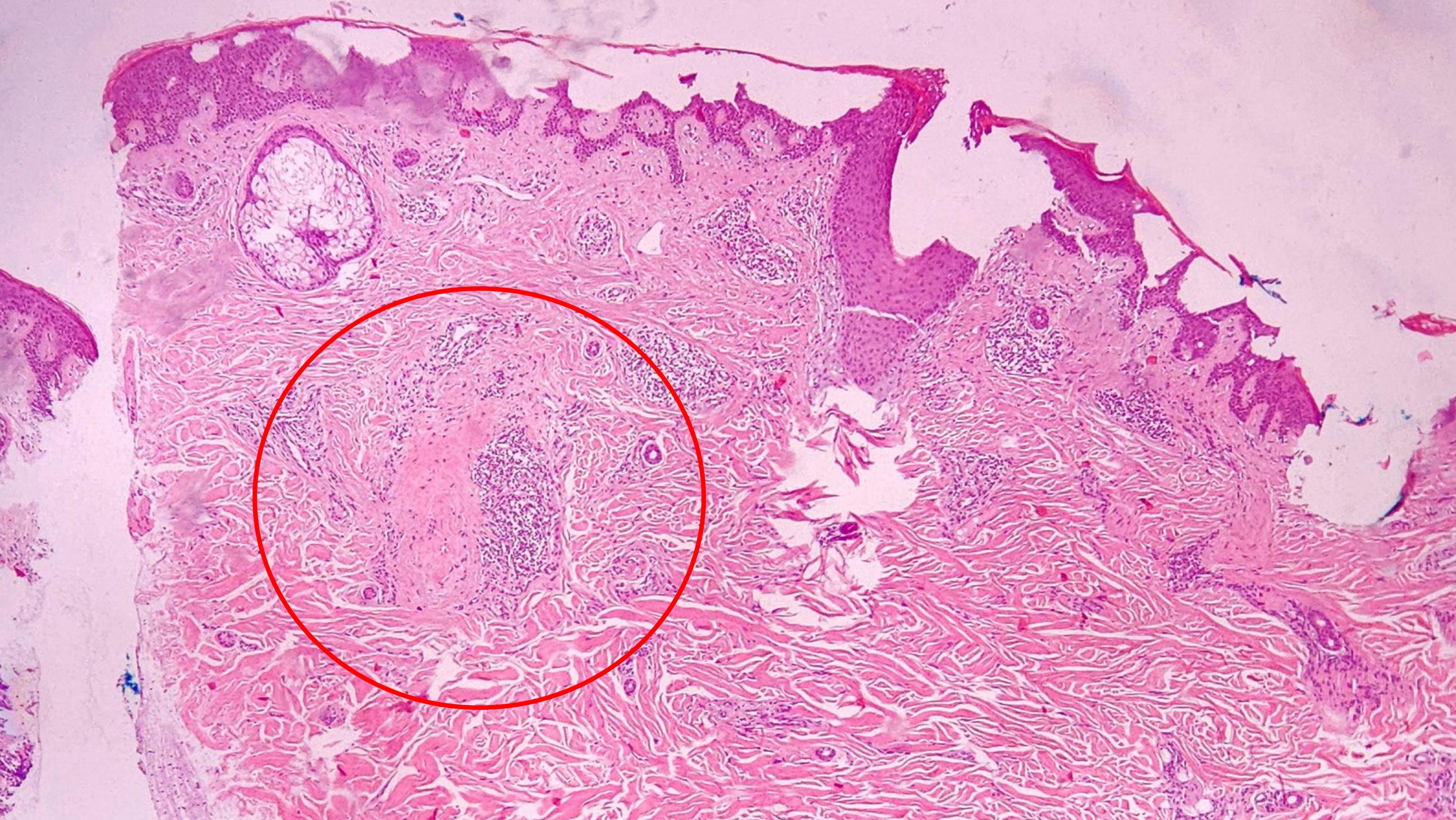

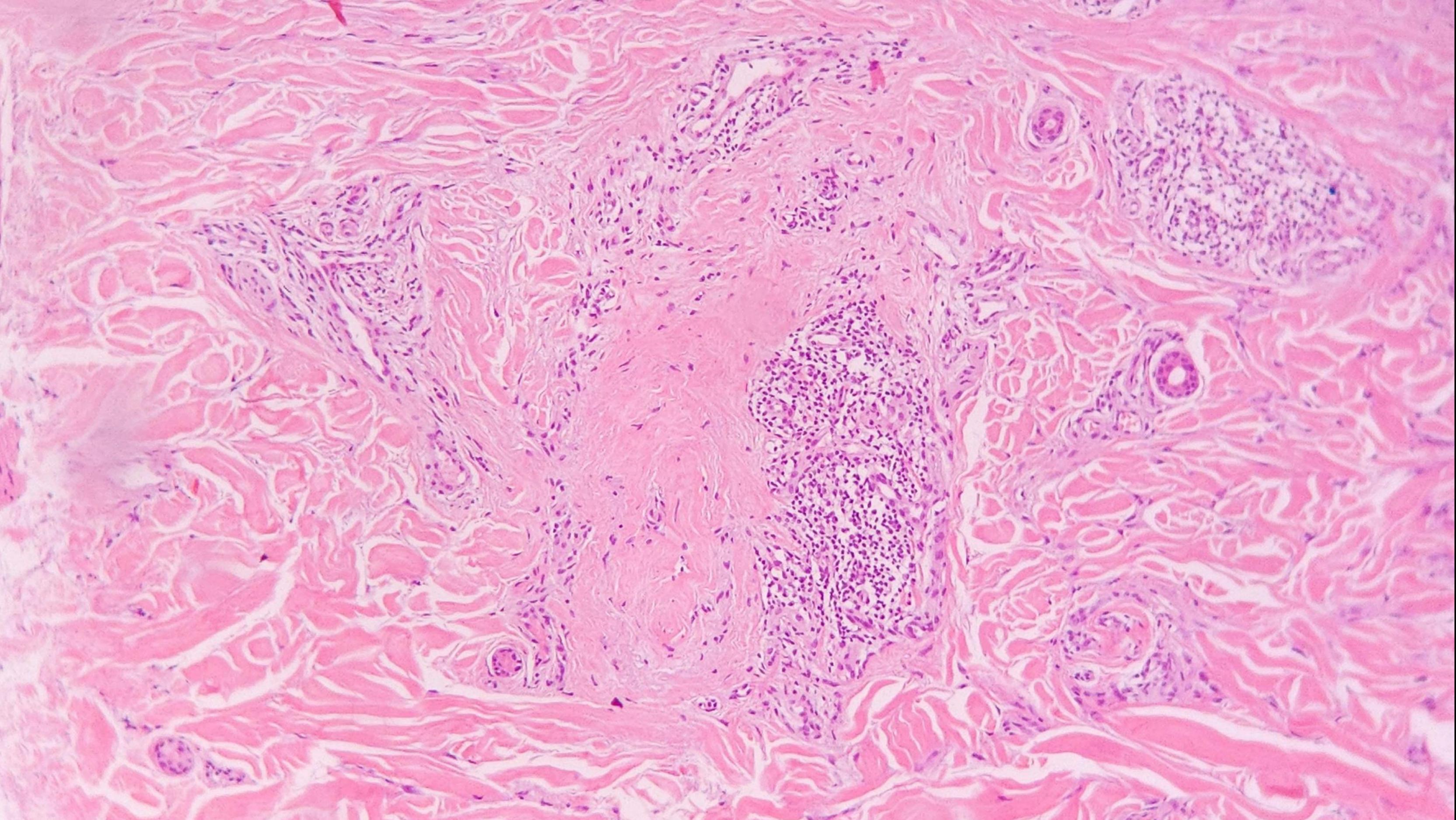

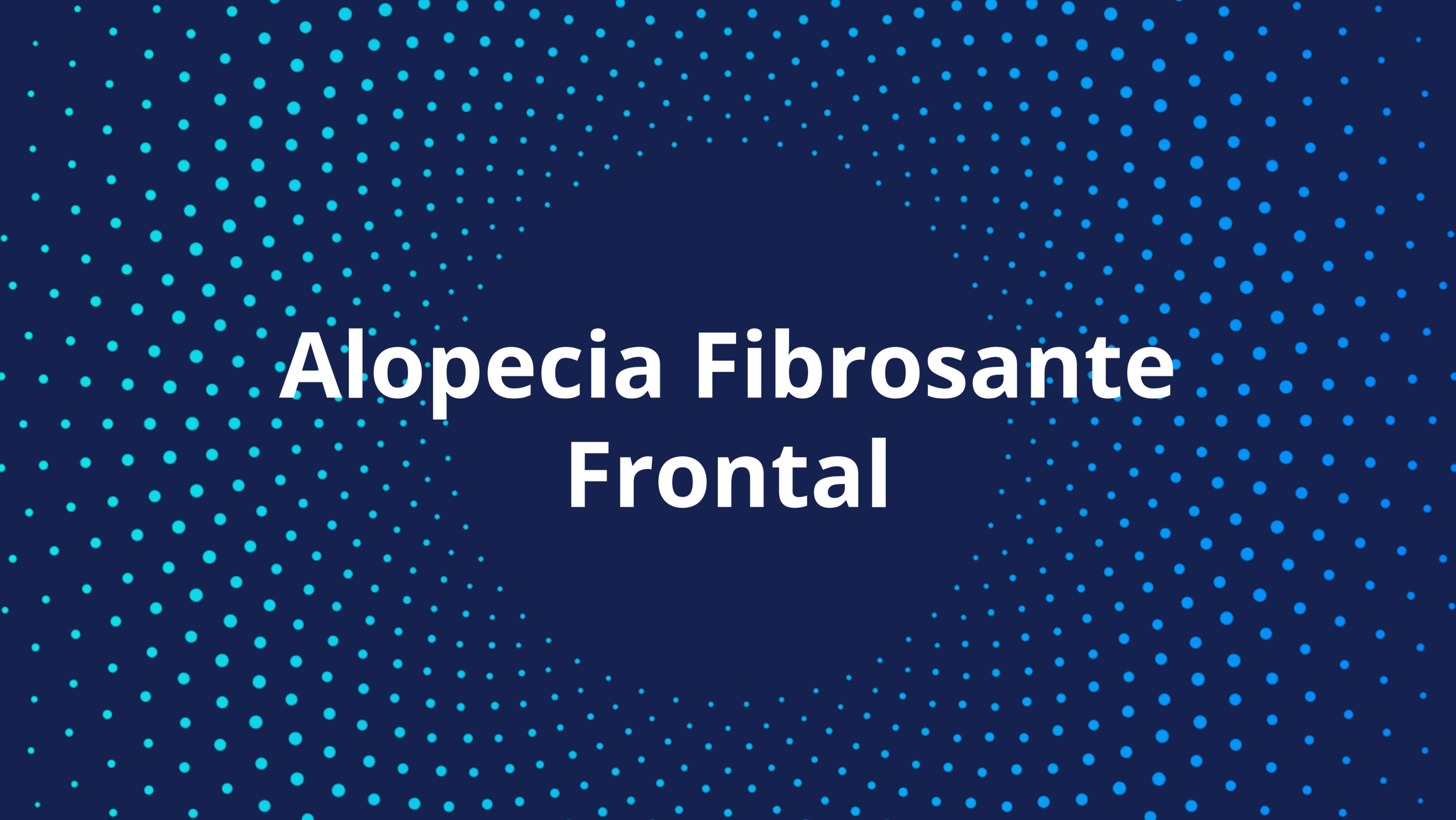

Alopecia Fibrosante Frontal

Alopecia Fibrosante Frontal

Frontal Fibrosing Alopecia – a review and a practical guide for clinicians

Klementyna Kępińska^{1,A-F}, Magdalena Jałowska^{1,A,C-F}, Monika Bowszyc-Dmochowska^{2,C-F}

¹ Department of Dermatology, Poznan University of Medical Sciences, Poznan, Poland

² Cutaneous Histopathology and Immunopathology Section, Department of Dermatology, Poznan University of Medical Sciences, Poznan, Poland

- Mulheres pós-menopausa
- Perda lenta e gradual dos fios na linha de implantação capilar



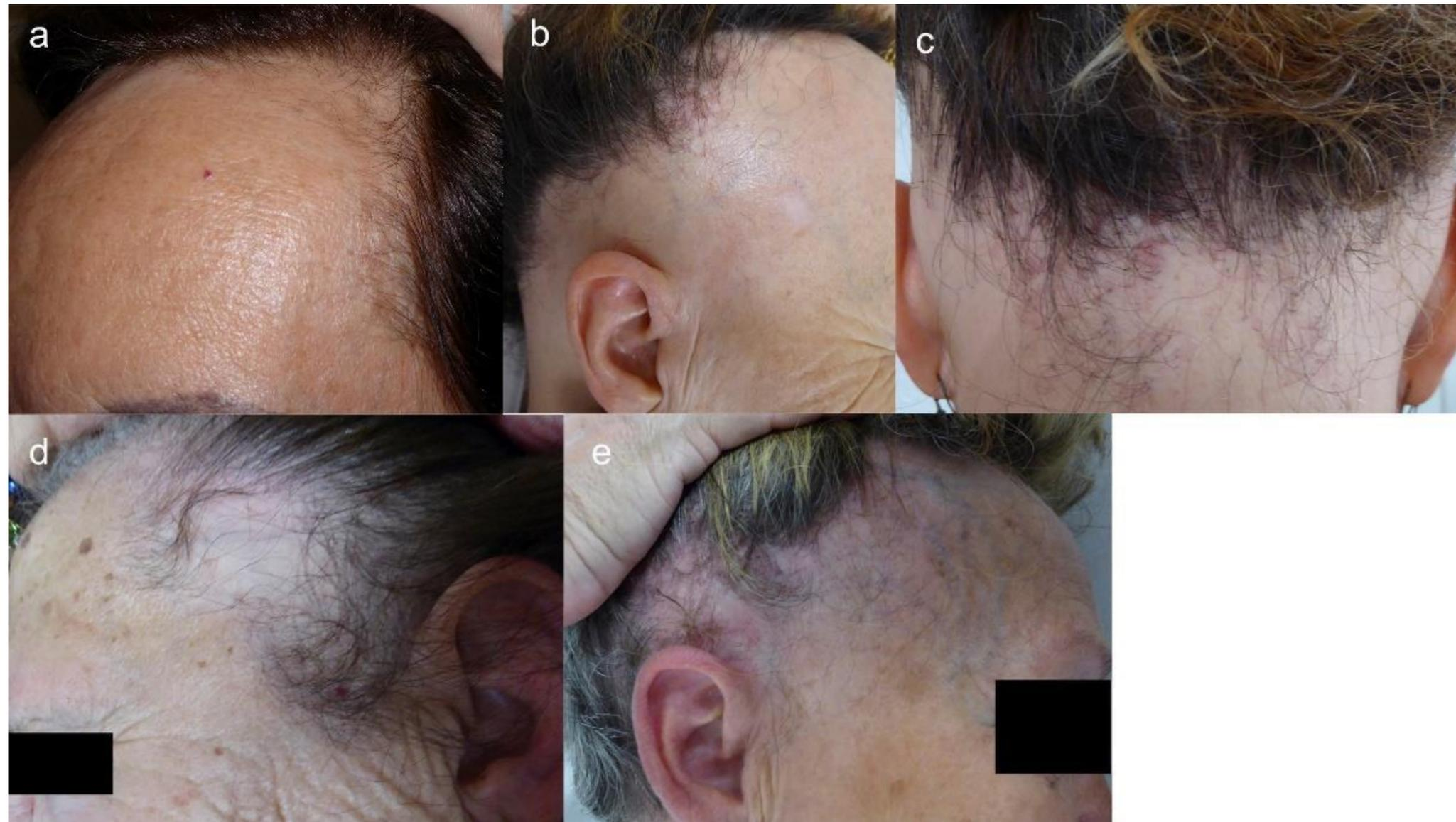

Alopecia Fibrosante Frontal

Ten clinical clues for the diagnosis of frontal fibrosing alopecia

*Daniel Fernandes Melo^{1,2}, Taynara de Mattos Barreto³,
Elaine de Souza Albernaz⁴, Natacha de Carvalho Mello Haddad²,
Violeta Duarte Tortelly^{1,2}*



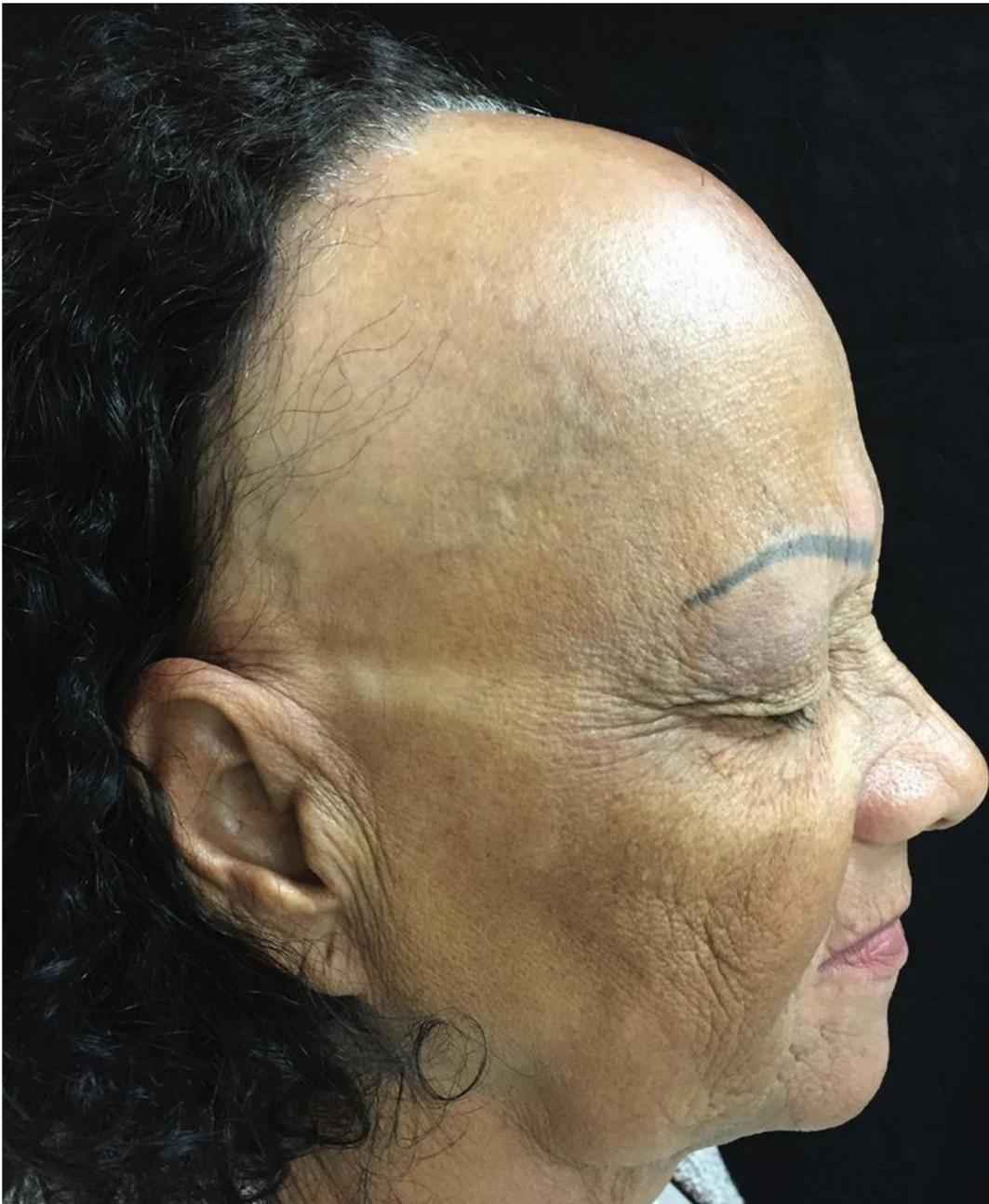

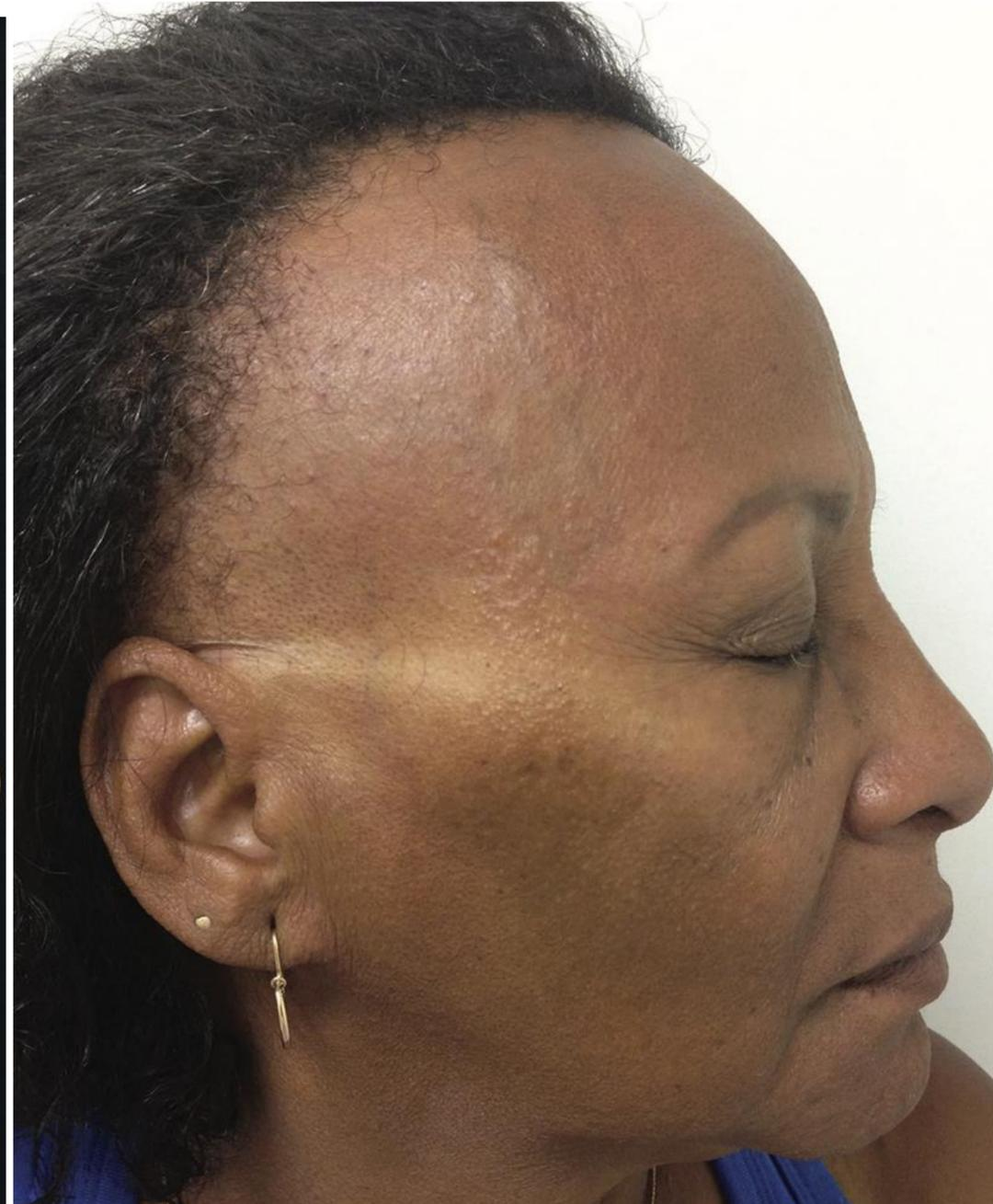

Perda dos pelos das
sobrancelhas e cílios

Pápulas faciais

Alopecia Fibrosante Frontal

Ten clinical clues for the diagnosis of frontal fibrosing alopecia

*Daniel Fernandes Melo^{1,2}, Taynara de Mattos Barreto³,
Elaine de Souza Albernaz⁴, Natacha de Carvalho Mello Haddad²,
Violeta Duarte Tortelly^{1,2}*



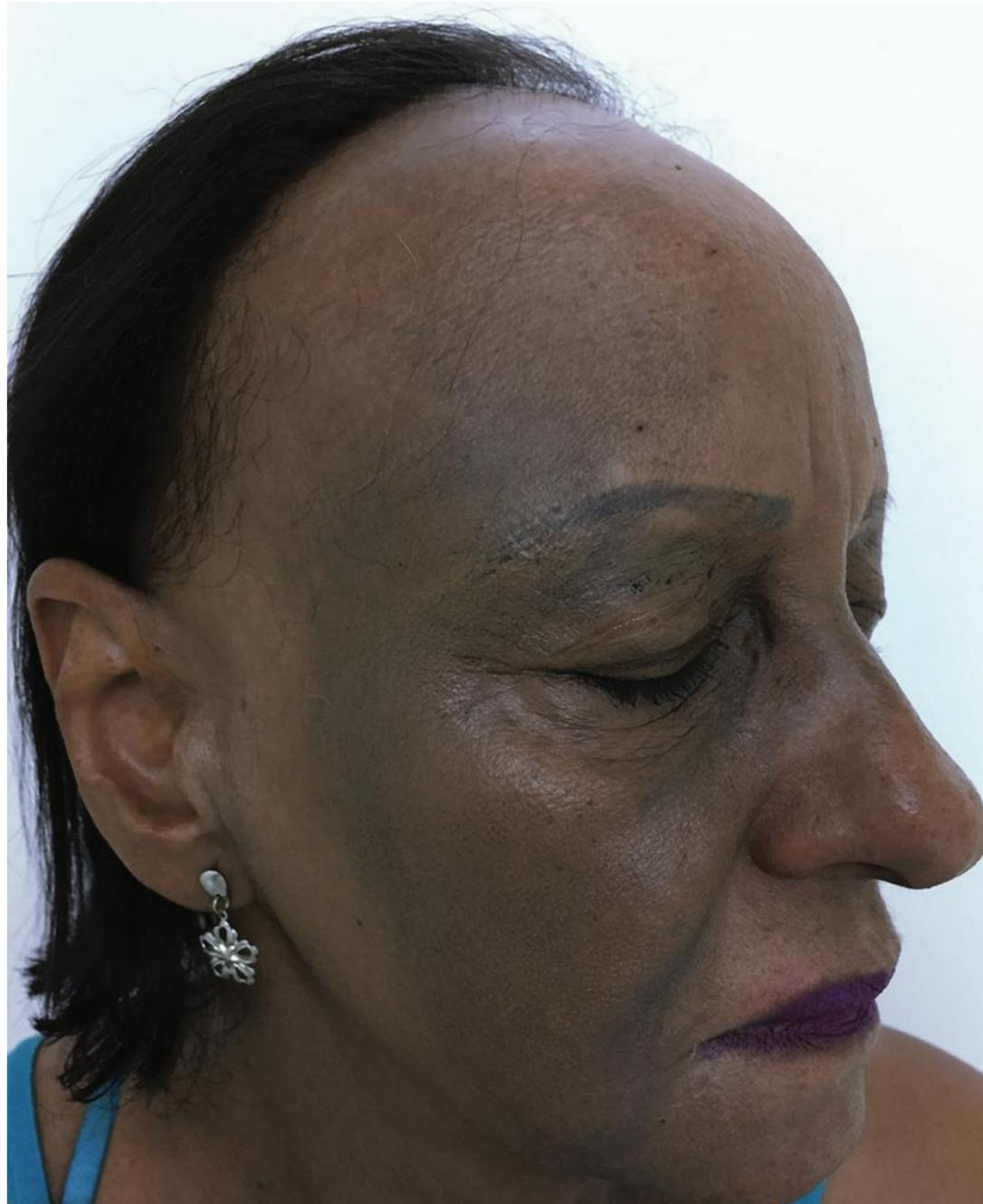

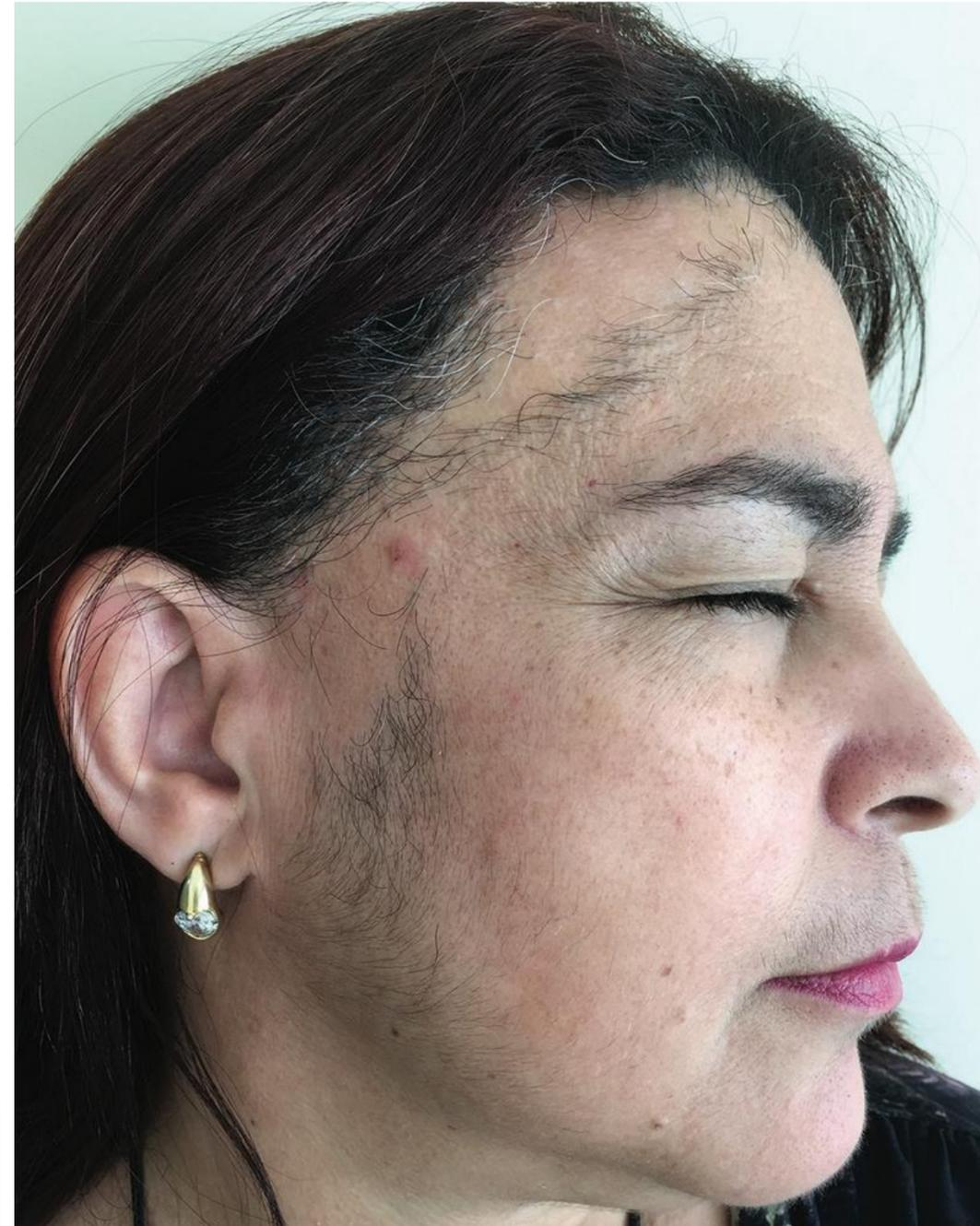

Líquen plano pigmentoso

Pseudofranja



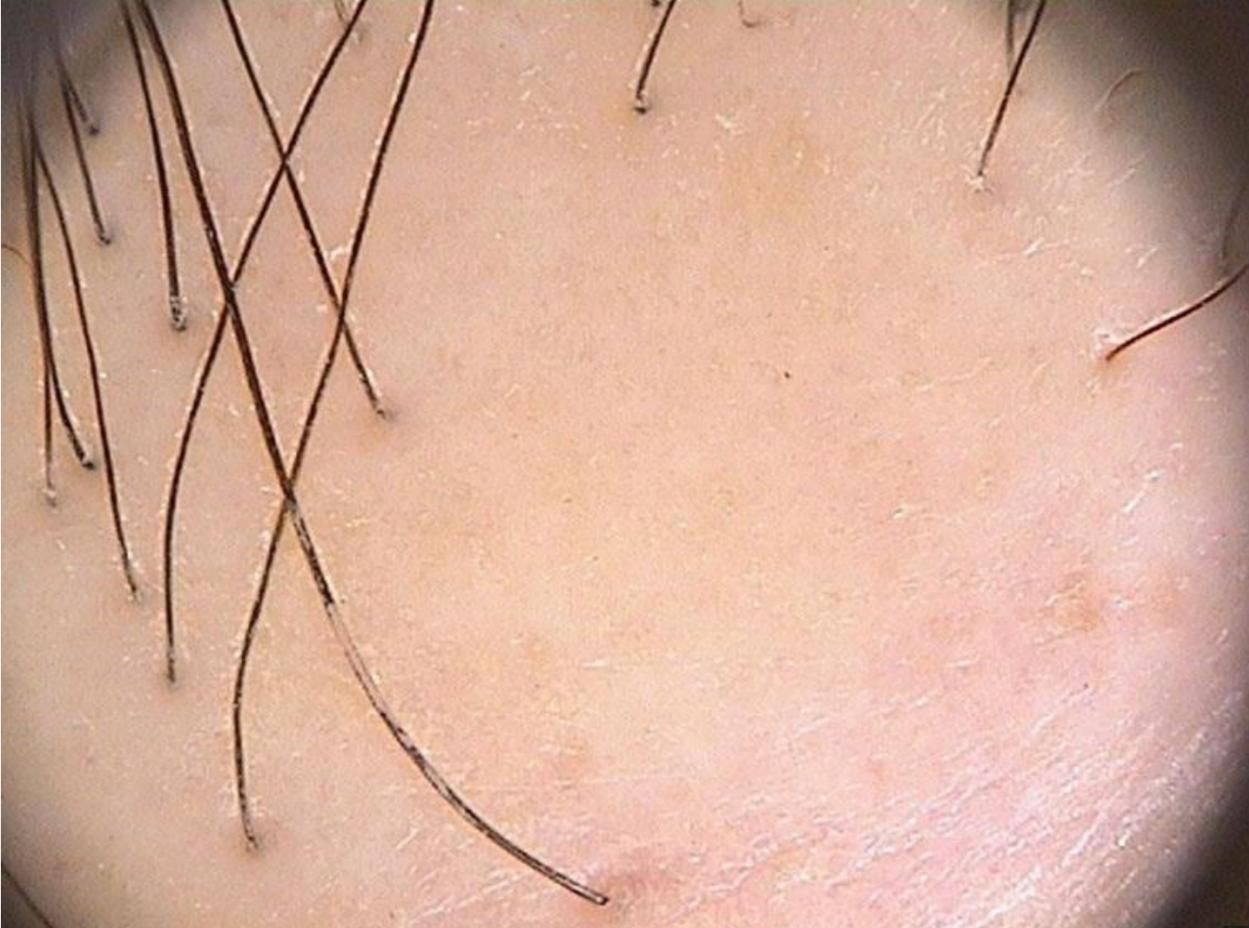

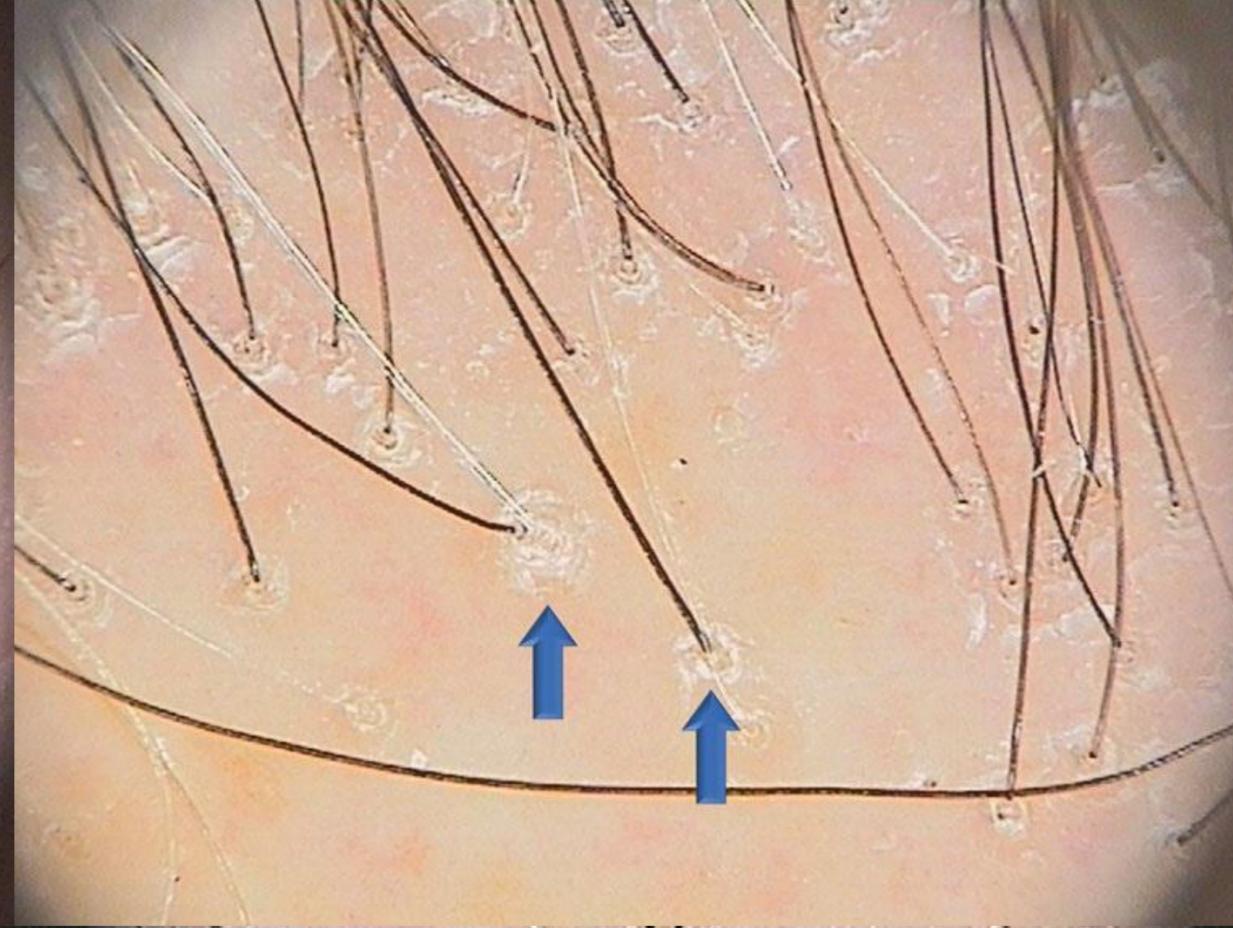

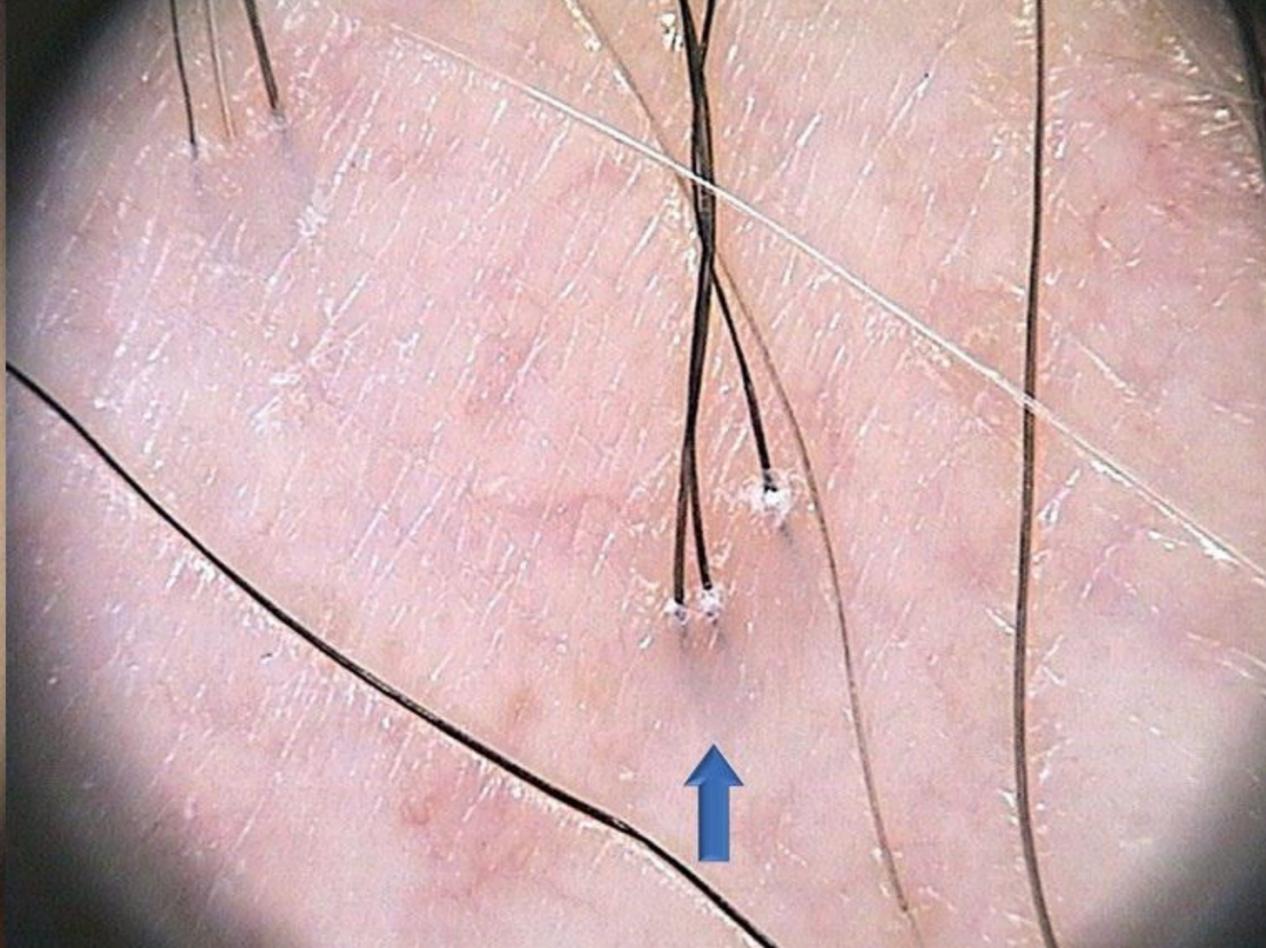

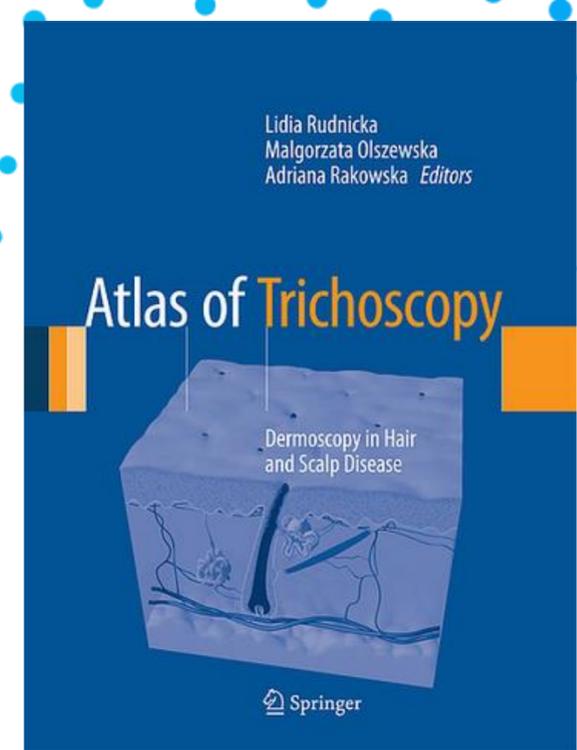

Frontal Fibrosing Alopecia

Adriana Rakowska, Malgorzata Olszewska, and Lidia Rudnicka

Alopecia Fibrosante Frontal

- Etiopatogenia desconhecida
- Cosméticos (protetor solar, cremes faciais, sabonetes), alisamentos
- Hipotireoidismo, líquen plano, psoríase, vitiligo, DII
- Histopatologia: infiltrado linfocítico perifolicular (infundíbulo, istmo e bulge), fibrose

Frontal fibrosing alopecia: A review of disease pathogenesis

Yu-Jie Miao¹, Jing Jing^{1*}, Xu-Feng Du², Mei-Qi Mao¹, Xiao-Shuang Yang¹ and Zhong-Fa Lv^{1*}

¹Department of Dermatology, Second Affiliated Hospital, School of Medicine, Zhejiang University, Hangzhou, China, ²Department of Dermatology, Wuxi People's Hospital, Nanjing Medical University, Wuxi, China

Archives of Dermatological Research
<https://doi.org/10.1007/s00403-023-02604-7>

ORIGINAL PAPER

Frontal fibrosing alopecia and personal care product use: a systematic review and meta-analysis

Olivia Kam¹ · Sean Na¹ · William Guo² · Christina I. Tejada² · Tara Kaufmann²

JAAD Journal of the American Academy of Dermatology

ORIGINAL ARTICLE · Volume 84, Issue 3, P712-718, March 2021

Risk factors for frontal fibrosing alopecia: A case-control study in a multiracial population

Paulo Müller Ramos, MD, PhD ^a · Alessandra Anzai, MD ^b · Bruna Duque-Estrada, MD ^c · Debora Cadore Farias, MD ^d · Daniel Fernandes Melo, MD, MSc ^e · Fabiane Mulinari-Brenner, MD, MSc ^f · Giselle Martins Pinto, MD ^g · Leonardo Spagnol Abraham, MD, MSc ^h · Leopoldo Duailibe Nogueira Santos, MD ¹ · Rodrigo Pirmez, MD ^c ·

Anais Brasileiros de Dermatologia 2022;97(3):348-357



Anais Brasileiros de Dermatologia

www.anaisdedermatologia.org.br



REVISÃO

Líquen plano pilar e alopecia fibrosante frontal: doenças no mesmo espectro? Revisão e atualização do diagnóstico e tratamento ☆☆☆

Carolina Oliveira Costa Fechine ^{id}*, Neusa Yuriko Sakai Valente ^{id} e Ricardo Romiti ^{id}



Tratamento

Corticoesteroides, inibidores da calcineurina

Minoxidil

Inibidores da 5-alfa redutase

Hidroxicloroquina

Doxiciclina

Isotretinoína, naltrexona, MTX, MMF...

Medical therapy for frontal fibrosing alopecia: A review and clinical approach

Anthony Ho, BA, and Jerry Shapiro, MD
New York, New York

PRACTICAL DERMATOLOGY

Diagnostic and Therapeutic Assessment of Frontal Fibrosing Alopecia

D Moreno-Ramírez, L Ferrándiz, and FM Camacho

Departamento de Dermatología Médico-Quirúrgica y Venereología. Hospital Universitario Virgen Macarena, Sevilla, Spain

Frontal fibrosing alopecia: efficacy of treatment modalities

A Caresse Gamret¹, V Sumanth Potluri¹, Karthik Krishnamurthy², Raymond M Fertig³

Affiliations + expand

PMID: 31118828 PMID: PMC6500869 DOI: 10.2147/IJWH.S177308

5-alpha-reductase inhibitor treatment for frontal fibrosing alopecia: an evidence-based treatment update

A. Murad ✉, W. Bergfeld

First published: 10 March 2018 | <https://doi.org/10.1111/jdv.14930> | Citations: 19

Efficacy of Isotretinoin and Acitretin in Treatment of Frontal Fibrosing Alopecia: Retrospective Analysis of 54 Cases

Adriana Rakowska MD PhD,^a Agnieszka Gradzińska MD,^a Małgorzata Olszewska MD PhD,^a and Lidia Rudnicka MD PhD^b

Oral Low-Dose Naltrexone in the Treatment of Frontal Fibrosing Alopecia and Lichen Planopilaris: An Uncontrolled Open-Label Prospective Study

Remi K. Hamel¹, Ling Chen², Cailin O'Connell³, Caroline Mann¹

AFF em homens



Incidência desconhecida

Alopecia androgenética associada



Região frontotemporal, costeletas e barba



ACTAS
Derma-Sifiliográficas

Full English text available at
www.actasdermo.org



ORIGINAL ARTICLE

Frontal Fibrosing Alopecia in Men: Presentations in 12 Cases and a Review of the Literature[☆]



N. Ormaechea-Pérez,^{*} A. López-Pestaña, J. Zubizarreta-Salvador, A. Jaka-Moreno, A. Panés-Rodríguez, A. Tuneu-Valls

Frontal fibrosing alopecia among men: A clinicopathologic study of 7 cases

Stanislav N. Tolkachjov, MD,^a Hafsa M. Chaudhry, BA,^b Michael J. Camilleri, MD,^{c,d} and Rochelle R. Torgerson, MD, PhD^c
Birmingham, Alabama, and Rochester, Minnesota

Beard Alopecia: An Updated and Comprehensive Review of Etiologies, Presentation and Treatment

Michael Kaiser^{1,*}, Rama Abdin², Marita Yaghi¹, Simonetta I. Gaumond¹, Joaquin J. Jimenez¹ and Naiem T. Issa^{1,3,4}

Facial Papules in Frontal Fibrosing Alopecia: Beyond Vellus Hair Follicle Involvement

Rodrigo Pirmez Taynara Barreto Bruna Duque-Estrada Danielle C. Quintella Tullia Cuzzi







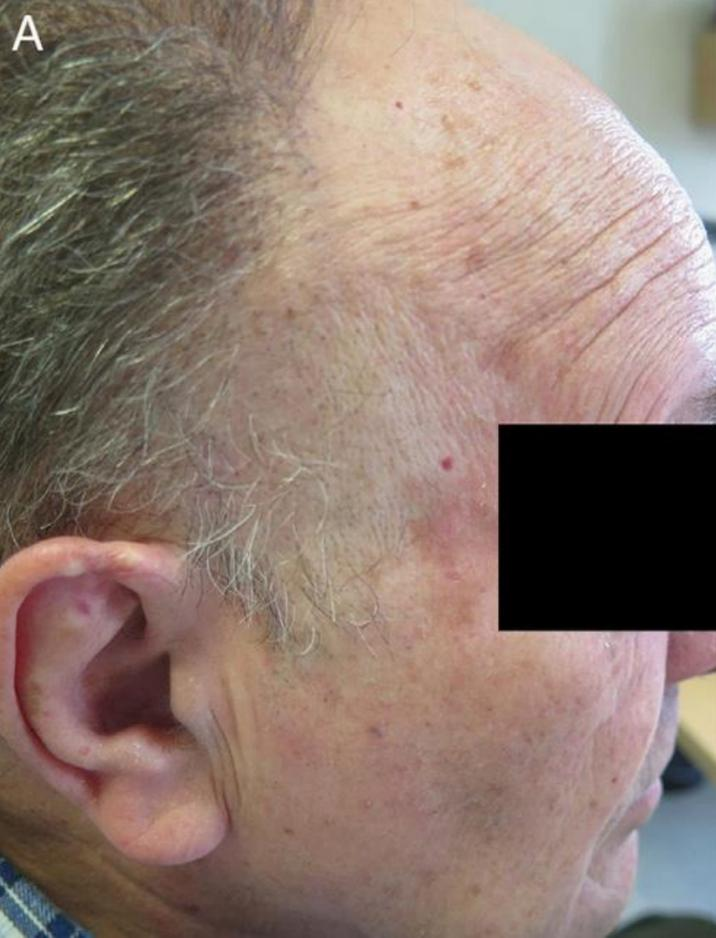

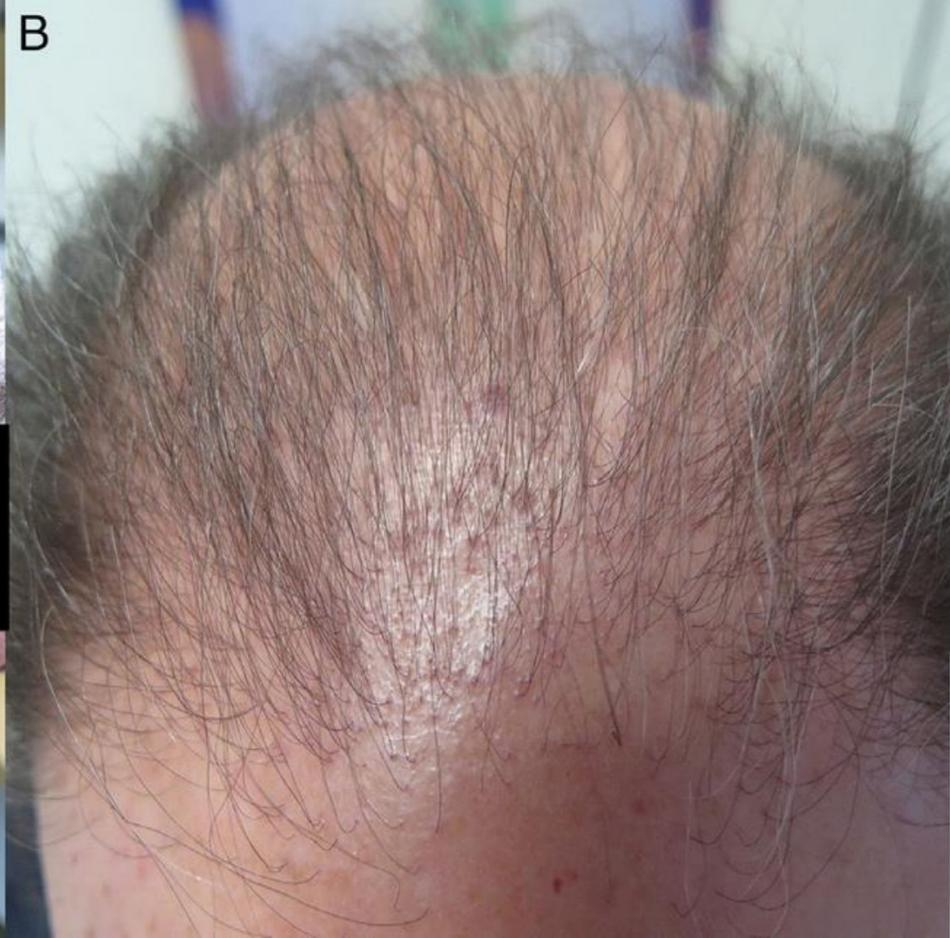

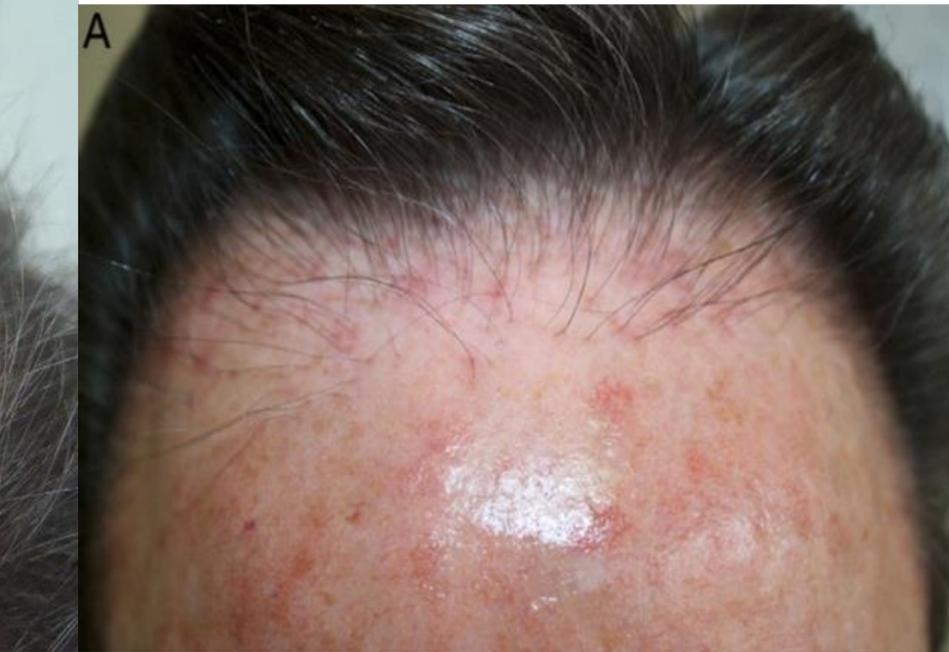

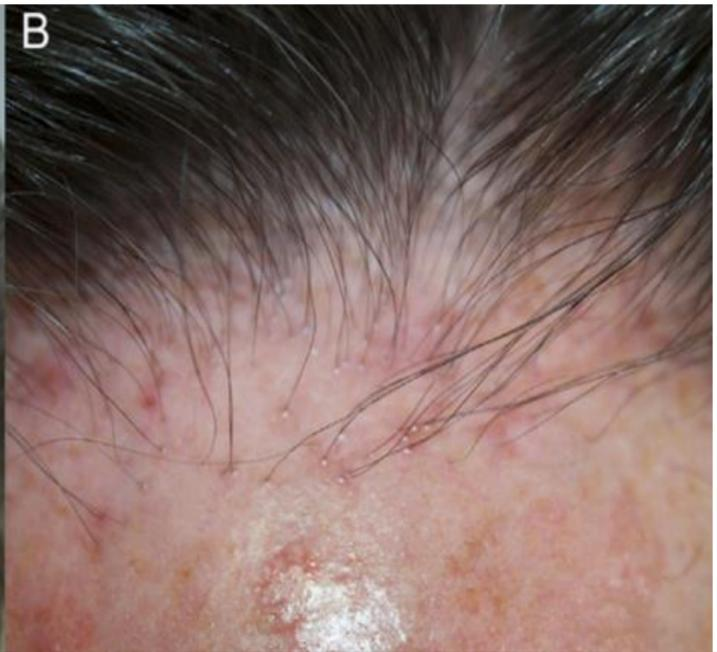

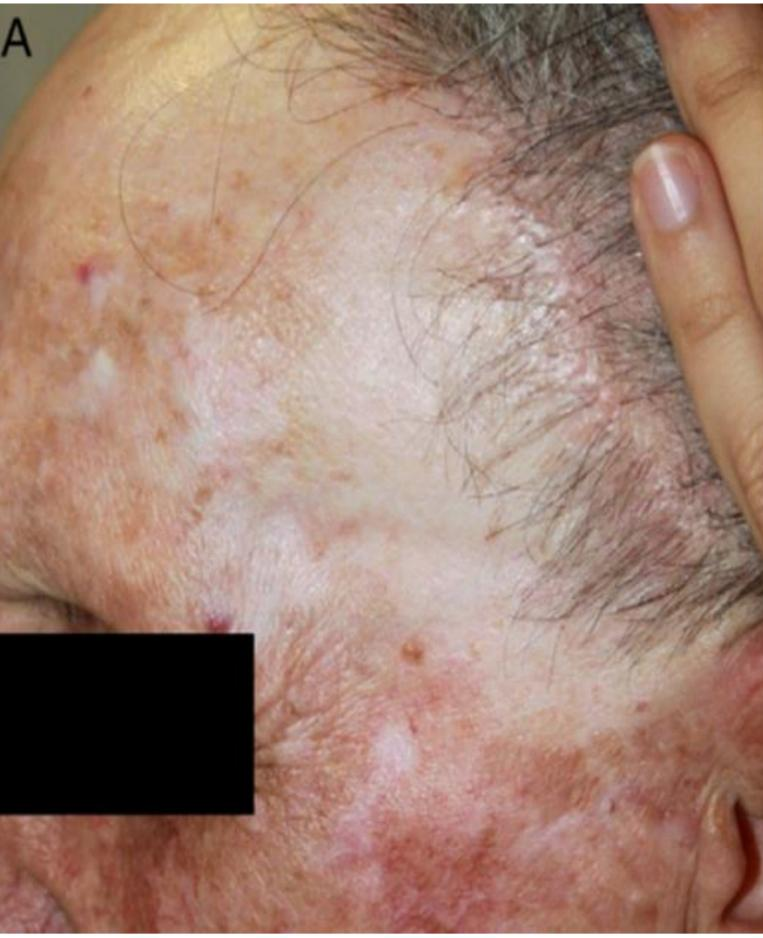

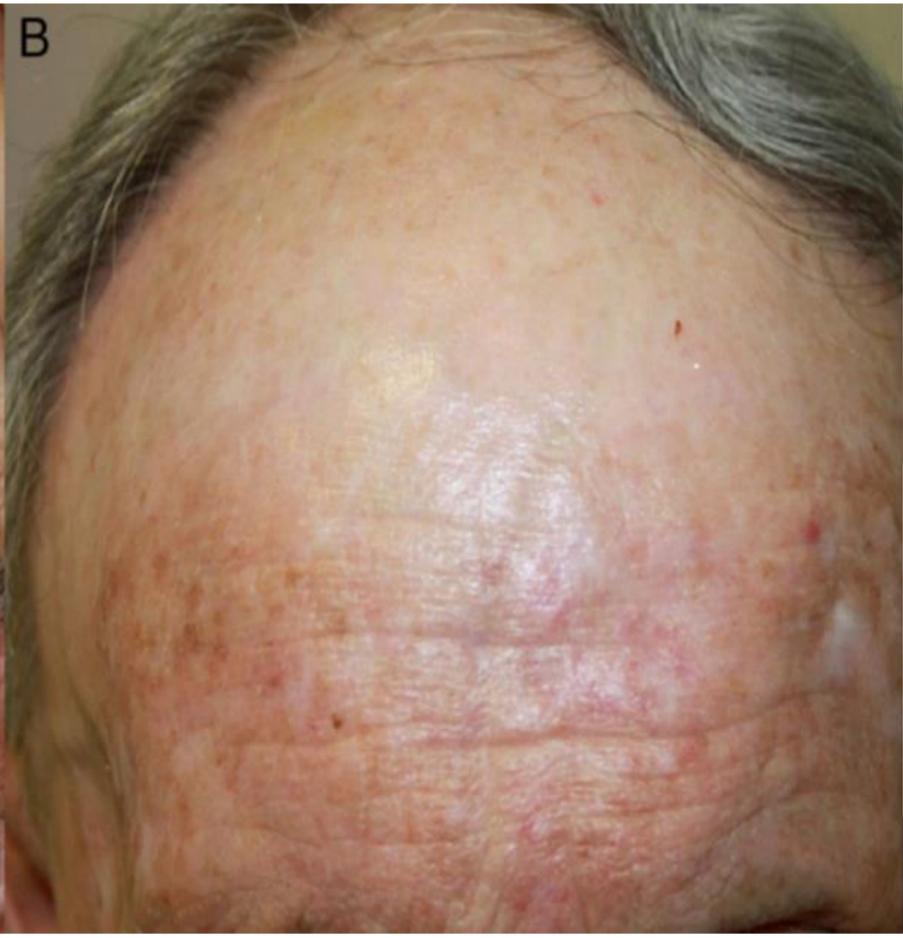

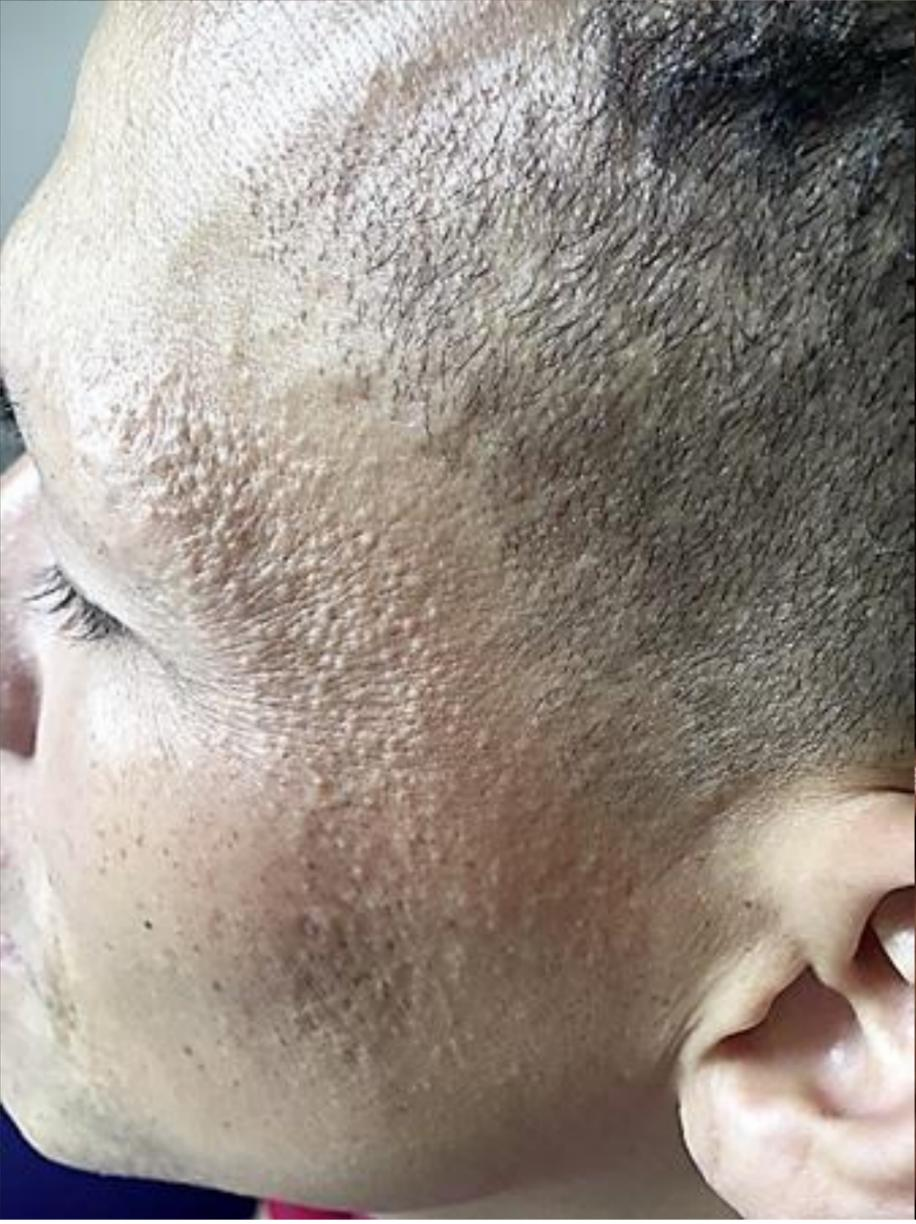

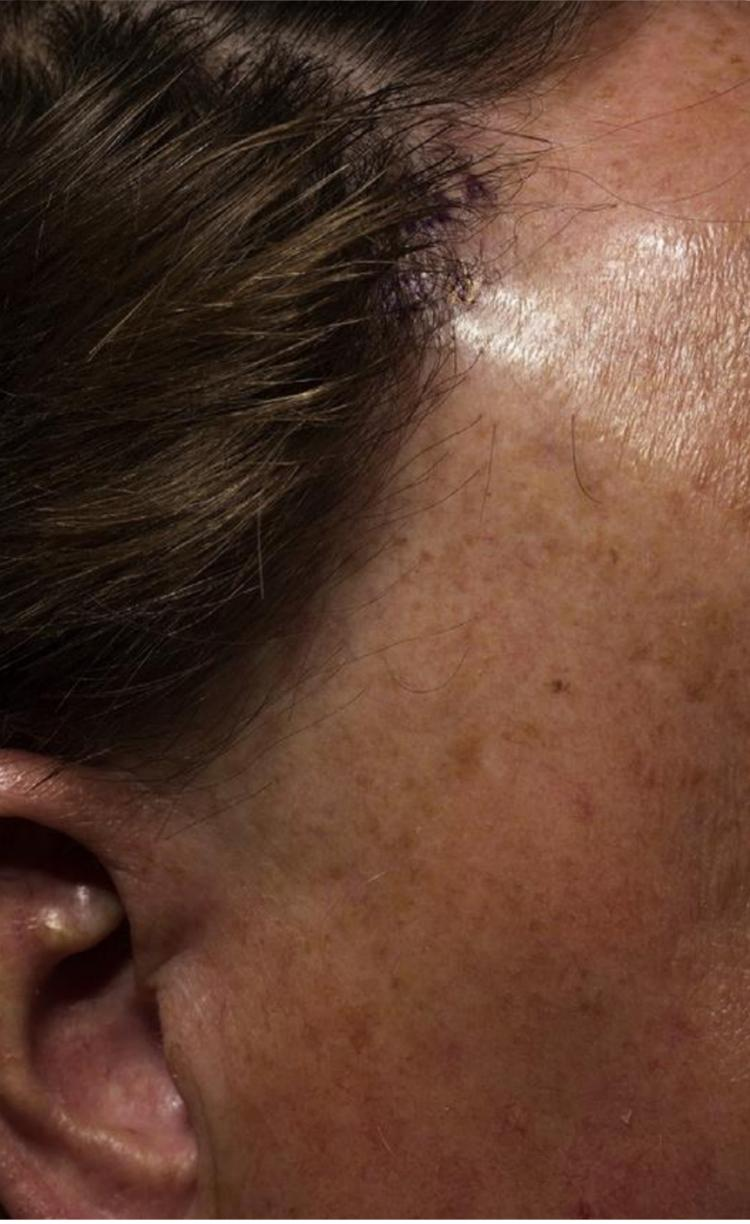

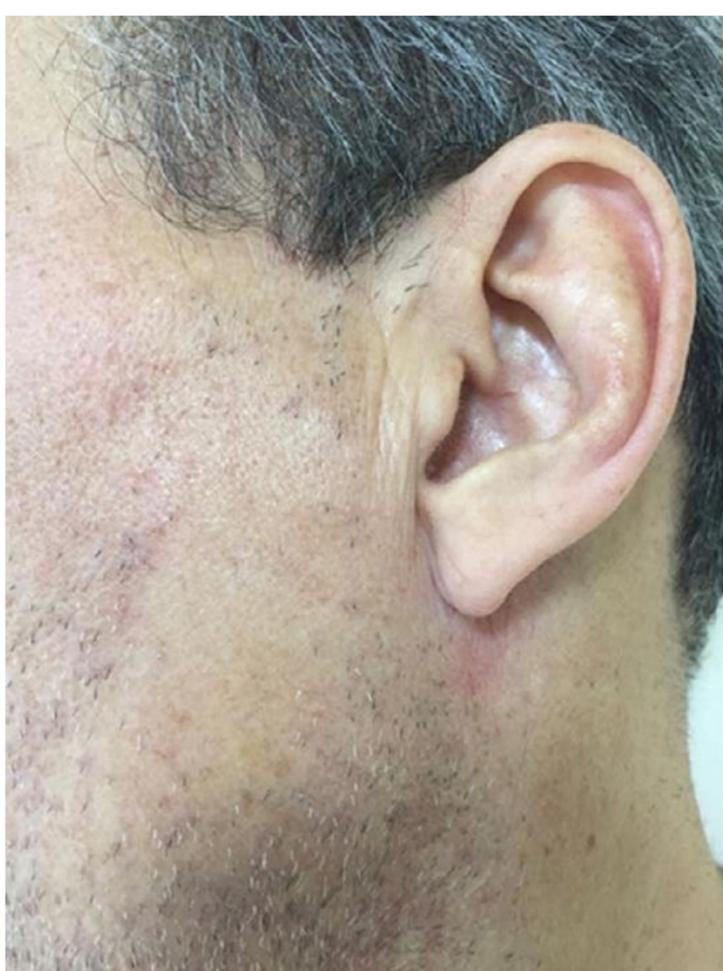

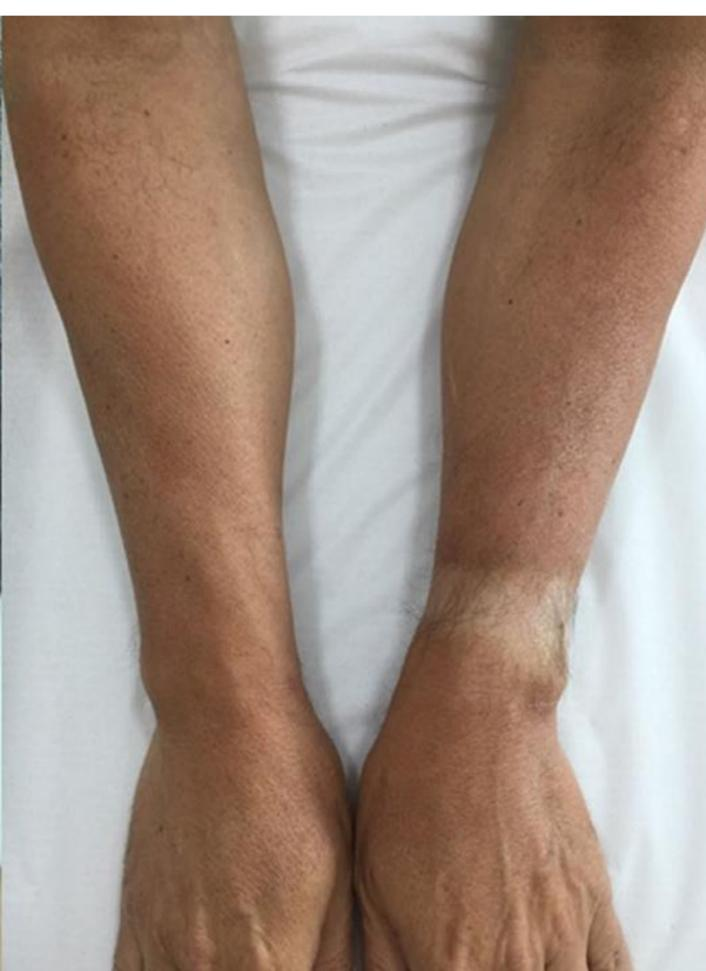

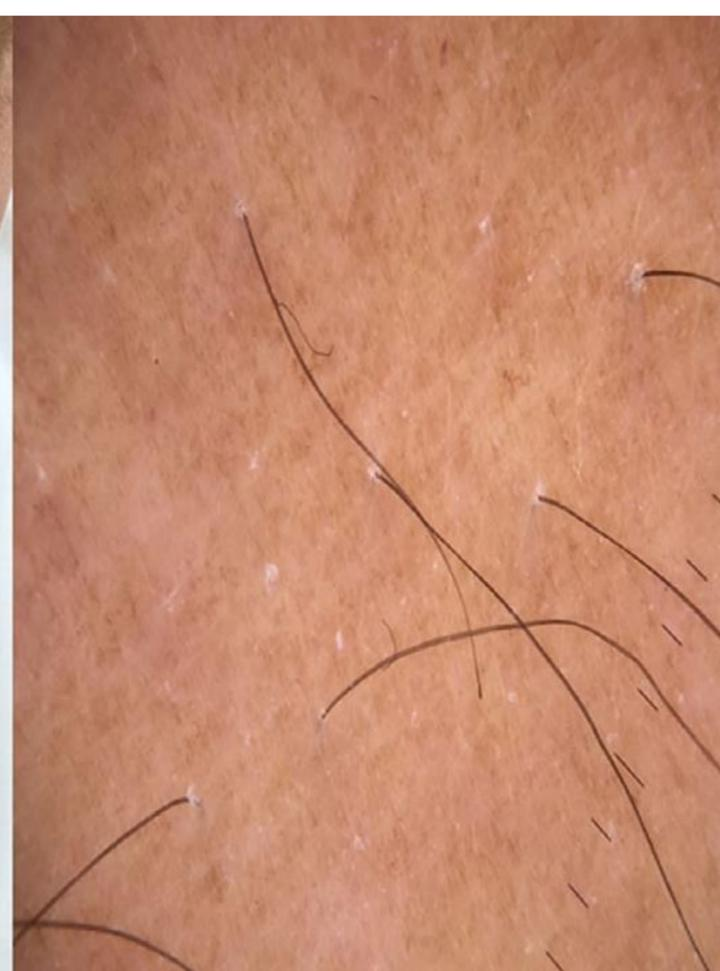

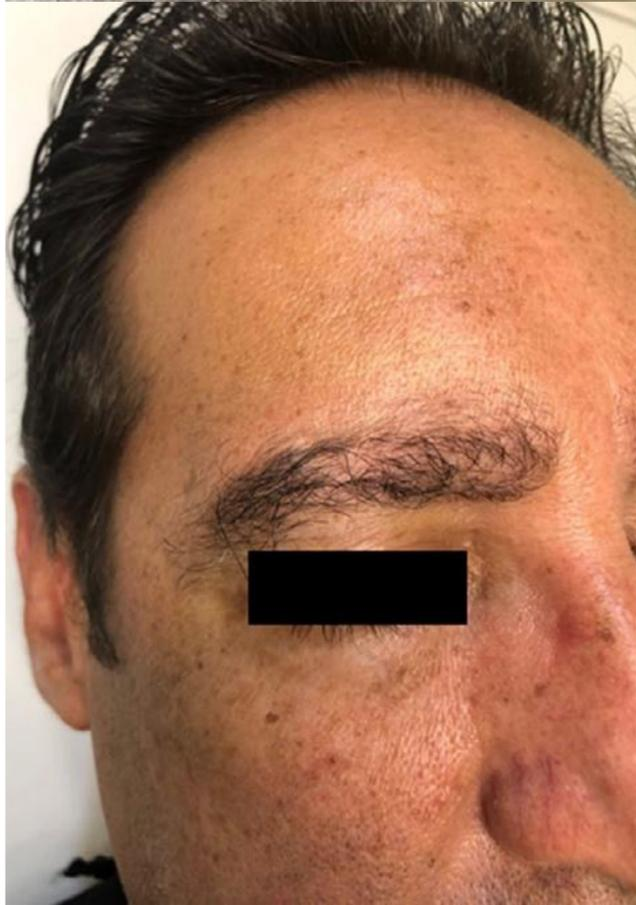

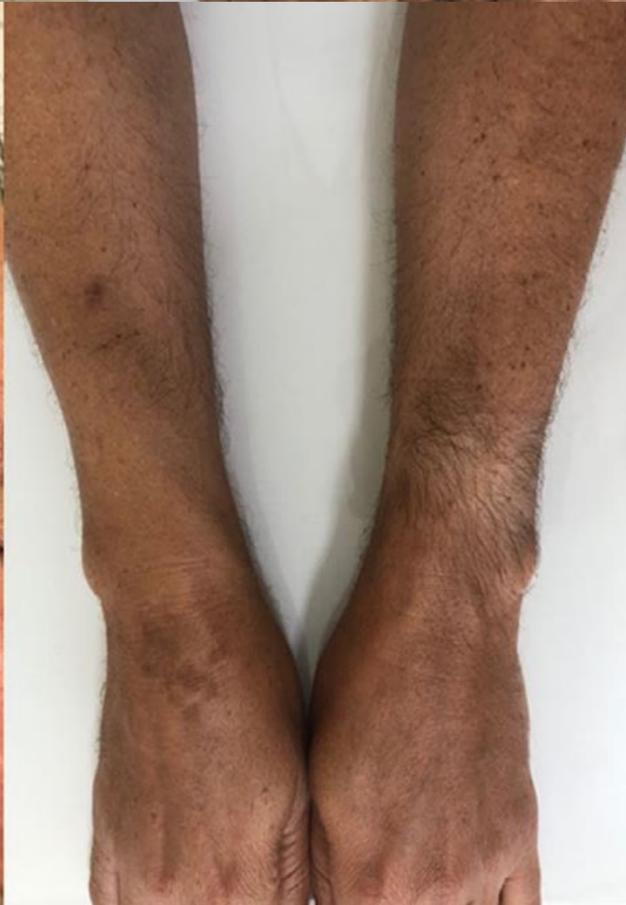

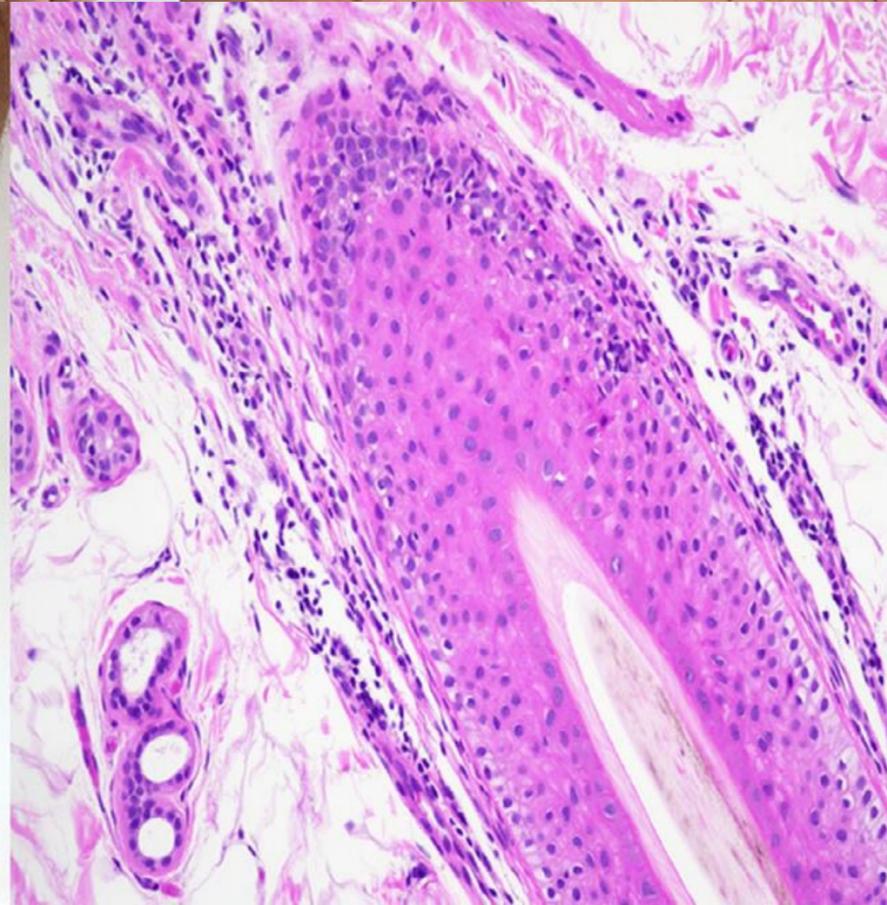

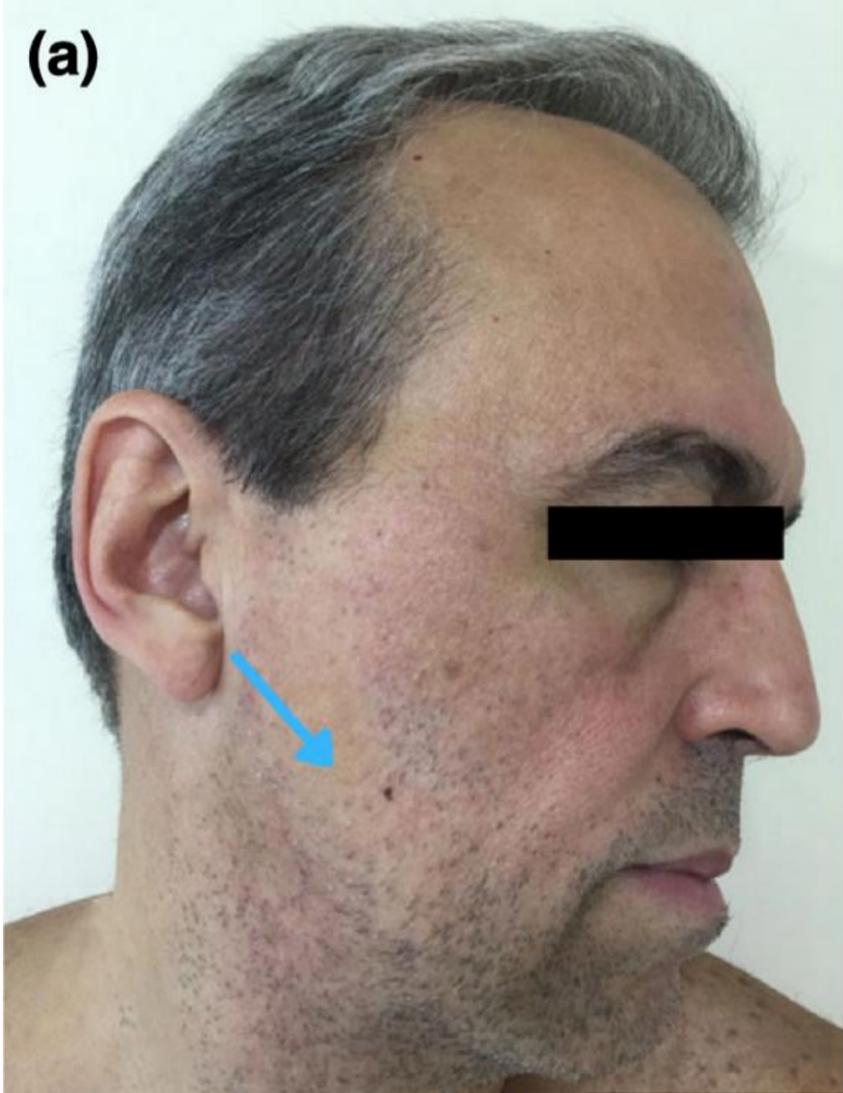

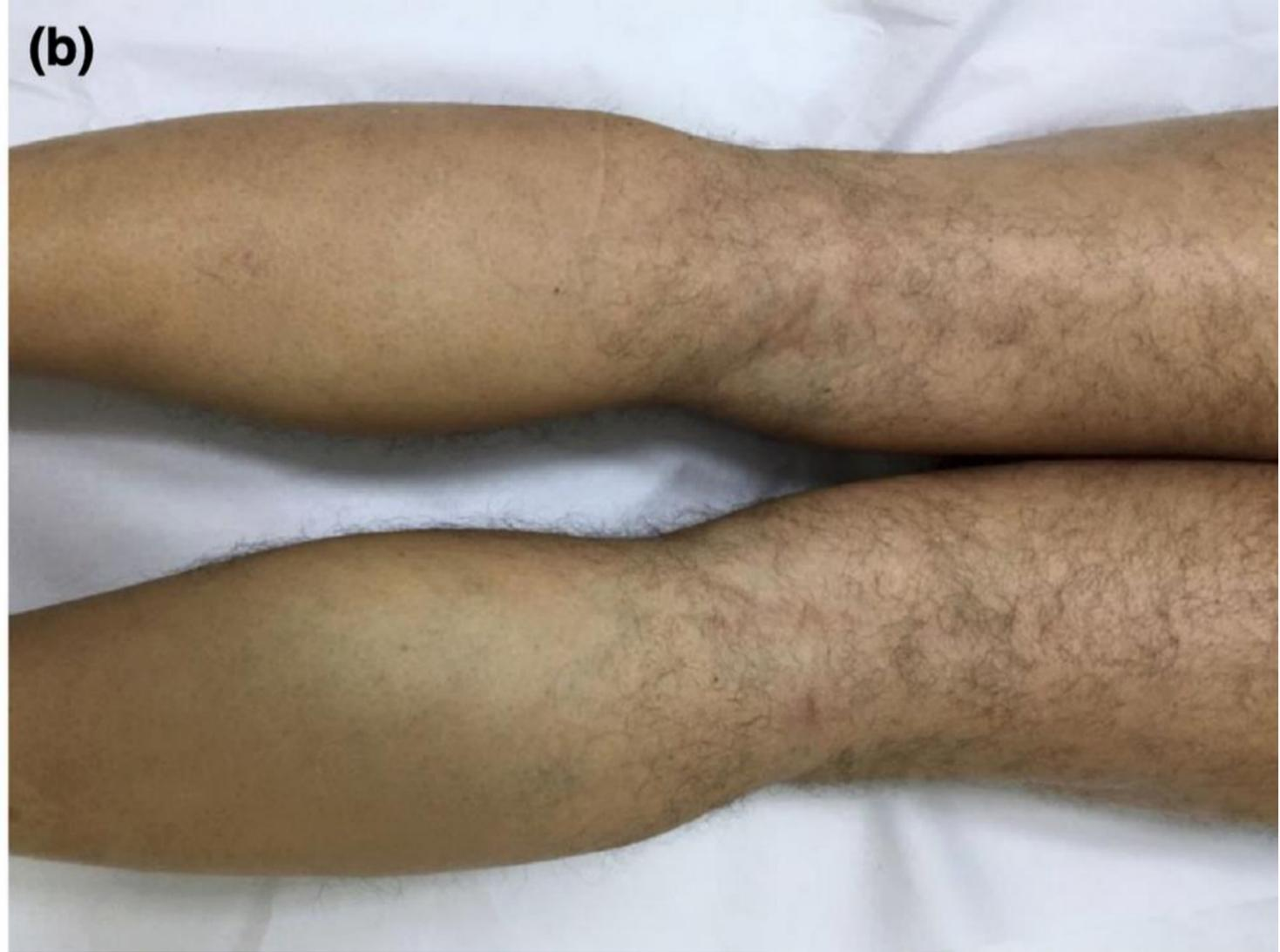

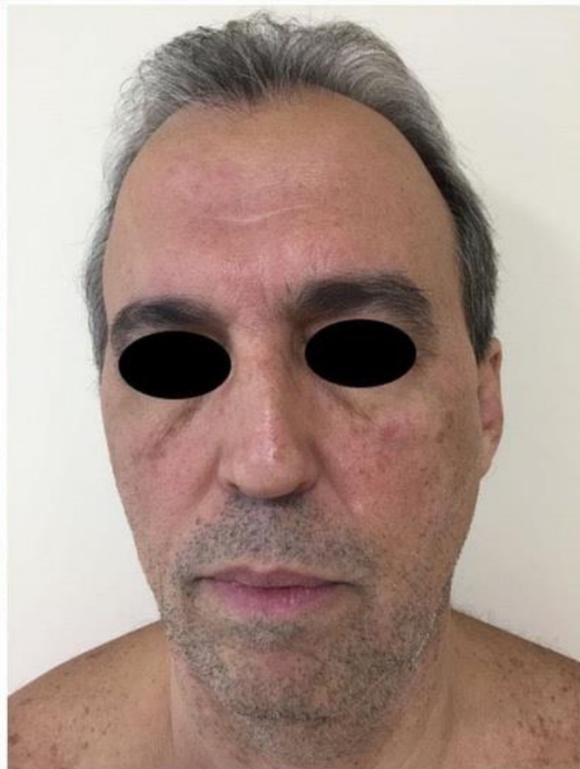

Motivos da apresentação



Relatar caso raro de alopecia fibrosante frontal em paciente masculino jovem

Detalhar as manifestações clínicas e formas de apresentação de alopecia fibrosante frontal em homens

Referências

1. Hamel RK, Chen L, O'Connell C, Mann C. Oral Low-Dose Naltrexone in the Treatment of Frontal Fibrosing Alopecia and Lichen Planopilaris: An Uncontrolled Open-Label Prospective Study. *Cureus*. 2023 Jan 24;
2. Kam O, Na S, Guo W, Tejeda CI, Kaufmann T. Frontal fibrosing alopecia and personal care product use: a systematic review and meta-analysis. *Archives of Dermatological Research*. 2023 Apr 4;
3. Miao Y, Jing J, Du XF, Mao MQ, Yang X, Zhong-Fa Lv. Frontal fibrosing alopecia: A review of disease pathogenesis. *Frontiers in Medicine*. 2022 Jul 25;9.
4. Kępińska K, Jałowska M, Bowszyc-Dmochowska M. Frontal Fibrosing Alopecia – a review and a practical guide for clinicians. *Annals of Agricultural and Environmental Medicine*. 2021 Aug 31;
5. Barreto TM, Xavier, G. Medina Vilela, Melo DF. Atypical frontal fibrosing alopecia presentation in a male patient associated with spontaneous reversal of canities. *Journal of the European Academy of Dermatology and Venereology*. 2022 Mar 13;36(7).
6. Barreto T de M, Cortez de Almeida RF, Müller Ramos P, Jeunon T, Melo DF. The watch sign: an atypical clinical finding of frontal fibrosing alopecia in two male patients. *Journal of the European Academy of Dermatology and Venereology: JEADV*. 2022 Jun 1;36(6):e437–9.
7. Tolkachjov SN, Chaudhry HM, Camilleri MJ, Torgerson RR. Frontal fibrosing alopecia among men: A clinicopathologic study of 7 cases. *Journal of the American Academy of Dermatology*. 2017 Oct 1;77(4):683-690.e2.
8. Kaiser M, Abdin R, Yaghi M, Gaumond SI, Jiménez JJ, Issa NT. Beard Alopecia: An Updated and Comprehensive Review of Etiologies, Presentation and Treatment. *Journal of Clinical Medicine*. 2023 Jul 20;12(14):4793–3.
9. Ormaechea-Pérez N, López-Pestaña A, Zubizarreta-Salvador J, Jaka-Moreno A, Panés-Rodríguez A, Tuneu-Valls A. Alopecia frontal fibrosante en el varón: presentación de 12 casos y revisión de la literatura. *Actas Dermo-Sifiliográficas*. 2016 Dec;107(10):836–44.
10. Murad A, Bergfeld W. 5-alpha-reductase inhibitor treatment for frontal fibrosing alopecia: an evidence-based treatment update. *Journal of the European Academy of Dermatology and Venereology*. 2018 Mar 30;32(8):1385–90.
11. Albernaz E de S, Melo DF, Barreto T de M, Haddad N de C, Tortelly V. Ten clinical clues for the diagnosis of frontal fibrosing alopecia. *Indian Journal of Dermatology, Venereology and Leprology*. 2019;85(5):559.
12. Pirmez R, Barreto T, Duque-Estrada B, Quintella DC, Cuzzi T. Facial Papules in Frontal Fibrosing Alopecia: Beyond Vellus Hair Follicle Involvement. *Skin Appendage Disorders*. 2017 Nov 4;4(3):145–9.
13. Rakowska A, Agnieszka Gradzińska, Małgorzata Olszewska, Rudnicka L. Efficacy of Isotretinoin and Acitretin in Treatment of Frontal Fibrosing Alopecia: Retrospective Analysis of 54 Cases. *PubMed*. 2017 Oct 1;16(10):988–92.
14. Fachine COC, Valente NYS, Romiti R. Lichen planopilaris and frontal fibrosing alopecia: review and update of diagnostic and therapeutic features. *Anais Brasileiros de Dermatologia*. 2022 Apr;
15. Ramos PM, Anzai A, Duque-Estrada B, Farias DC, Melo DF, Mulinari-Brenner F, et al. Risk factors for frontal fibrosing alopecia: A case-control study in a multiracial population. *Journal of the American Academy of Dermatology*. 2021 Mar;84(3):712–8.

Obrigado!