



Rede
Hospitalar Federal
no Rio de Janeiro
HOSPITAL DE BONSUCESSO



SOCIEDADE
BRASILEIRA DE
DERMATOLOGIA
SBD RJ REGIONAL
RIO DE JANEIRO

TUMORAÇÃO LOMBAR: COMPLICAÇÃO RARA DE DOENÇA COMUM

Arthur Claret Marques Barbosa dos Santos

Camila Teles Gonçalves

Mariany Lima Rezende

Giovanna Laboissière Abreu

Egon Luiz Rodrigues Daxbacher

Clarissa Maria da Cas Vita Campos

♀72 anos

Nódulo
doloroso em
flanco E

História de
queda + uso
de antibióticos

HPP: Litíase
renal + ITU de
repetição



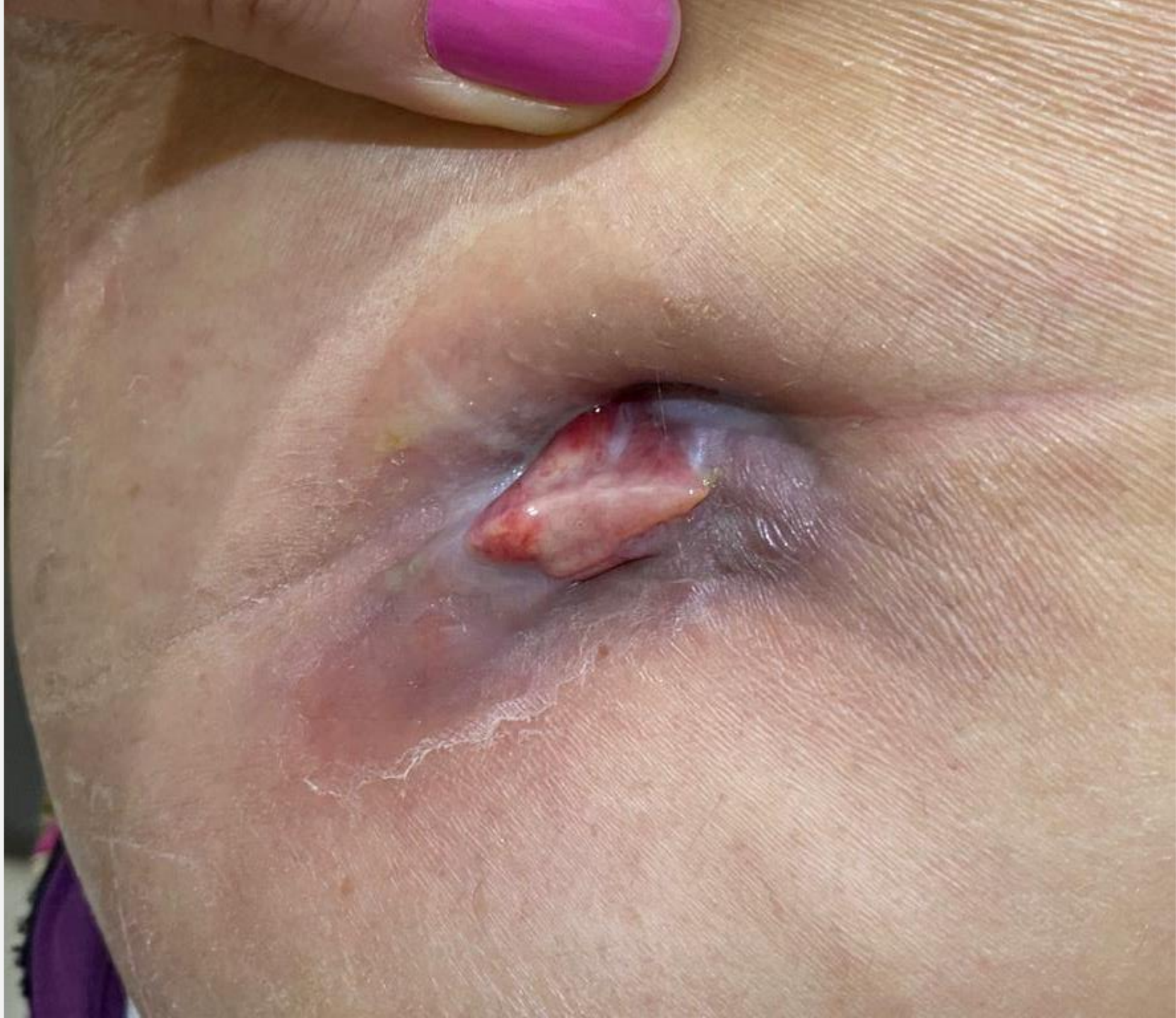

Fístula para
órgão interno?

Escrofuloderma?

Micose
subcutânea?



Solicitado TC
região
lombossacra



Orientado
retorno em 1
mês.



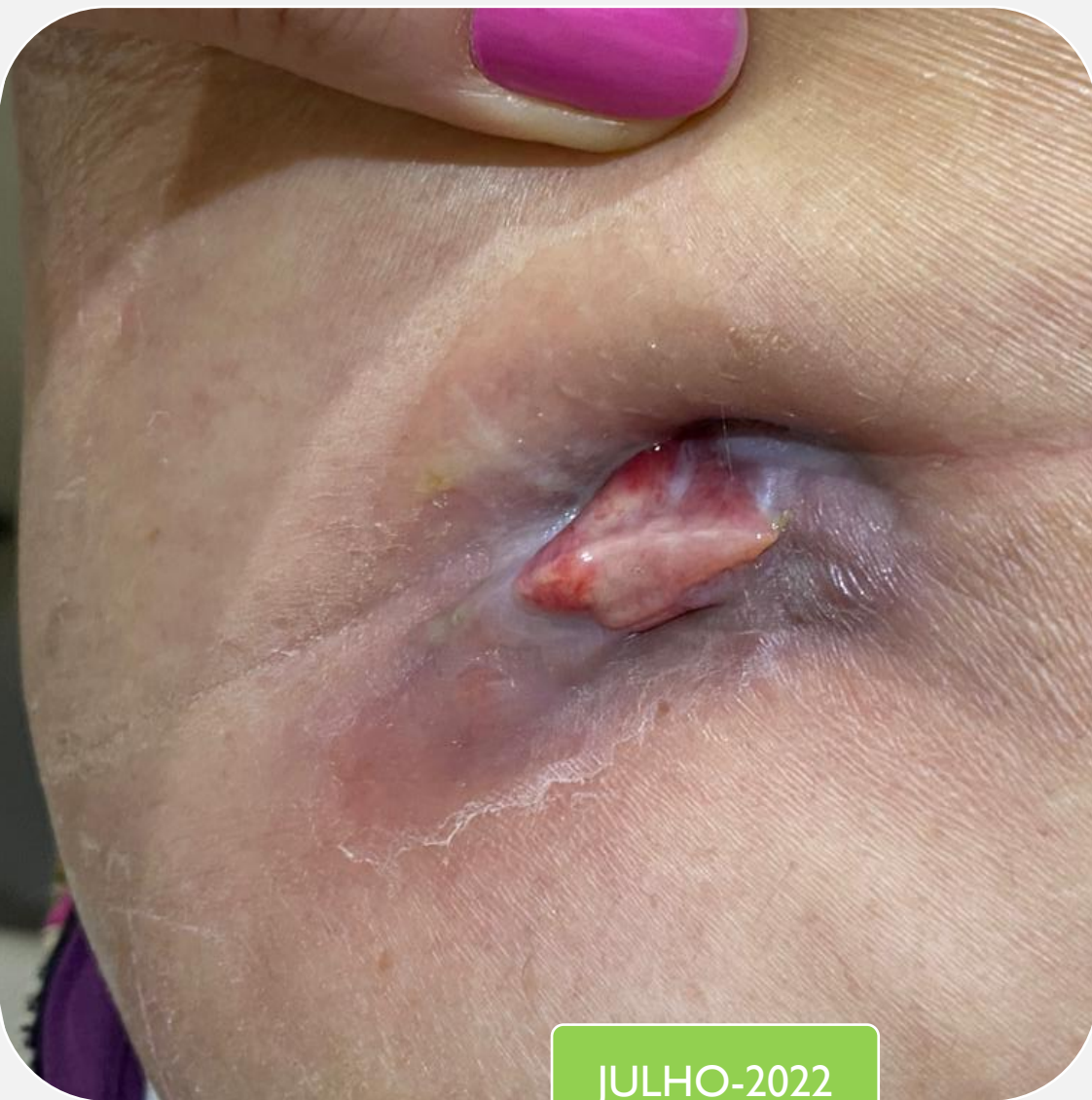

JULHO-2022



ABDOME

**LINHA AXILAR
MÉDIA**

DORSO



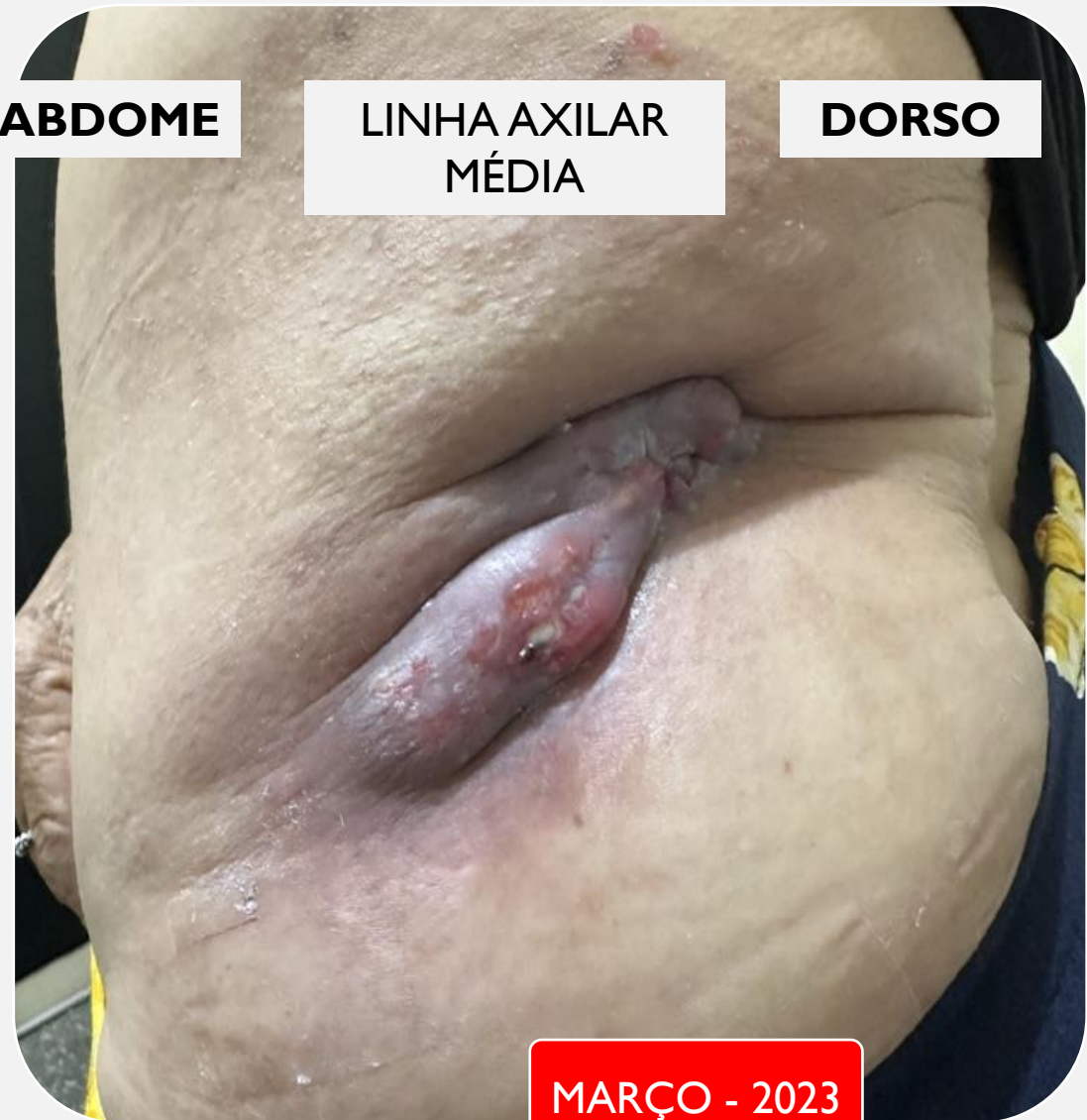

MARÇO - 2023

HEMOGRAMA



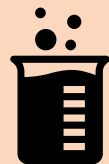

HB 9,5

LEU 8920;

HEPATOGRAMA



TGO 19

TGP 12

BT 0,18

BD 0,10

BI 0,08

FUNÇÃO
RENAL



CR 0,90

UR 36

SOROLOGIAS

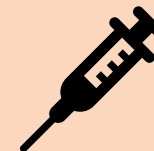

**ANTI HIV
NR,**

VDRL NR,

**ANTI HCV
NR;**

HBSAG NR

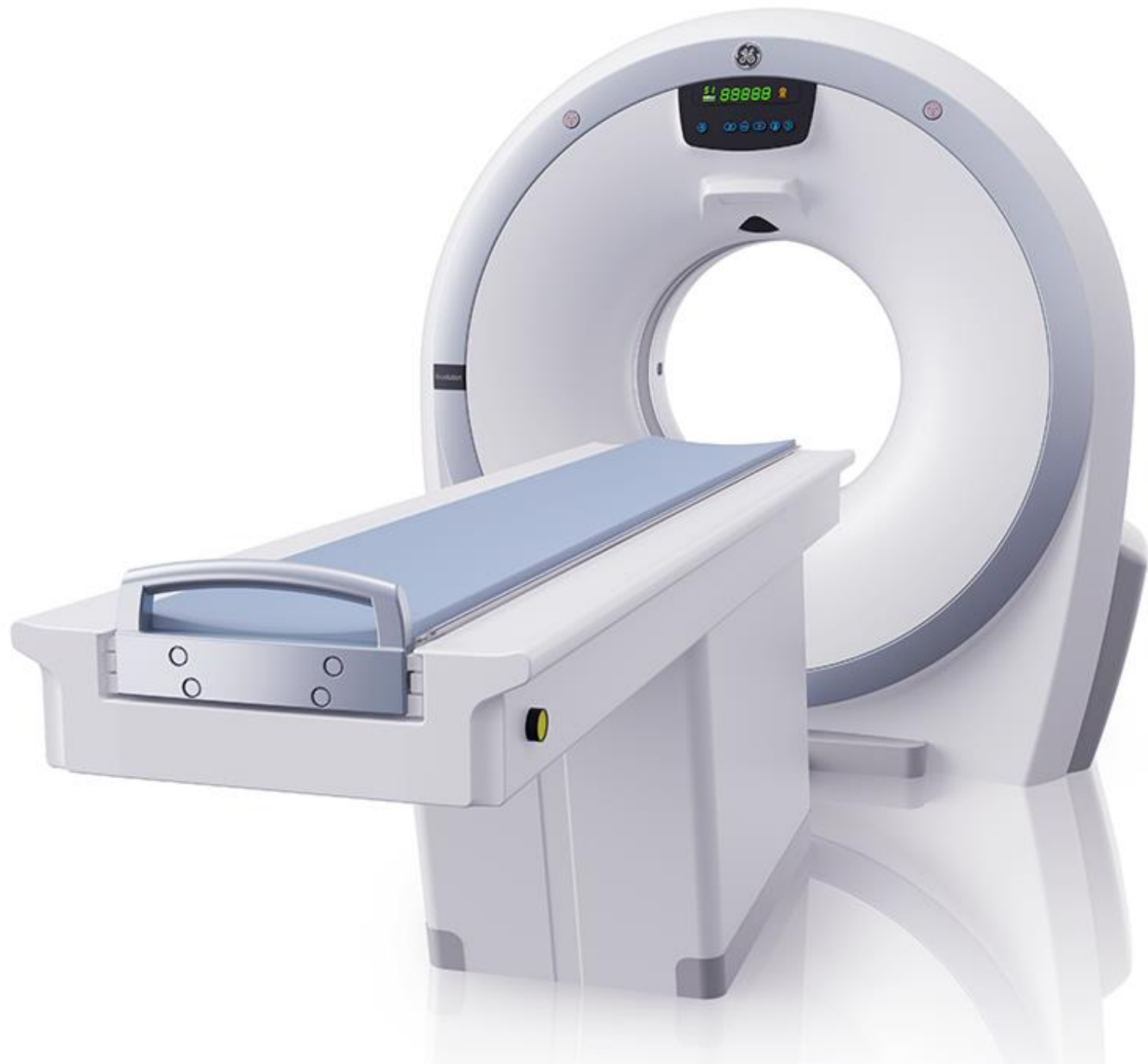

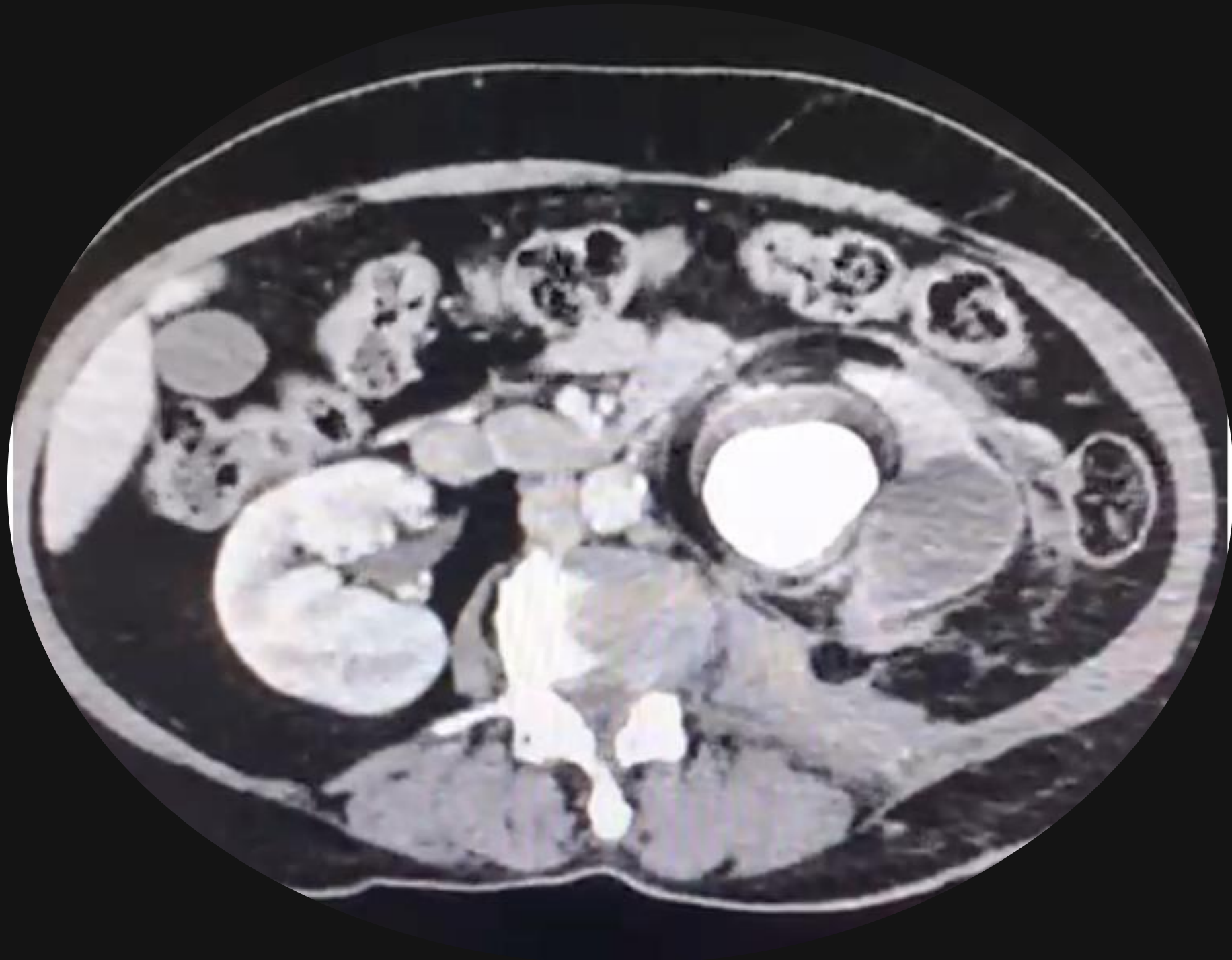

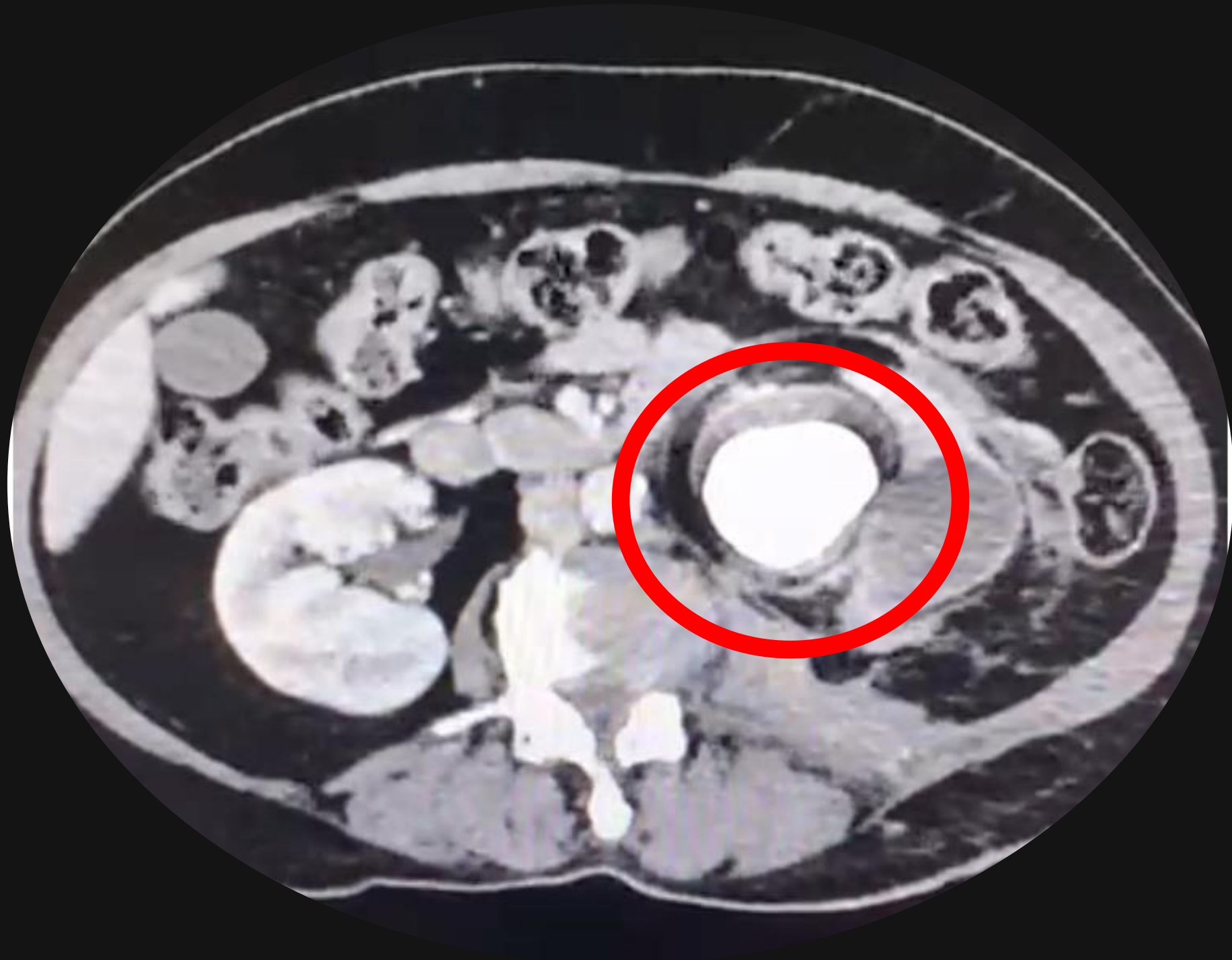

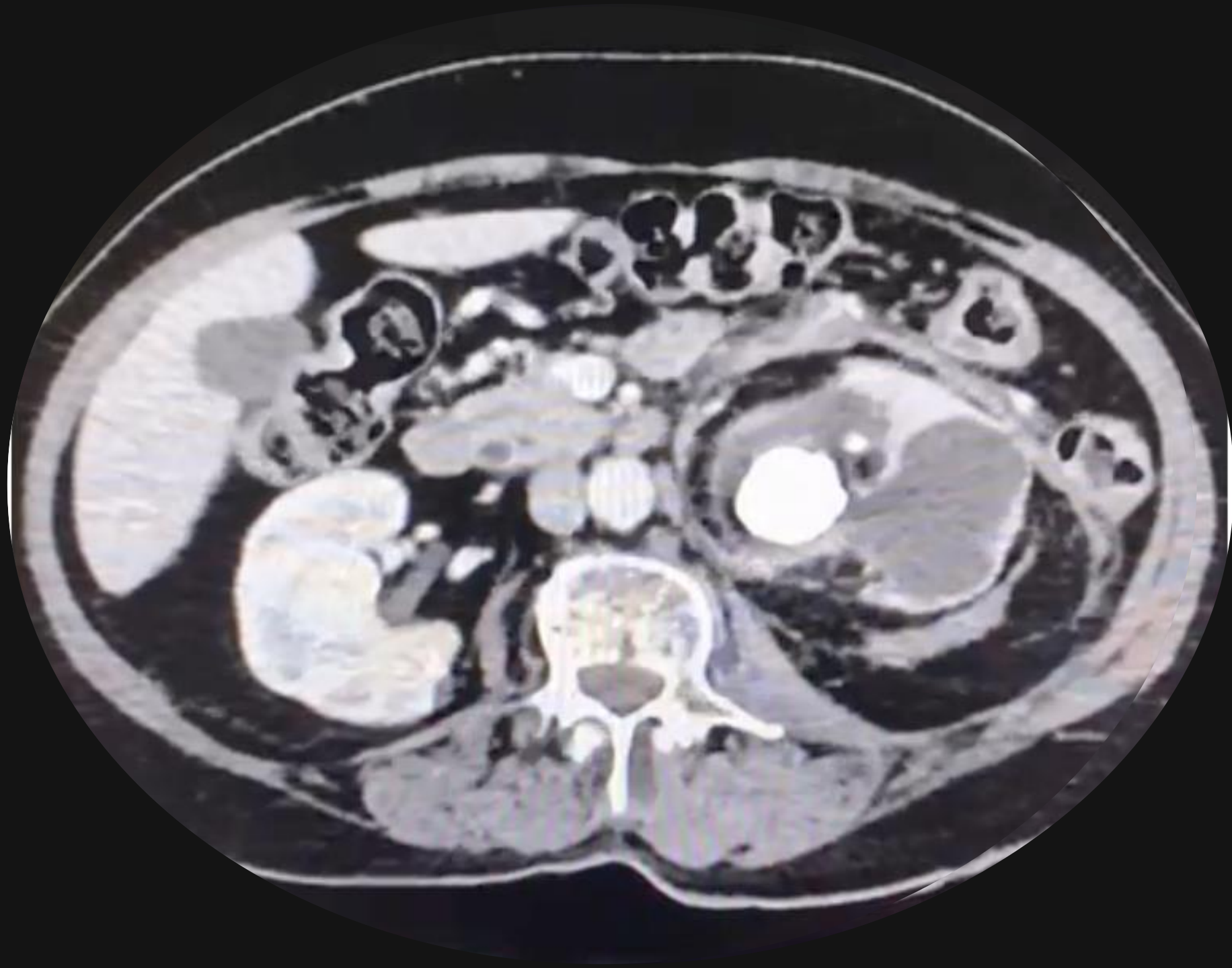

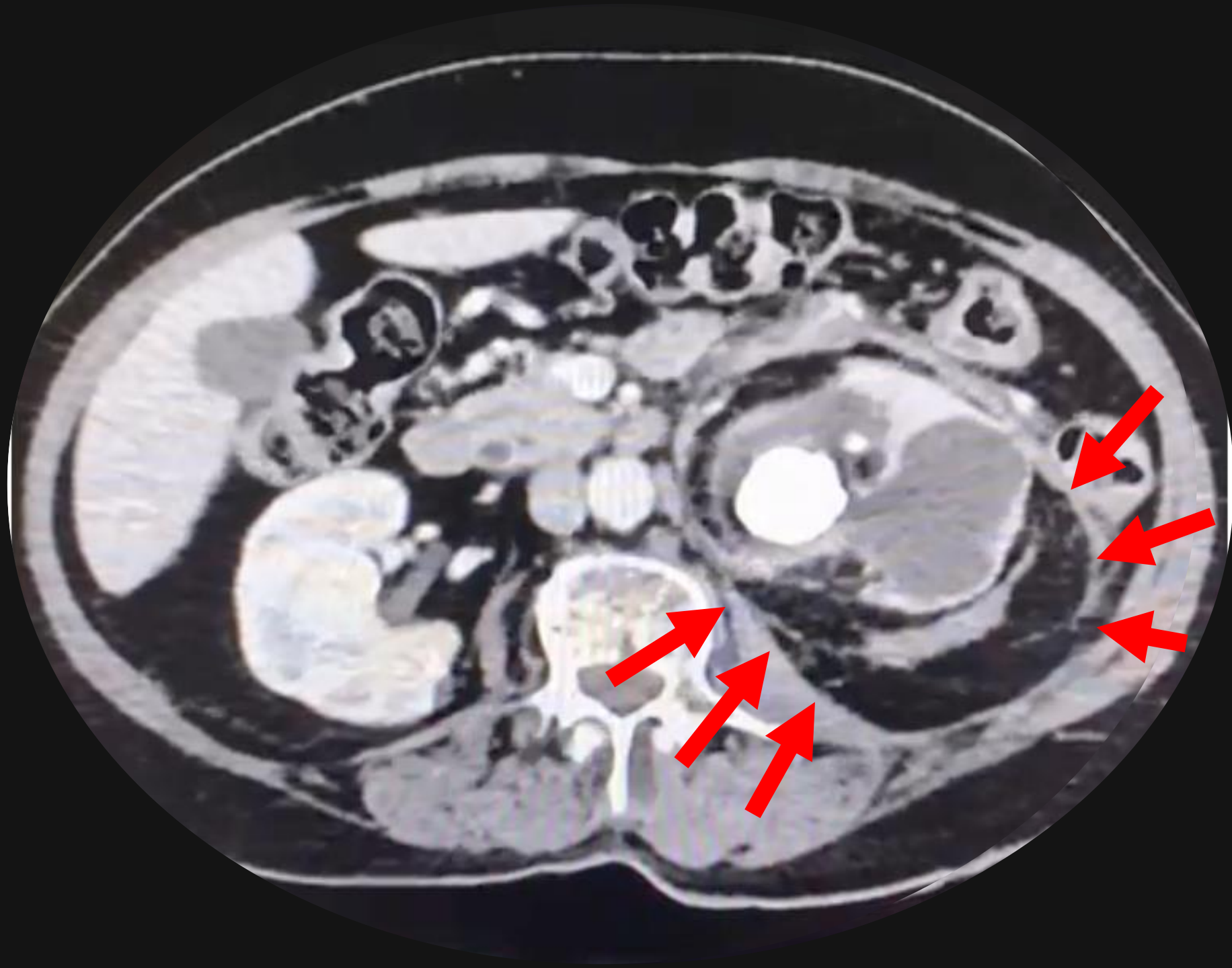

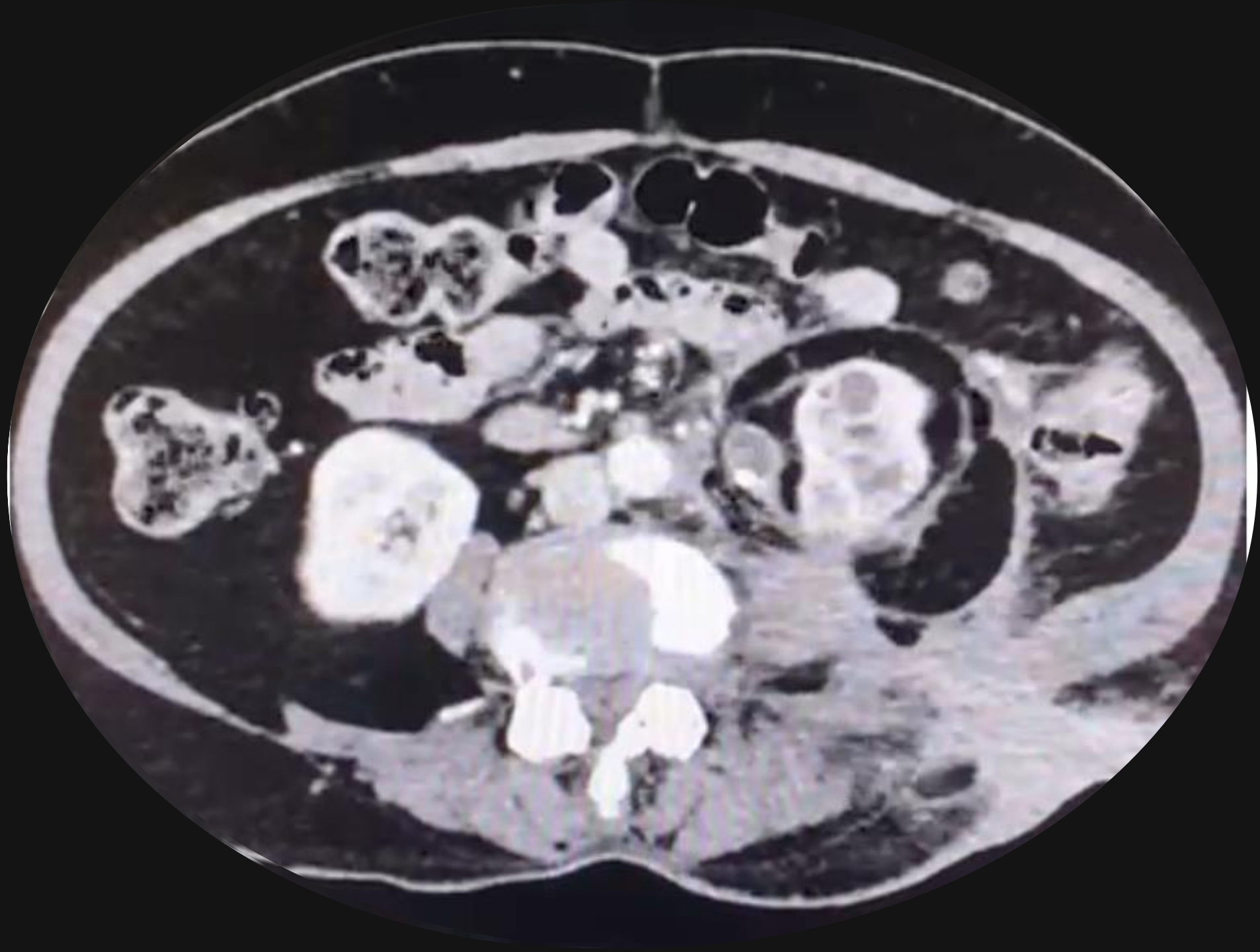

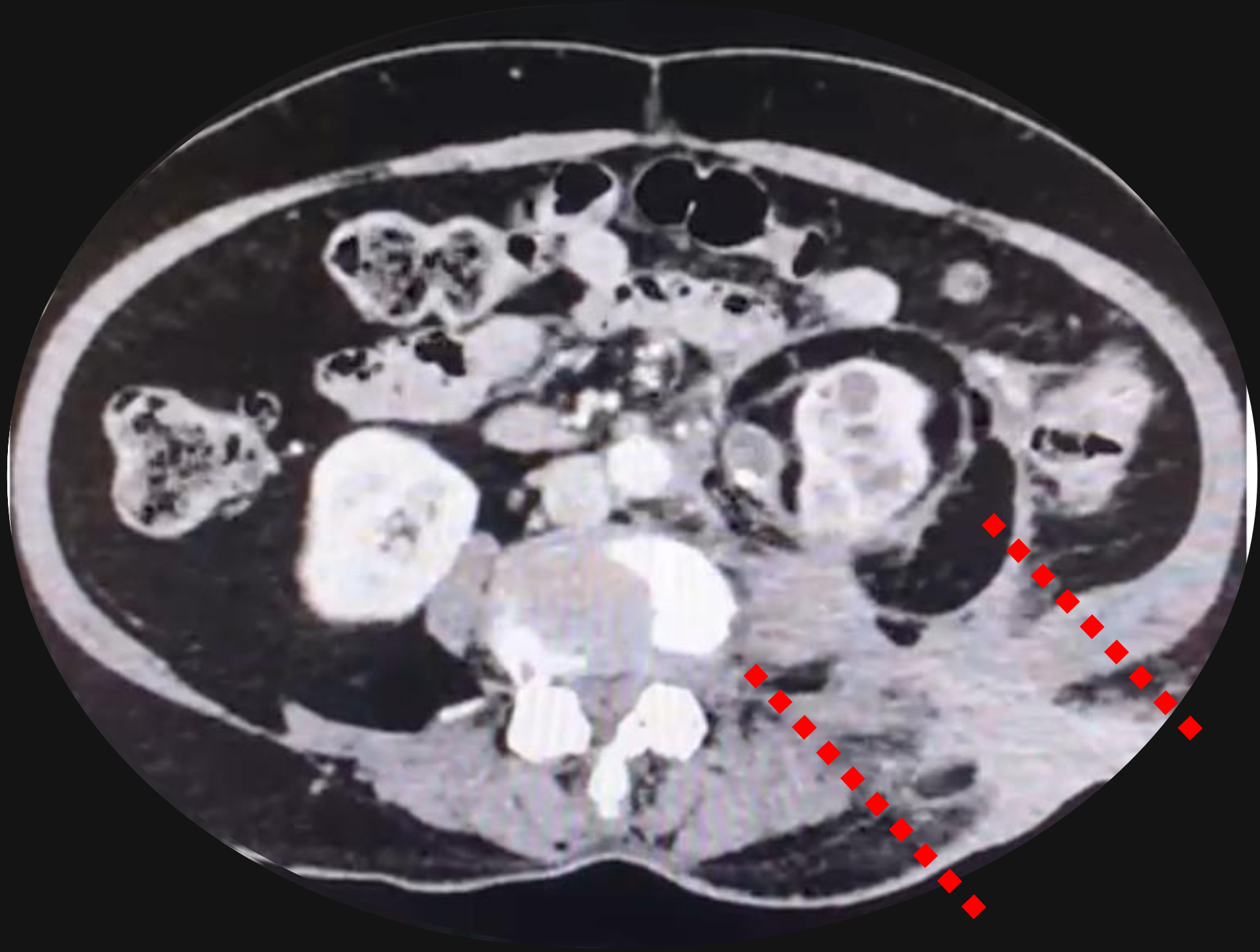

Spontaneous Nephrocutaneous Fistula: A Case Report, Update of the Literature and Management Algorithm

Emanuele Rubilotta Matteo Balzarro Alessandra Sarti Walter Artibani

Department of Urology AOUI Verona, Verona, Italy



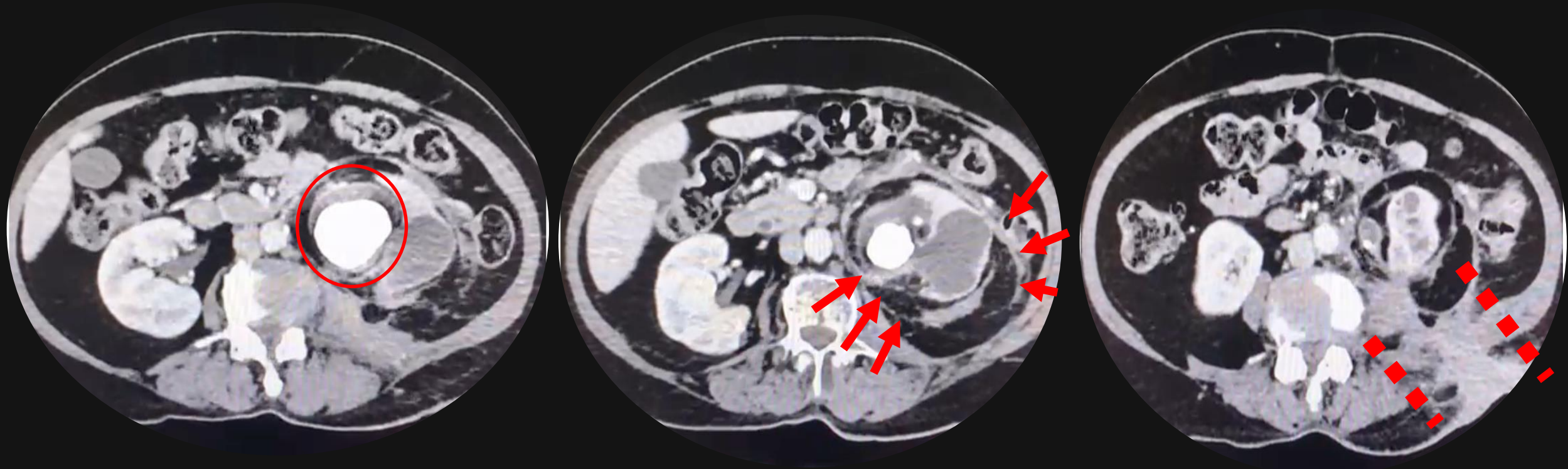

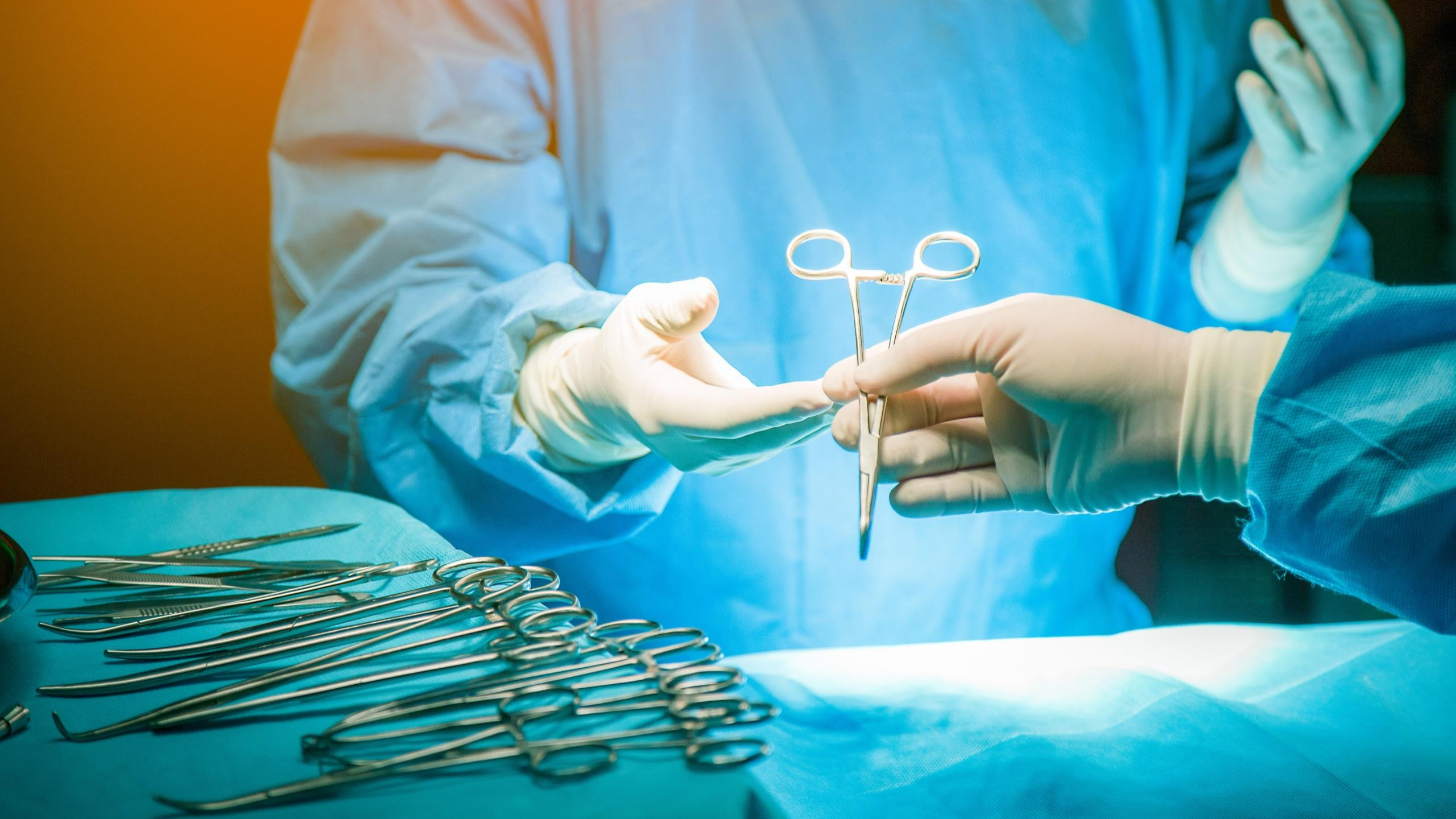

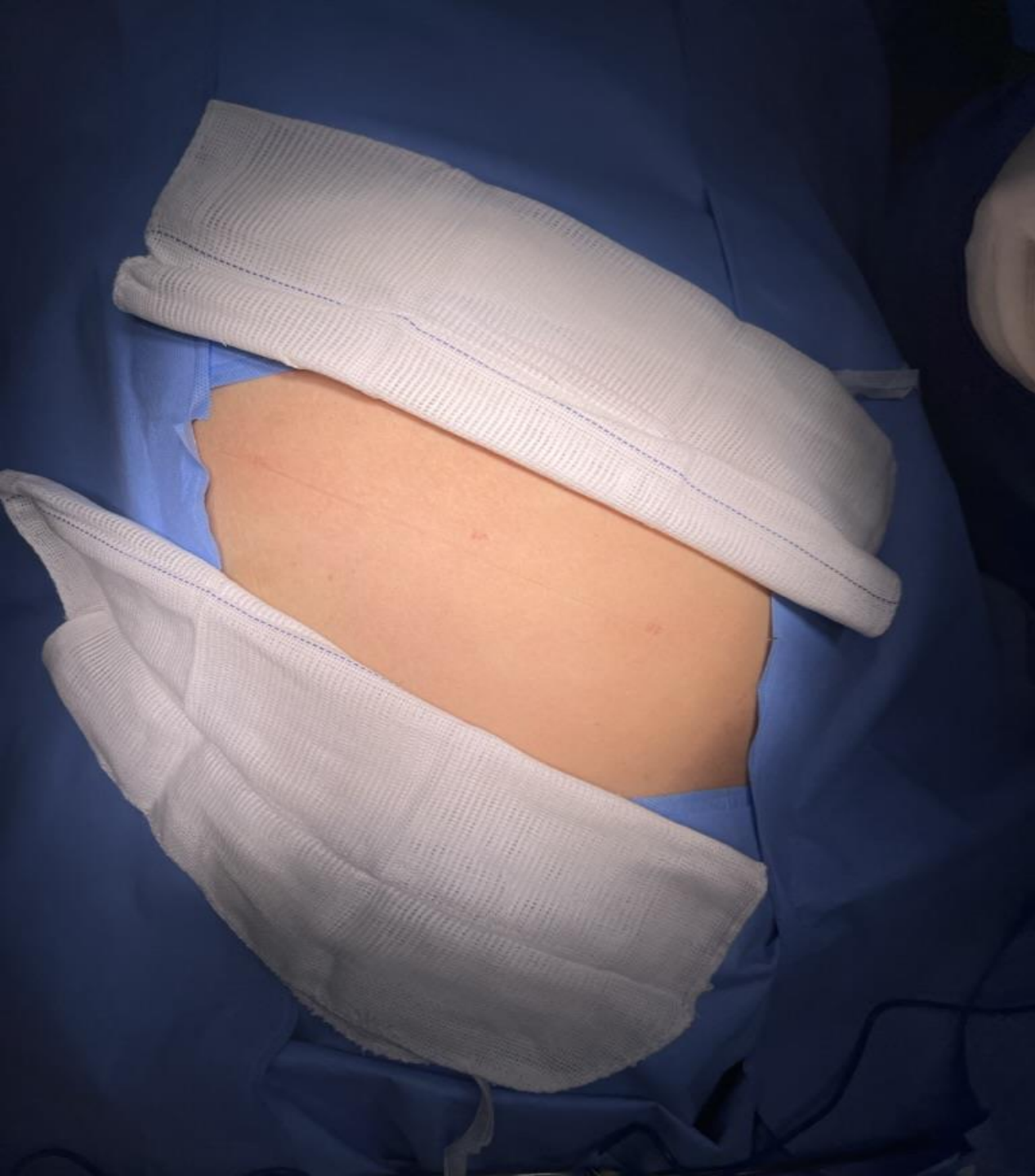

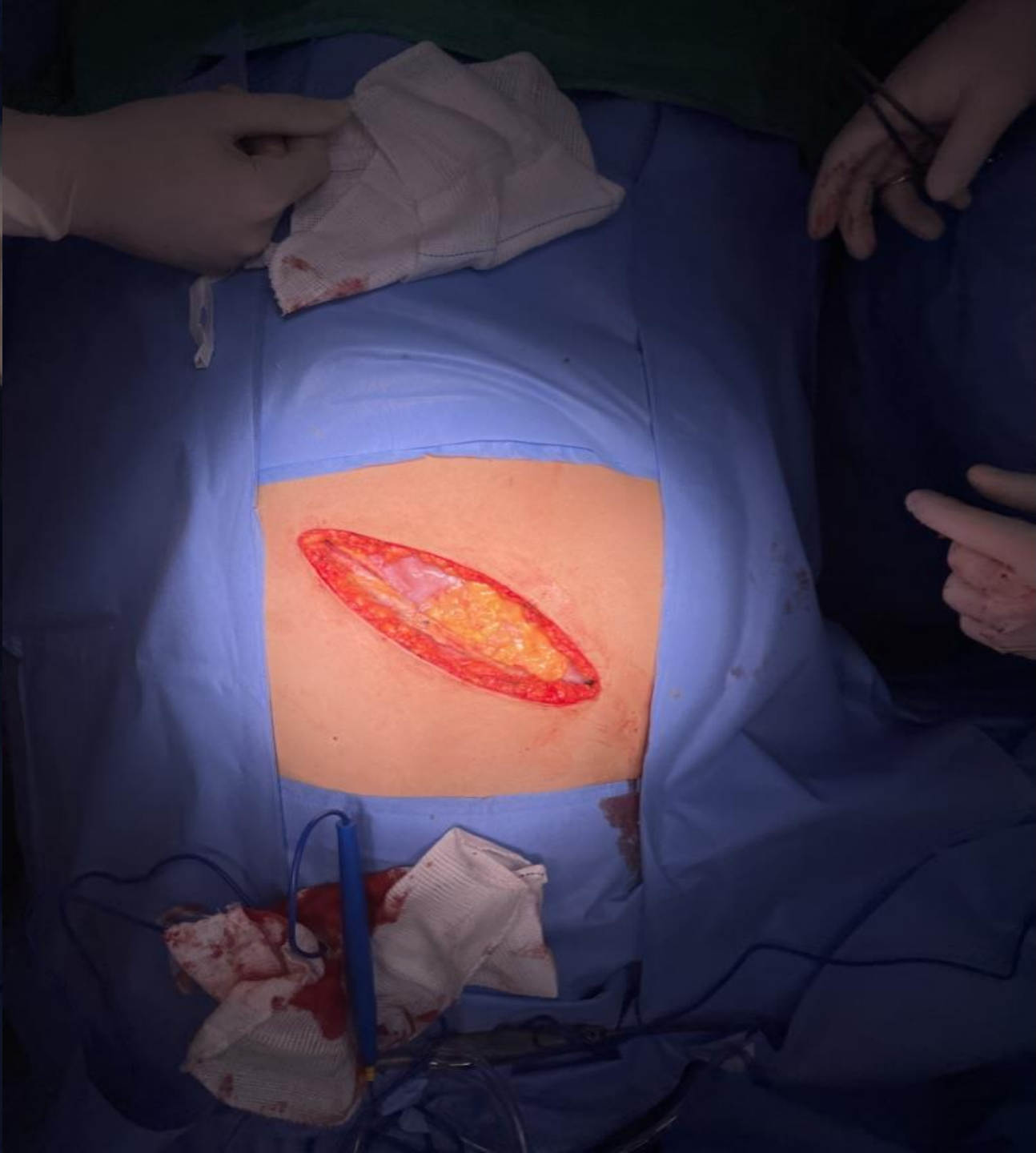

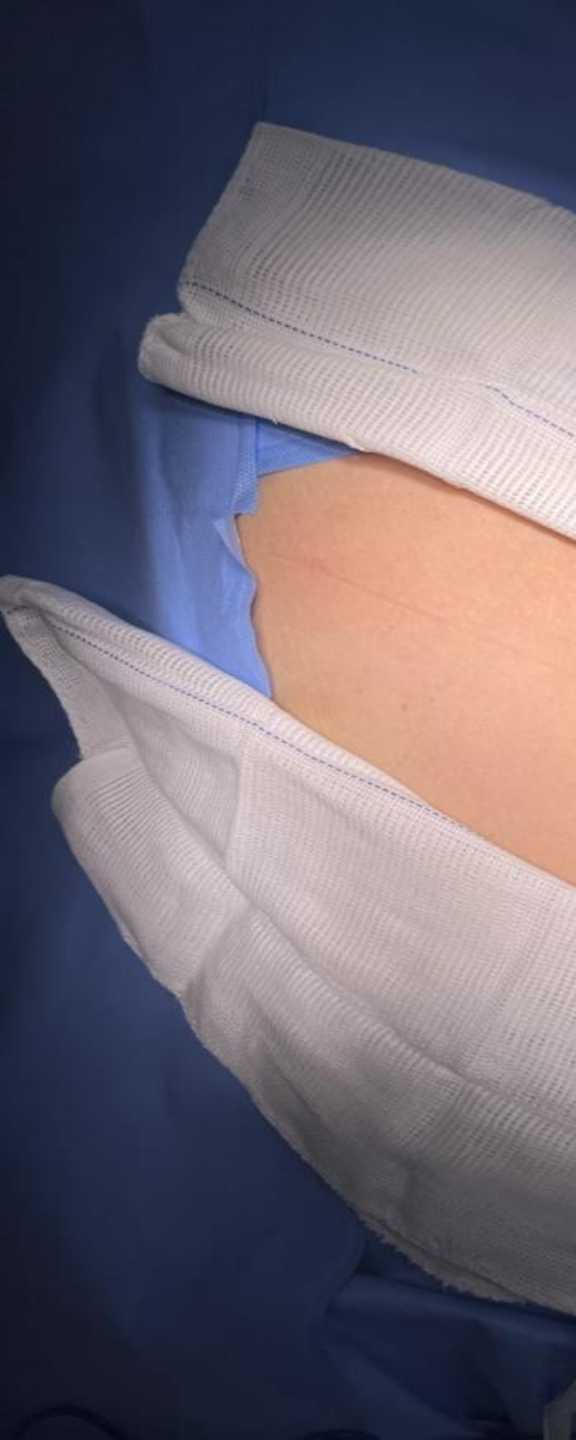

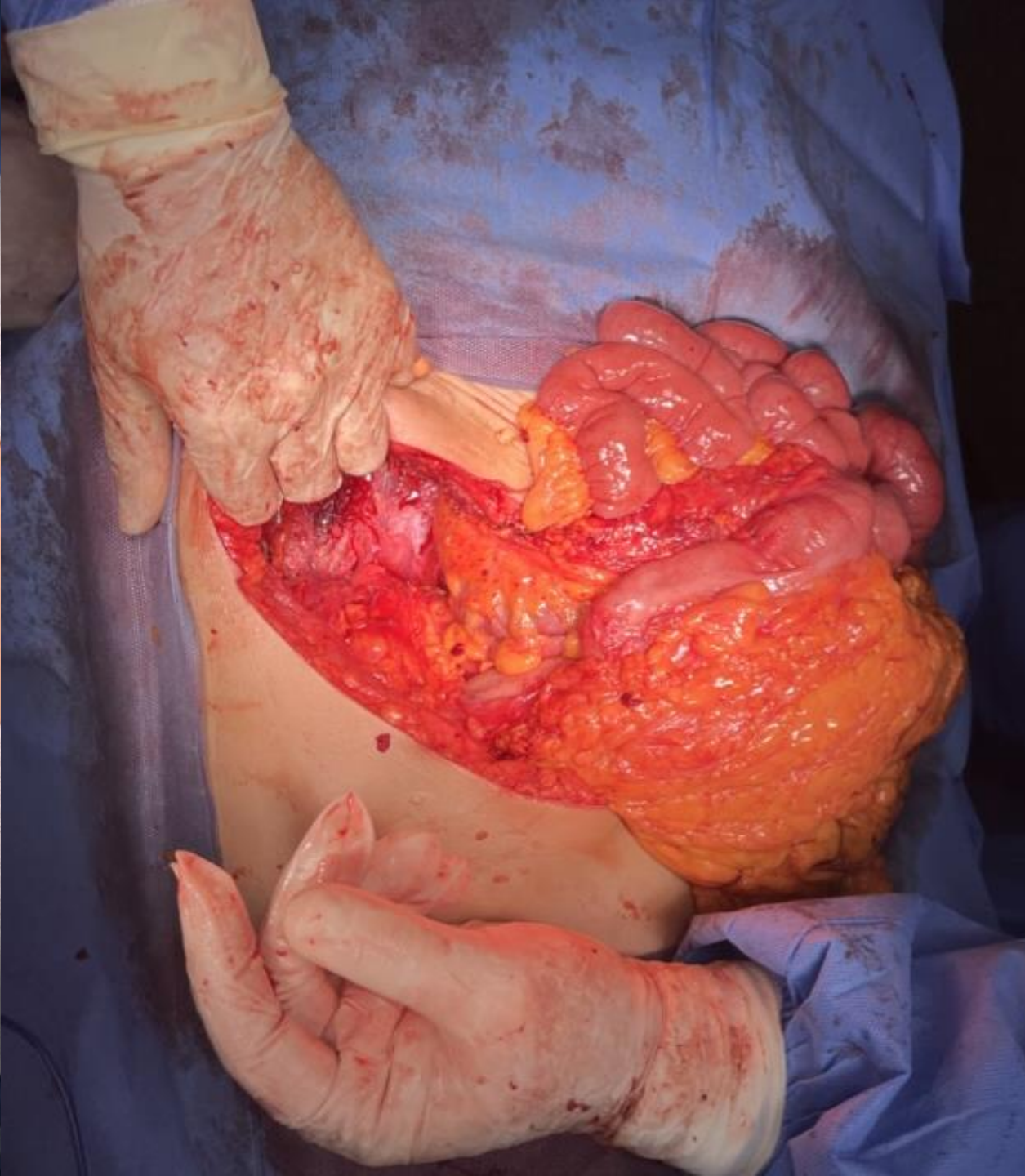

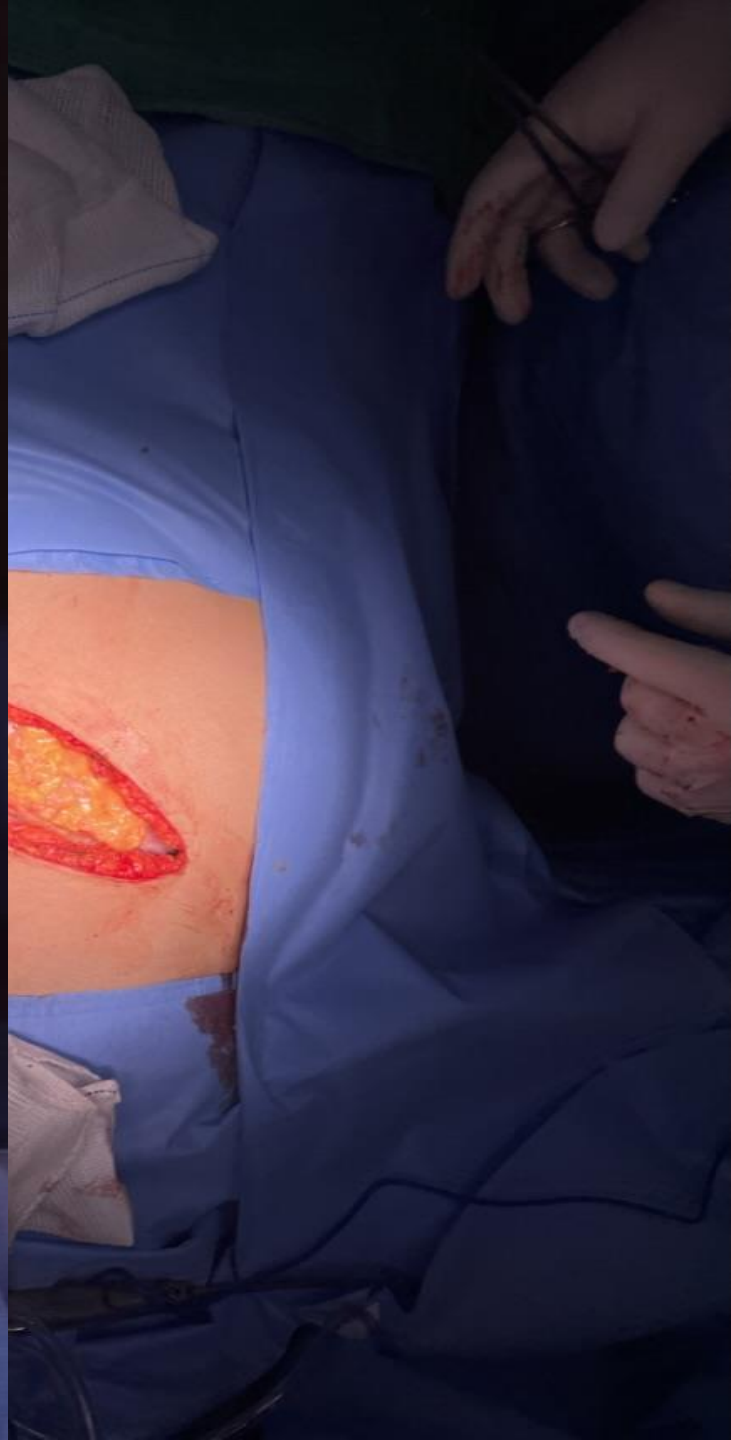

17 cm







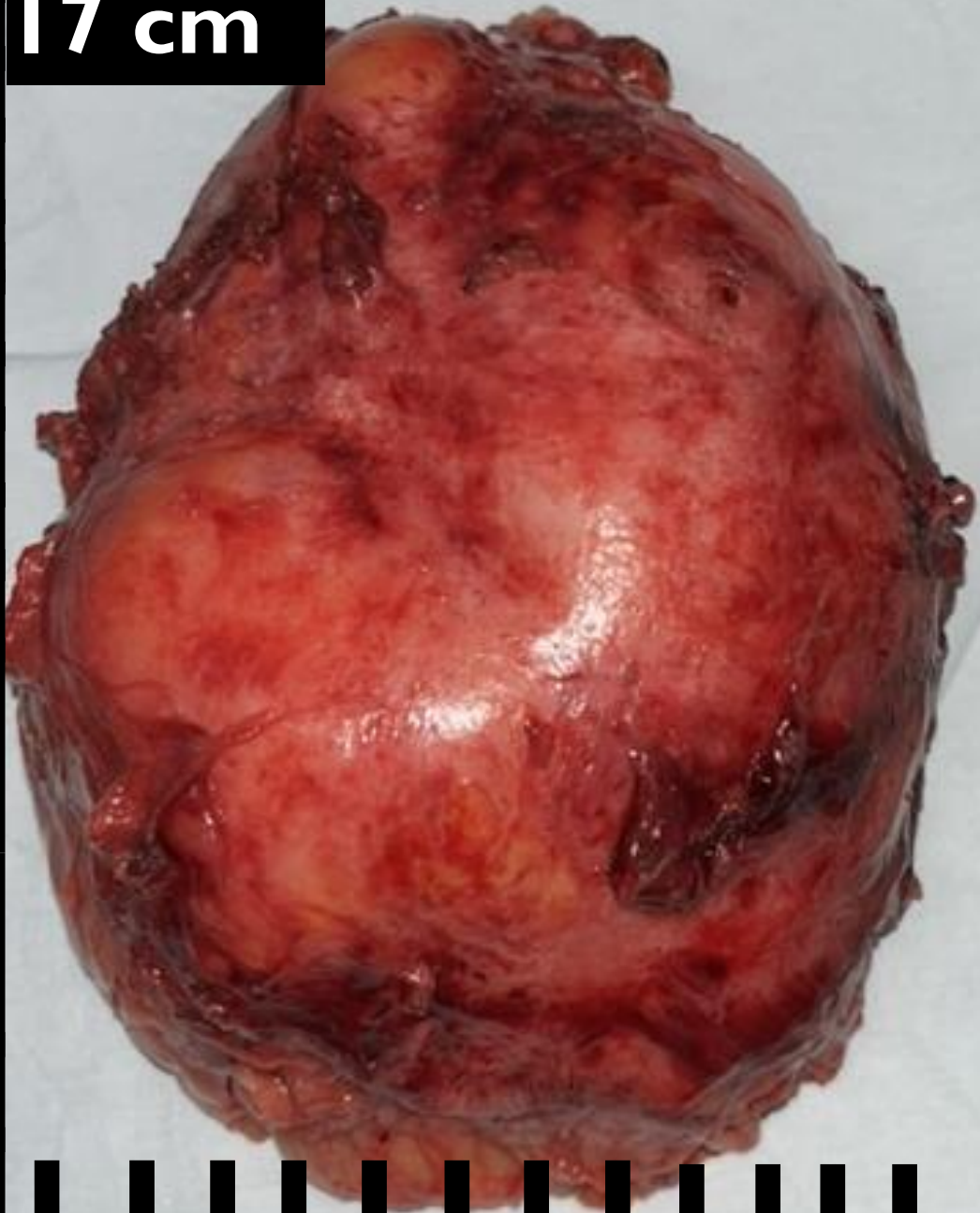

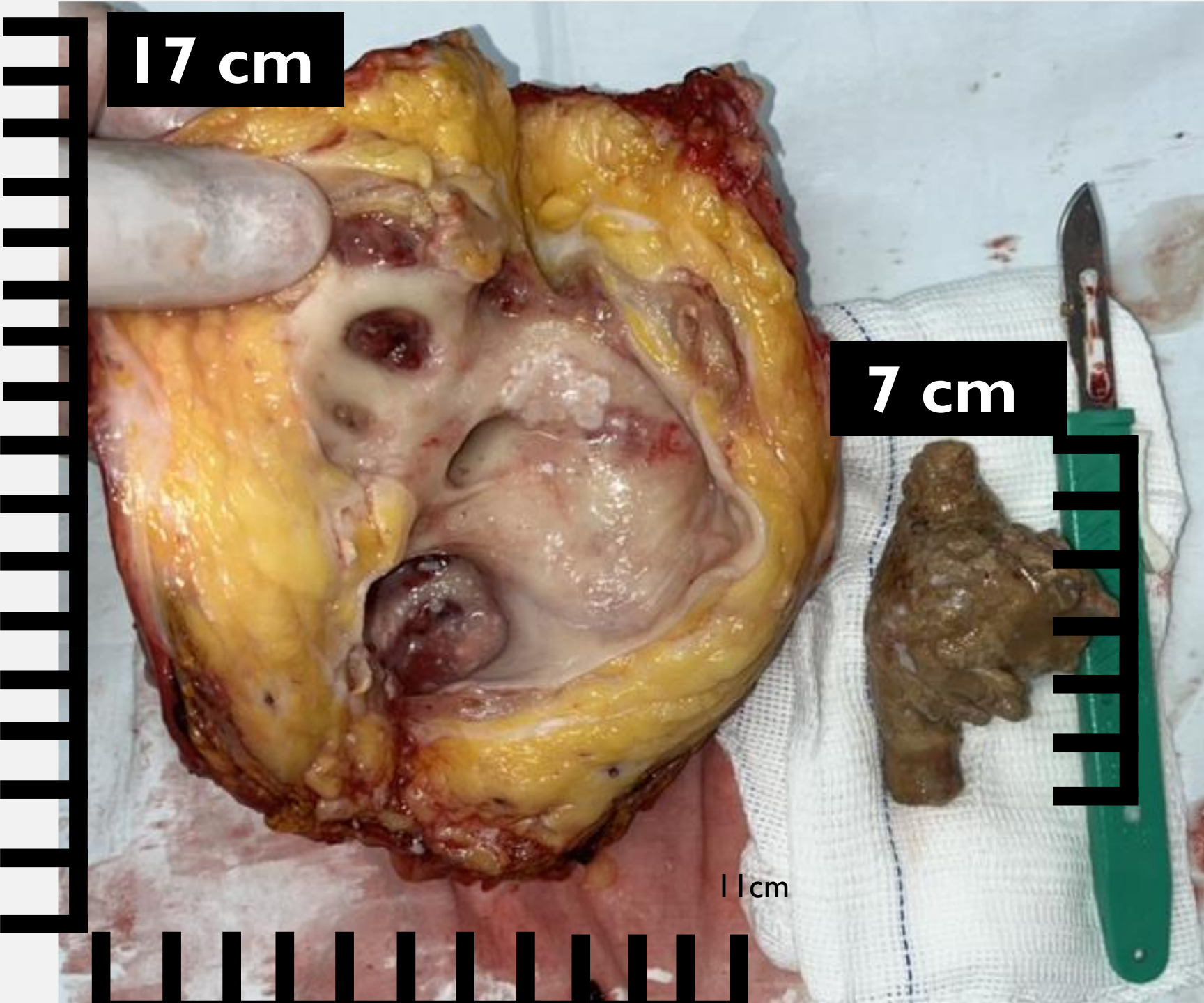

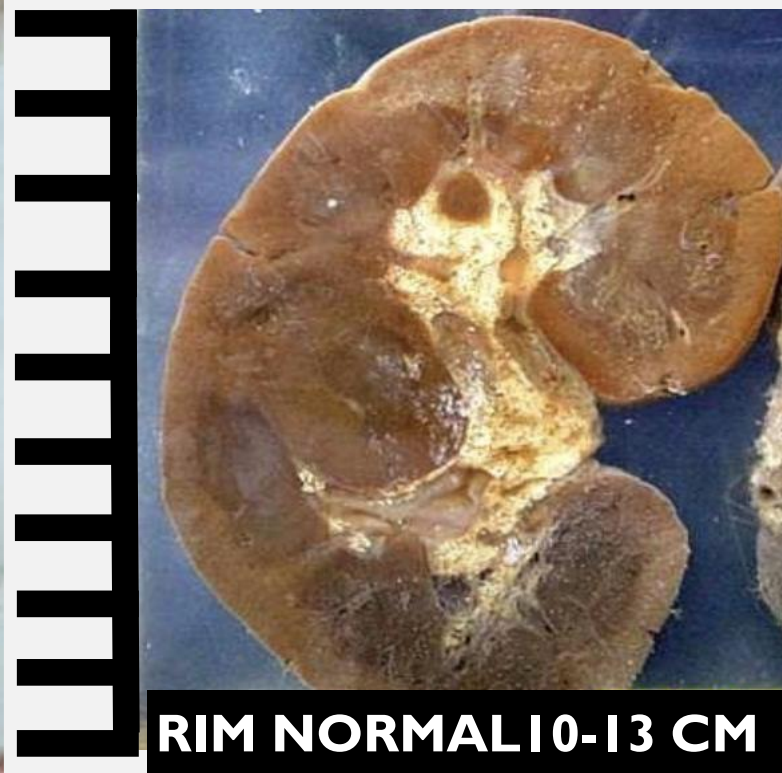

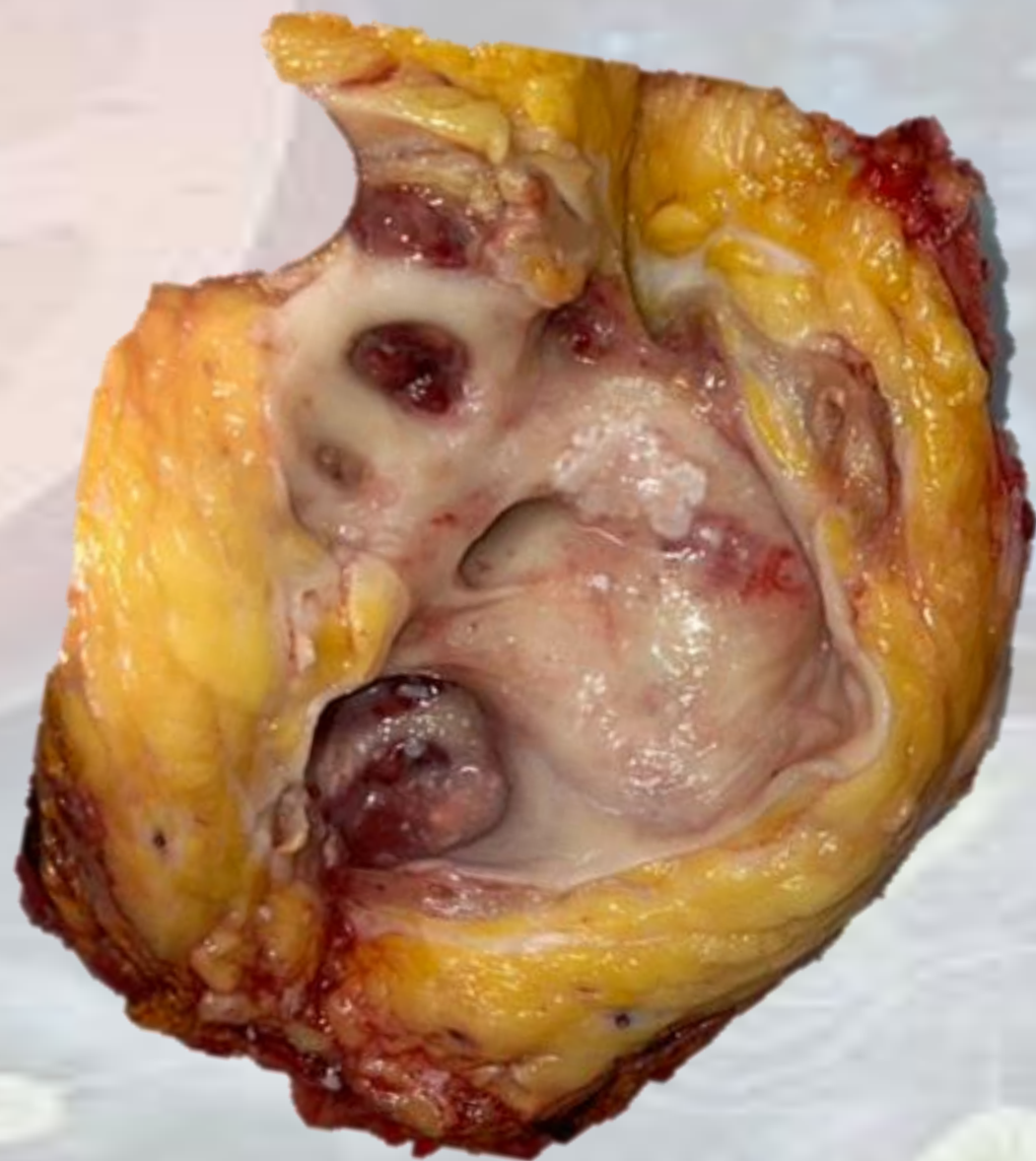

Spontaneous Nephrocutaneous Fistula: A Case Report, Update of the Literature and Management Algorithm

Urol Int 2016;97:241–246

Emanuele Rubilotta Matteo Balzarro Alessandra Sart

Department of Urology AOUI Verona, Verona, Italy

Urologia
Internationalis



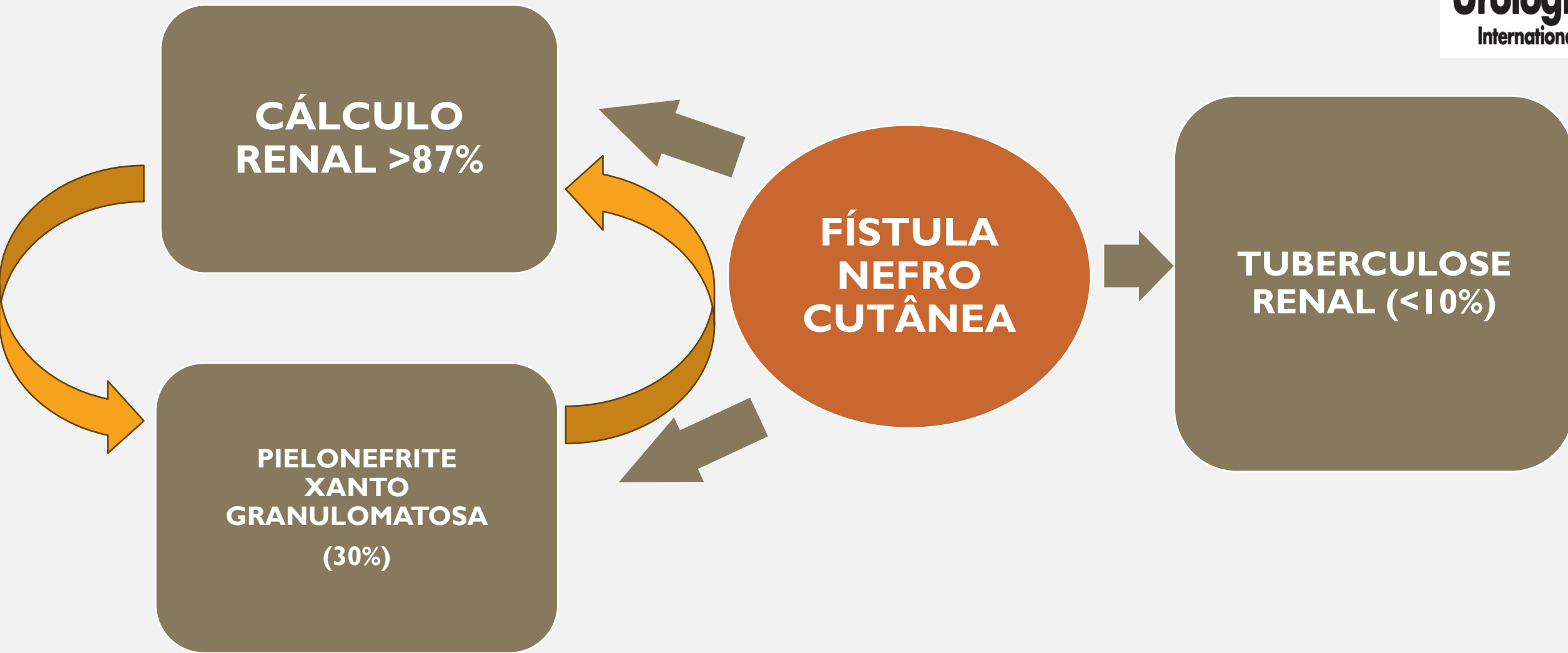

(xanthogranulomatous pyelonephritis) AND (cutaneous fistula)



RESULTS BY YEAR

27 RESULTS

<< < Page 1 of 3 > >>



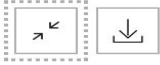

1985



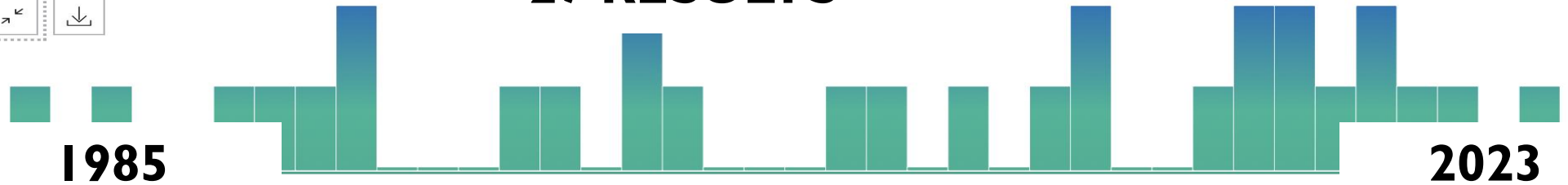

2023

SEXO

- 15/28 (53%) ♂
- 13/28 (47%) ♀

IDADE

- 54 (5-90)

CONDUTA

- TC
- NEFRECTOMIA

(xanthogranulomatous pyelonephritis) AND (cutaneous fistula)



RESULTS BY YEAR

27 RESULTS

Page 1 of 3



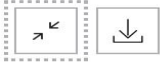

1985



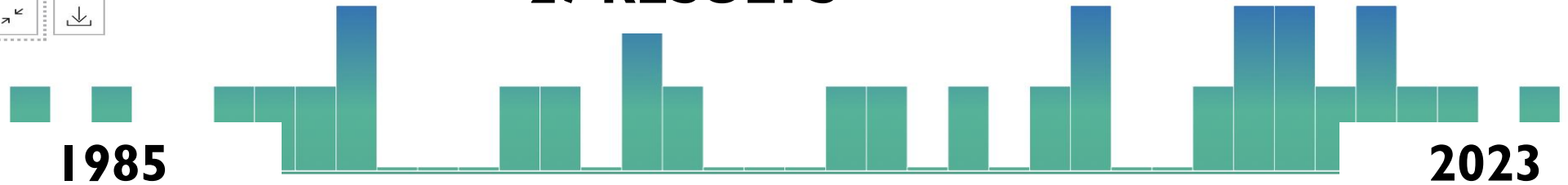

2023

Doença rara
($<1\%$)

Fistula cutânea
(1-17%)

5-7° Década de vida

70-85% obstrução
+
50-75% ITU

D4 PÓS - NEFRECTOMIA

LOMBAR



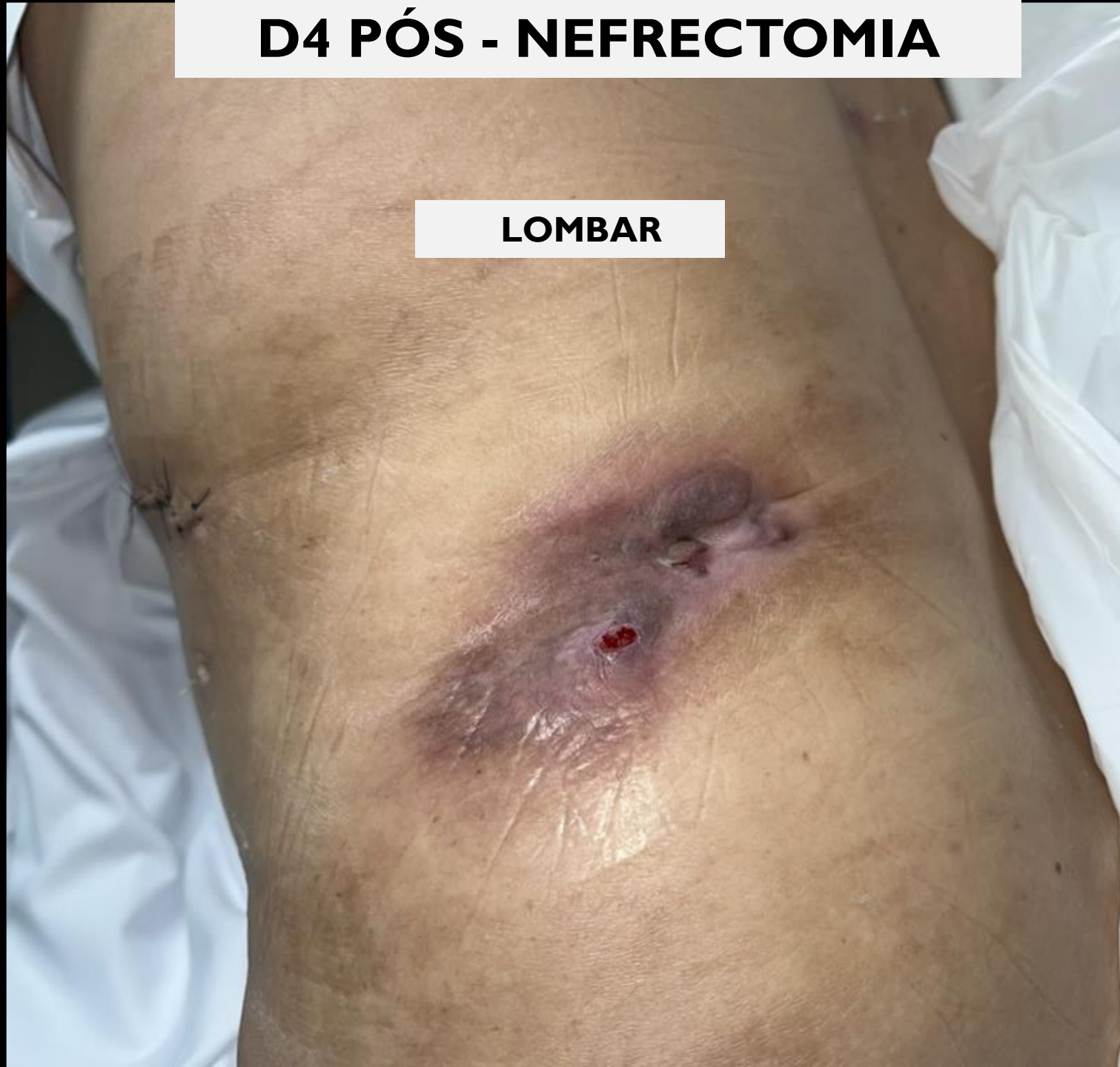

**Fístula
cicatrização
2º intenção**

PRÉ-OPERATÓRIO



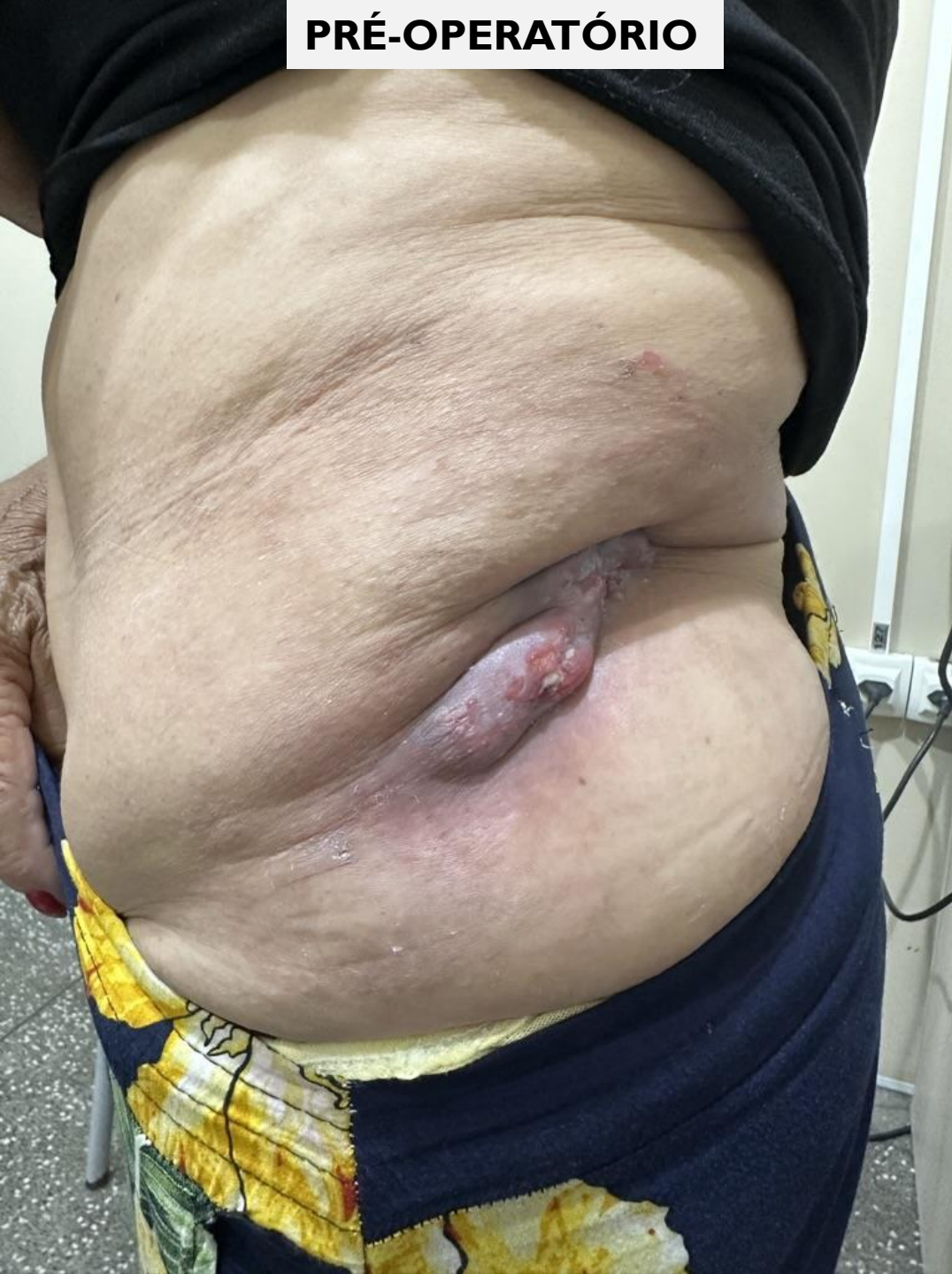

PÓS OPERATÓRIO



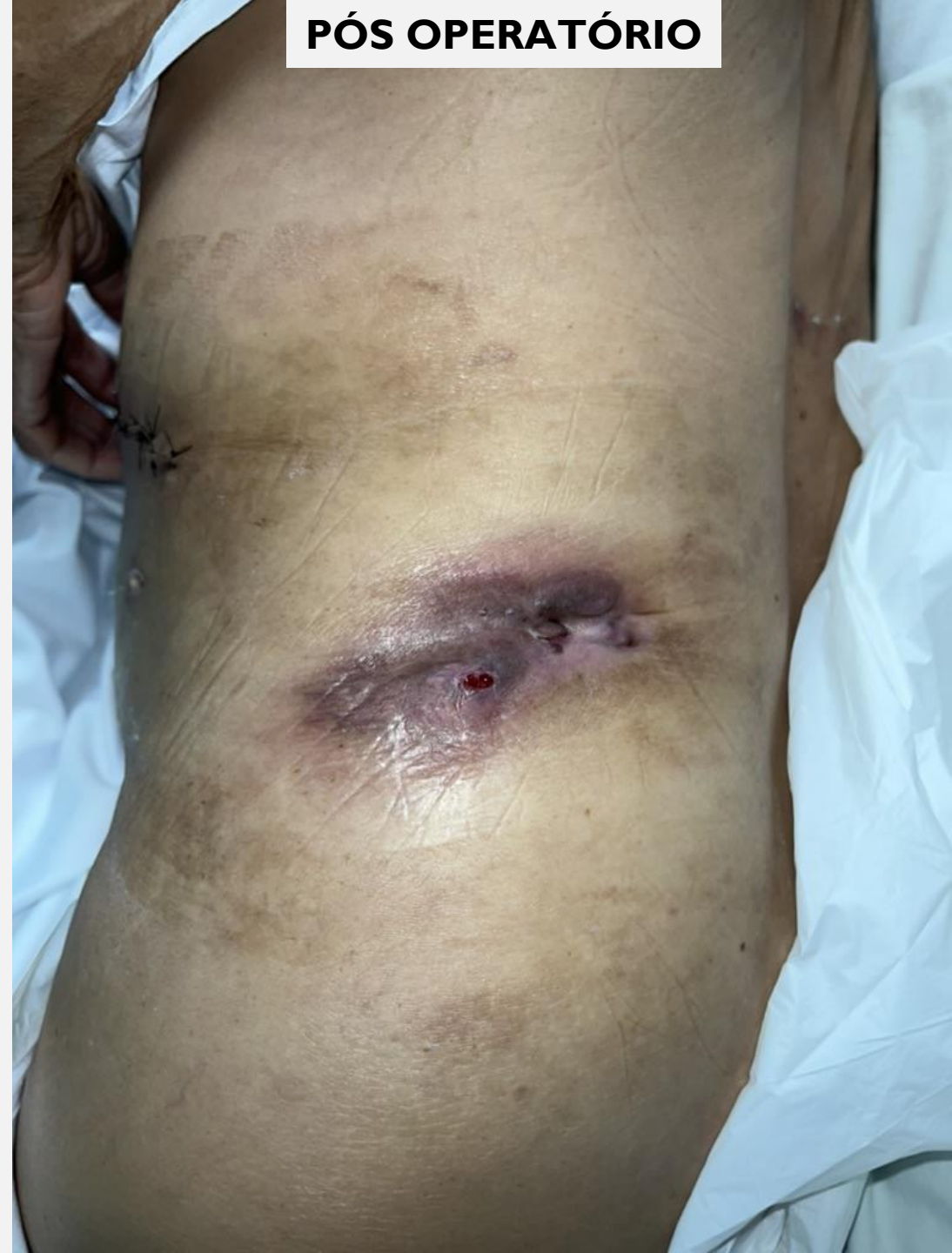

CONCLUSÃO



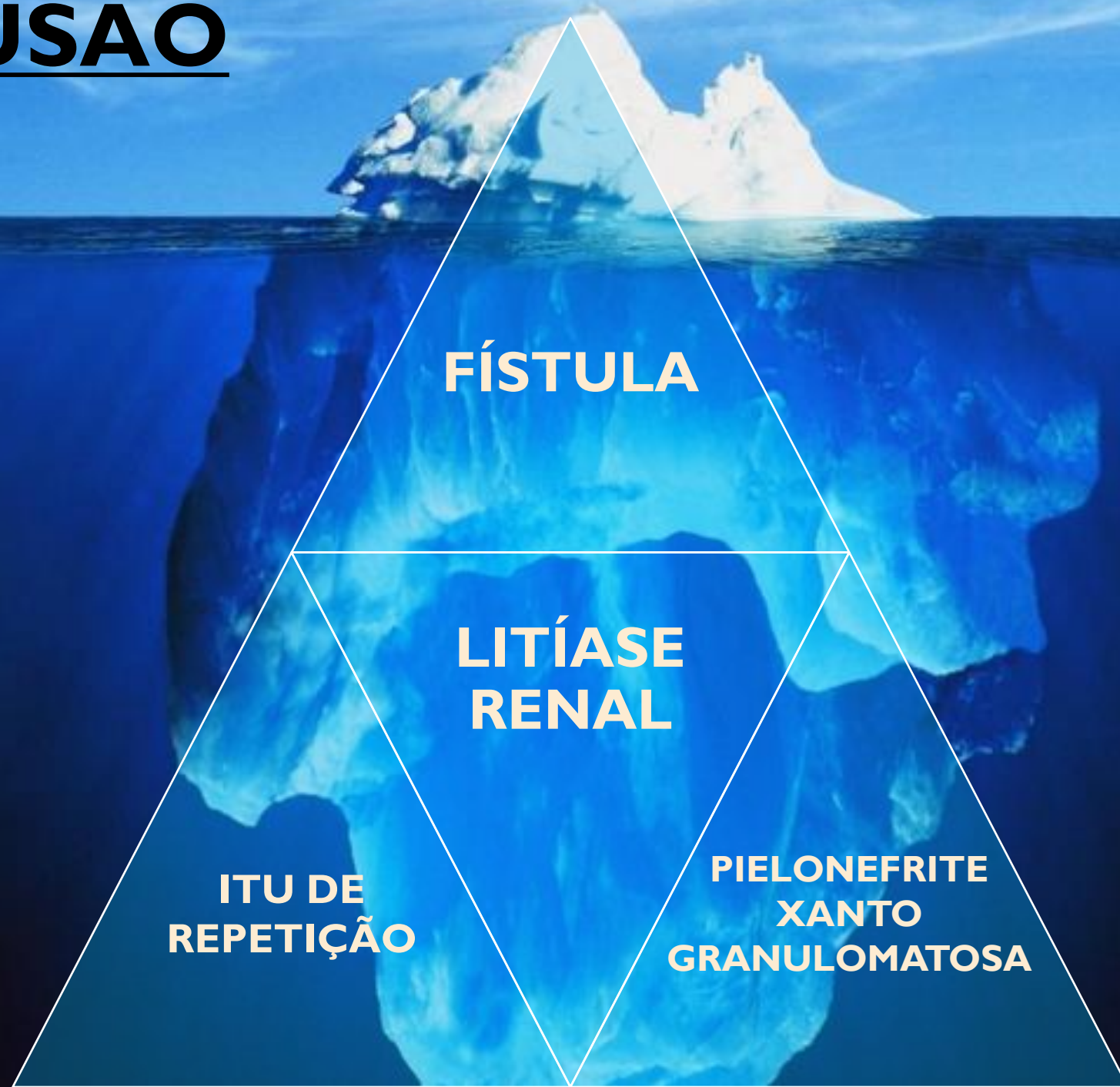

AGRADECIMENTO À EQUIPE DE UROLOGIA HFB

1. Sherman SC, Limkakeng A. Xanthogranulomatous pyelonephritis with a nephrocutaneous fistula. *J Emerg Med* 2005;29:337-8.
2. Qureshi MA. Spontaneous nephrocutaneous fistula in tuberculous pyelonephritis. *J Coll Physicians Surg Pak* 2007;17:367-8
3. Tanwar, Raman et al. "Nephrocutaneous fistula as the initial manifestation of asymptomatic nephrolithiasis: A call for radical management." *Urology annals* vol. 7,1 (2015): 94-6. doi:10.4103/0974-7796.148632
4. Hamard M, Amzalag G, Becker CD, Poletti PA. Asymptomatic Urolithiasis Complicated by Nephrocutaneous Fistula. *J Clin Imaging Sci.* 2017 Feb 20;7:9. doi: 10.4103/jcis.JCIS_83_16. PMID: 28299237; PMCID: PMC5341303.
5. Kuo, Chin-Chi et al. "Xanthogranulomatous pyelonephritis: critical analysis of 30 patients." *International urology and nephrology* vol. 43,1 (2011): 15-22. doi:10.1007/s11255-010-9778-8
6. Hamard, Marion et al. "Asymptomatic Urolithiasis Complicated by Nephrocutaneous Fistula." *Journal of clinical imaging science* vol. 7 9. 20 Feb. 2017, doi:10.4103/jcis.JCIS_83_16
7. Guevara-Gutiérrez, Elizabeth et al. "Odontogenic cutaneous fistulas: clinical and epidemiologic characteristics of 75 cases." *International journal of dermatology* vol. 54,1 (2015): 50-5. doi:10.1111/ijd.12262
8. Kazemi, Reza et al. "Spontaneous nephrocutaneous fistula due to xanthogranulomatous pyelonephritis with secondary enterocutaneous fistula: a rare case report." *American journal of clinical and experimental urology* vol. 9,2 177-181. 15 Apr. 2021
9. Bhaskar V, Sinha RJ, Purkait B, Singh V. Renal fistulae: different aetiologies, similar management. *BMJ Case Rep.* 2017 Jul 14;2017:bcr2017219678. doi: 10.1136/bcr-2017-219678. PMID: 28710235; PMCID: PMC5534845.
10. Hamard, Marion et al. "Asymptomatic Urolithiasis Complicated by Nephrocutaneous Fistula." *Journal of clinical imaging science* vol. 7 9. 20 Feb. 2017, doi:10.4103/jcis.JCIS_83_16
11. Korkes, Fernando et al. "Xanthogranulomatous pyelonephritis: clinical experience with 41 cases." *Urology* vol. 71,2 (2008): 178-80. doi:10.1016/j.urology.2007.09.026
12. Alazab, Rami et al. "Spontaneous Nephrocutaneous Fistula: Rare Complication of Xanthogranulomatous Pyelonephritis." *Urology case reports* vol. 11 44-46. 24 Jan. 2017,

13. Jesrani G, Gupta S, Raju T, Bhardwaj N, Gupta M. Bilateral Renal Replacement Lipomatosis: A Case Report on Rare Complication of Obstructive Uropathy. *Cureus*. 2021 Jul 23;13(7):e16596. doi: 10.7759/cureus.16596. PMID: 34447641; PMCID: PMC8380856.
14. Rubilotta, Emanuele et al. "Spontaneous Nephrocutaneous Fistula: A Case Report, Update of the Literature and Management Algorithm." *Urologia internationalis* vol. 97,2 (2016): 241-6. doi:10.1159/000360403
15. Bhaskar V, Sinha RJ, Purkait B, Singh V. Renal fistulae: different aetiologies, similar management. *BMJ Case Rep*. 2017 Jul 14;2017:bcr2017219678. doi: 10.1136/bcr-2017-219678. PMID: 28710235; PMCID: PMC5534845.
16. Weissman S, Ghaffar M, Safavian D, Rubal S, Khabut A, Maruf MG, Krzyzak M. Nephrocutaneous Fistula due to Xanthogranulomatous Pyelonephritis. *Cureus*. 2018 Oct 19;10(10):e3467. doi: 10.7759/cureus.3467. PMID: 30585283; PMCID: PMC6300388.
17. Tanwar, Raman et al. "Nephrocutaneous fistula as the initial manifestation of asymptomatic nephrolithiasis: A call for radical management." *Urology annals* vol. 7,1 (2015): 94-6. doi:10.4103/0974-7796.148632
18. Moudi E, Darzi M, Ramzani S, Akbarzadeh Pasha A. Xanthogranulomatous pyelonephritis combined with emphysematous pyelonephritis: A rare case report. *Caspian J Intern Med*. 2021;12(Suppl 2):S505-S508. doi: 10.22088/cjim.12.0.505. PMID: 34760116; PMCID: PMC8559650.
19. Zambrano, Ibardo A et al. "Xanthogranulomatous Pyelonephritis Manifesting as a Nephrocutaneous Fistula in a 5-Year-Old Female." *Urology* vol. 105 (2017): 24-28. doi:10.1016/j.urology.2017.01.023
20. Tran, Hong Phuong Dung et al. "Diffuse xanthogranulomatous pyelonephritis with complex spontaneous pyeloduodenal fistula: A case report." *SAGE open medical case reports* vol. 10 2050313X221098906. 13 May. 2022, doi:10.1177/2050313X221098906
21. Yang, Jae-Hyuk et al. "Delayed diagnosis of xanthogranulomatous pyelonephritis in a quadriplegic patient with uncontrolled cutaneous fistula: A case report." *Medicine* vol. 97,2 (2018): e9659. doi:10.1097/MD.00000000000009659
22. Ghaz, Hassan M et al. "An unusual presentation of xanthogranulomatous pyelonephritis: psoas abscess with reno-colic fistula." *Oxford medical case reports* vol. 2016,7 150-3. 27 Jul. 2016, doi:10.1093/omcr/omw063
23. Snoj, Ziga et al. "Late complication of a renal calculus: fistulisation to the psoas muscle, skin and bronchi." *International braz j urol : official journal of the Brazilian Society of Urology* vol. 41,4 (2015): 808-12. doi:10.1590/S1677-5538.IBJU.2014.0541

23. Snoj, Ziga et al. "Late complication of a renal calculus: fistulisation to the psoas muscle, skin and bronchi." *International braz j urol : official journal of the Brazilian Society of Urology* vol. 41,4 (2015): 808-12. doi:10.1590/S1677-5538.IBJU.2014.0541
24. Lee, Gilho, and Jeong Hee Hong. "Xanthogranulomatous pyelonephritis with nephrocutaneous fistula due to *Providencia rettgeri* infection." *Journal of medical microbiology* vol. 60,Pt 7 (2011): 1050-1052. doi:10.1099/jmm.0.028977-0
25. Blanc, A-L et al. "Pyélonéphrite chronique et pyélonéphrite xanthogranulomateuse" [Chronic pyelonephritis and xanthogranulomatous pyelonephritis]. *Medecine et maladies infectieuses* vol. 41,6 (2011): 339-42. doi:10.1016/j.medmal.2011.02.010

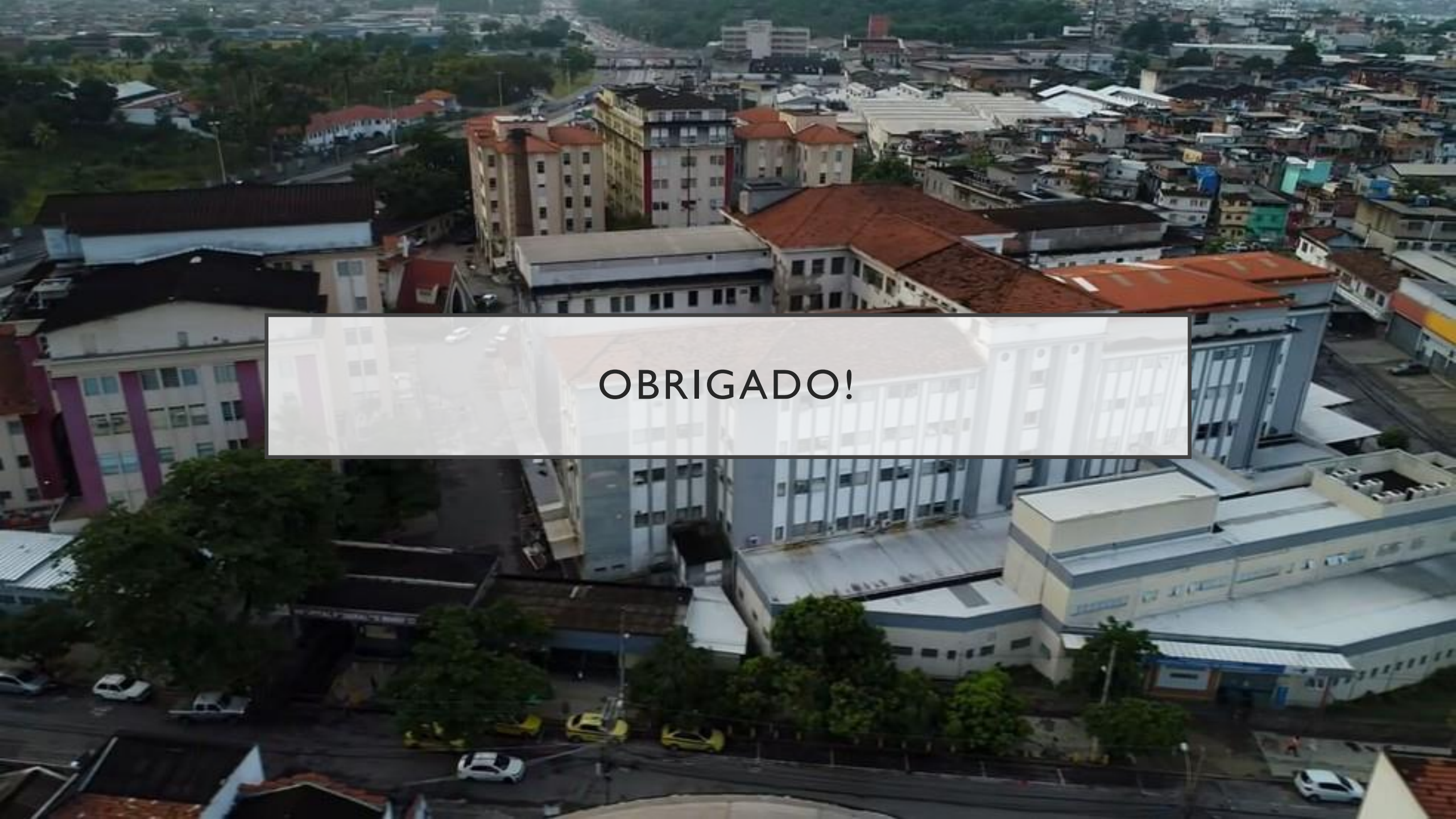

An aerial photograph of a city, likely in Brazil, showing a dense urban landscape with various buildings, including a large white building with a red roof in the foreground. A semi-transparent white rectangular box is centered over the image, containing the text "OBRIGADO!".

OBRIGADO!