



Universidade Federal do Rio de Janeiro - UFRJ
Hospital Universitário Clementino Fraga Filho - 2023

ECTRÓPIO CICATRICIAL: PREVENÇÃO E CORREÇÃO NO AMBULATÓRIO DE CIRURGIA DERMATOLÓGICA

Lívia Carla Ribeiro
Cleide Ishida
Caroline Brandão



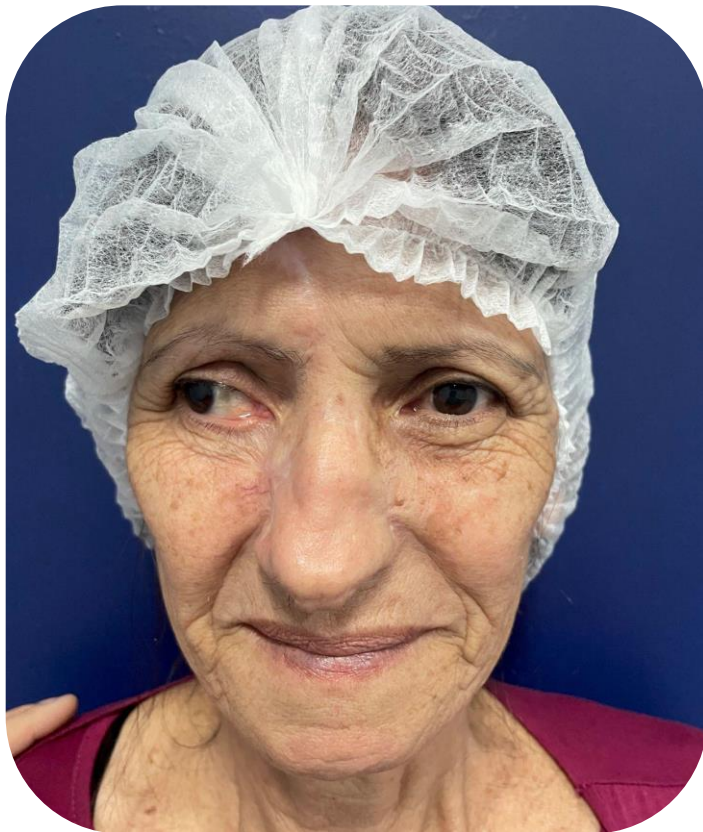

- **ID:** 61 anos
- **HDA:** Ampliação de margem cirúrgica de carcinoma basocelular - região temporal direita.
- **HPP:** Carcinoma mama E; CBCs (múltiplas cicatrizes face); estrabismo divergente olho direito
- **Em uso:** tamoxifeno







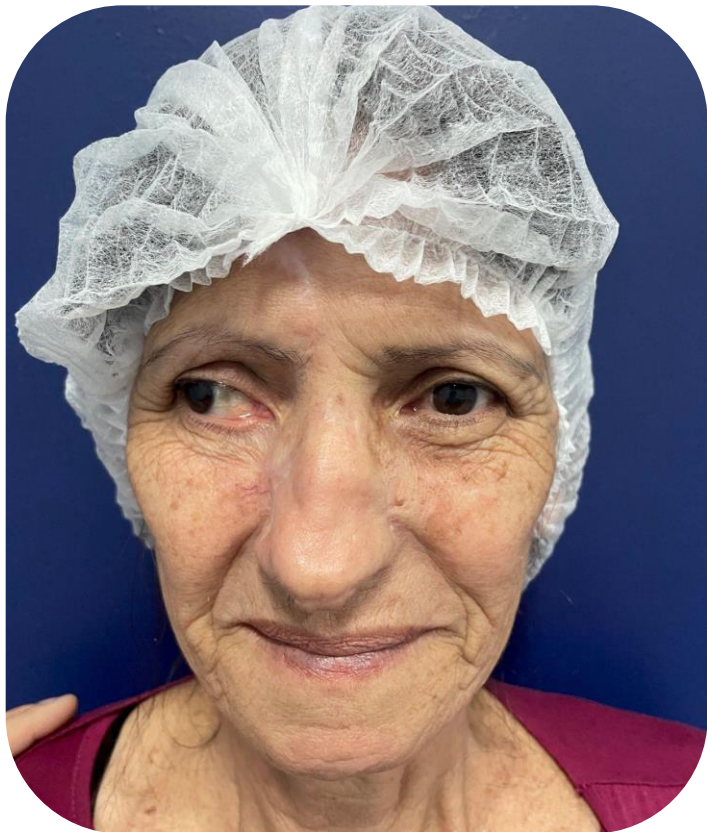

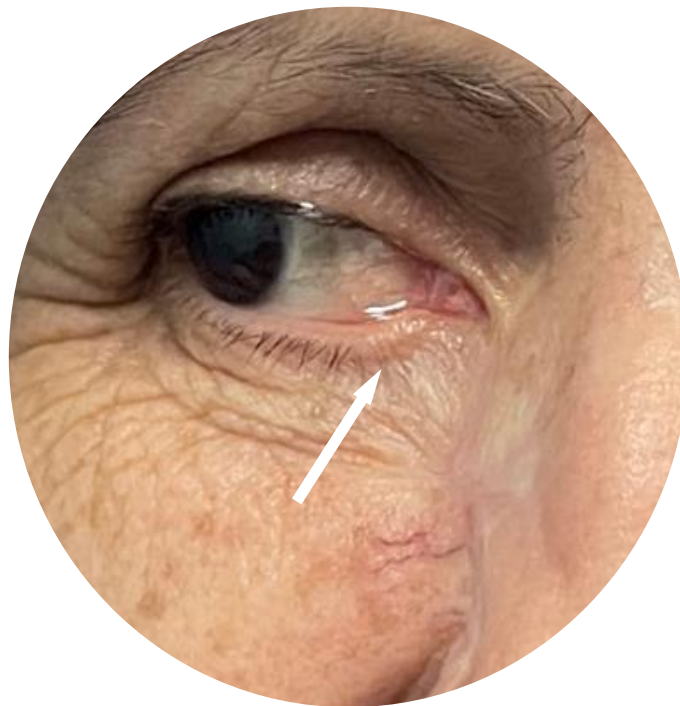

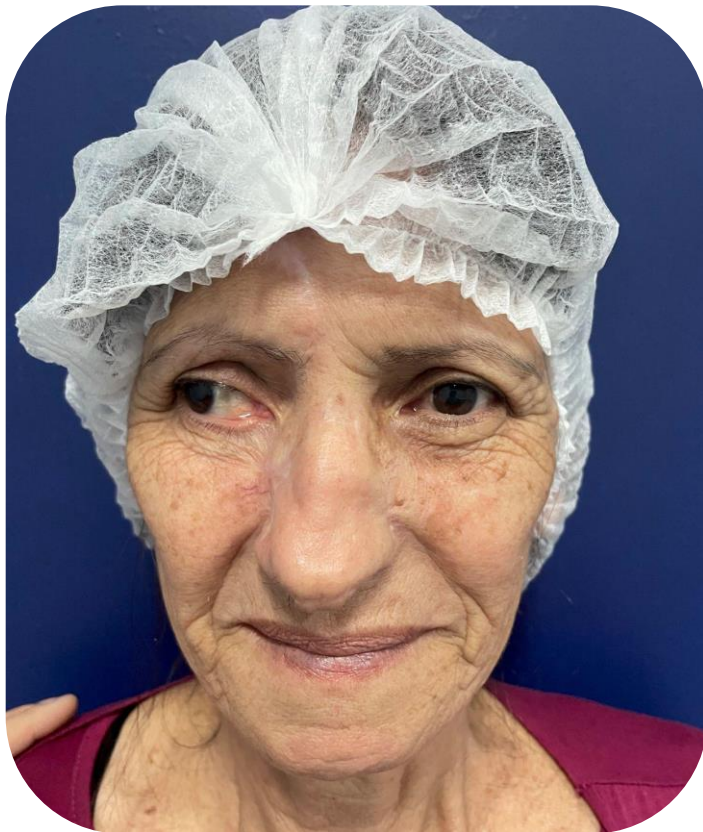

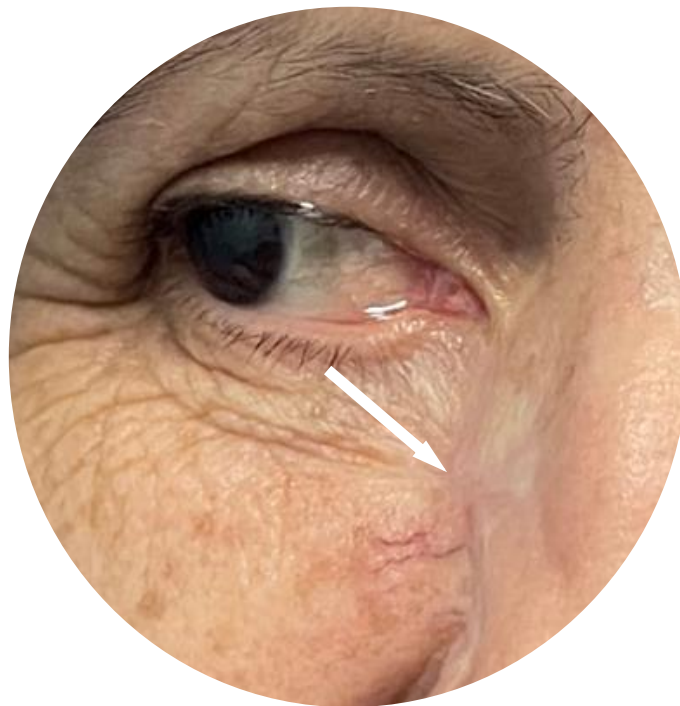

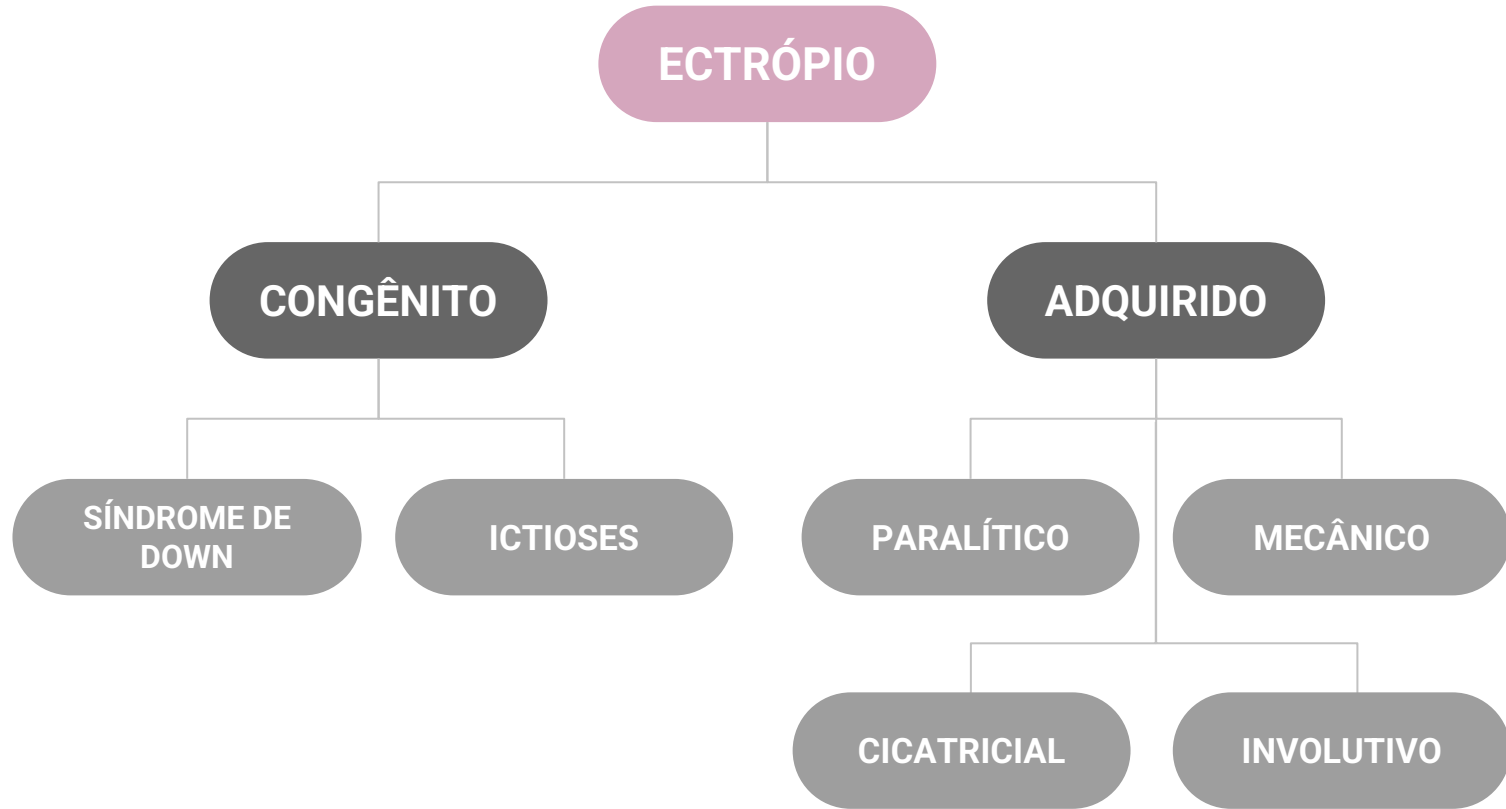

<https://pubmed.ncbi.nlm.nih.gov/32616300/>



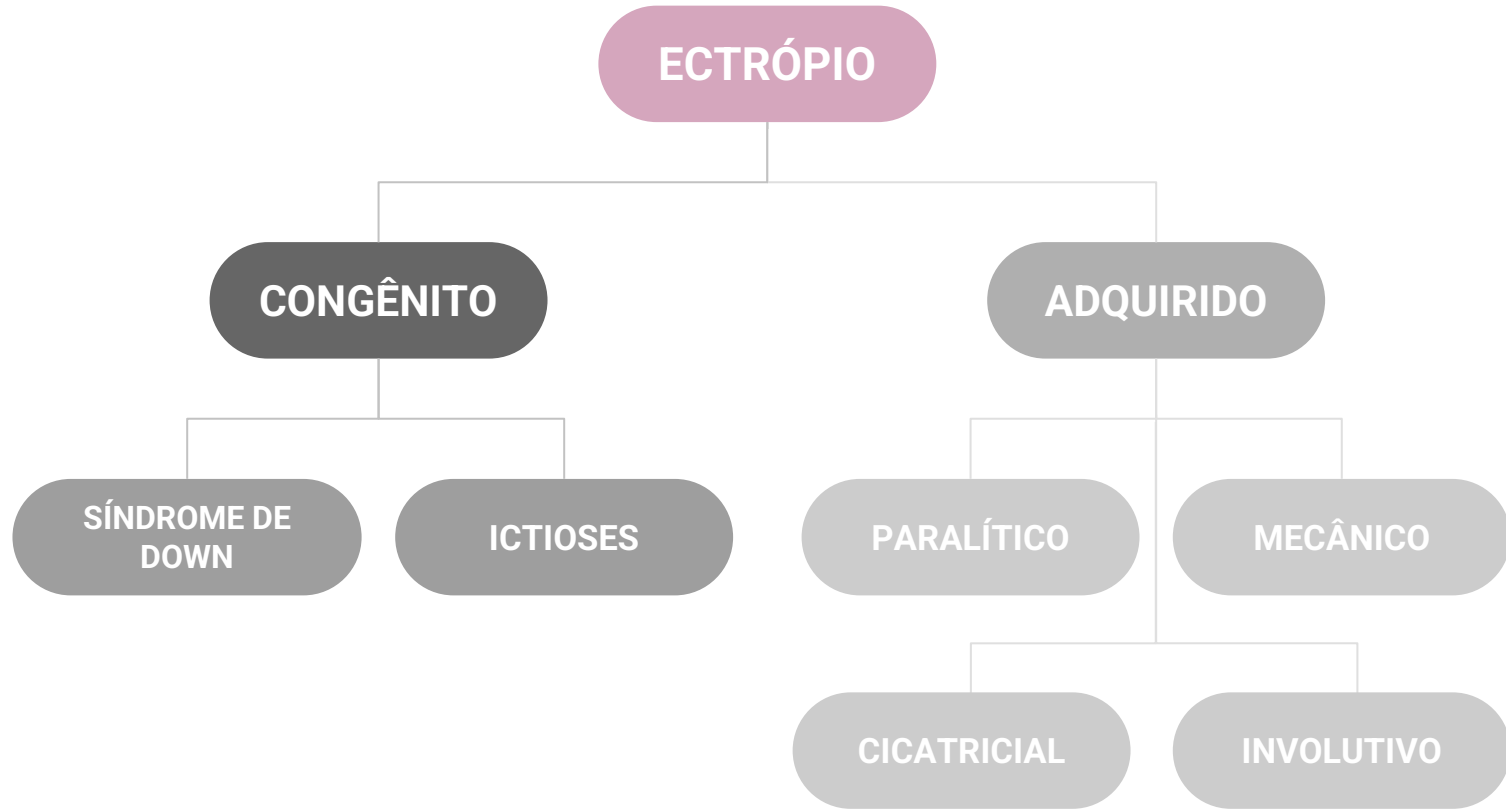

<https://pubmed.ncbi.nlm.nih.gov/32616300/>



ECTRÓPIO

CONGÊNITO

ICTIOSES



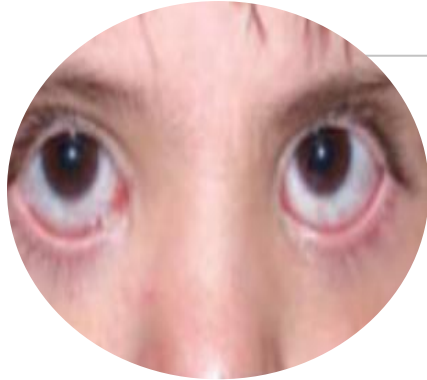

ADQUIRIDO

PARALÍTICO

MECÂNICO

CICATRICAL

INVOLUTIVO

<https://pubmed.ncbi.nlm.nih.gov/32616300/>



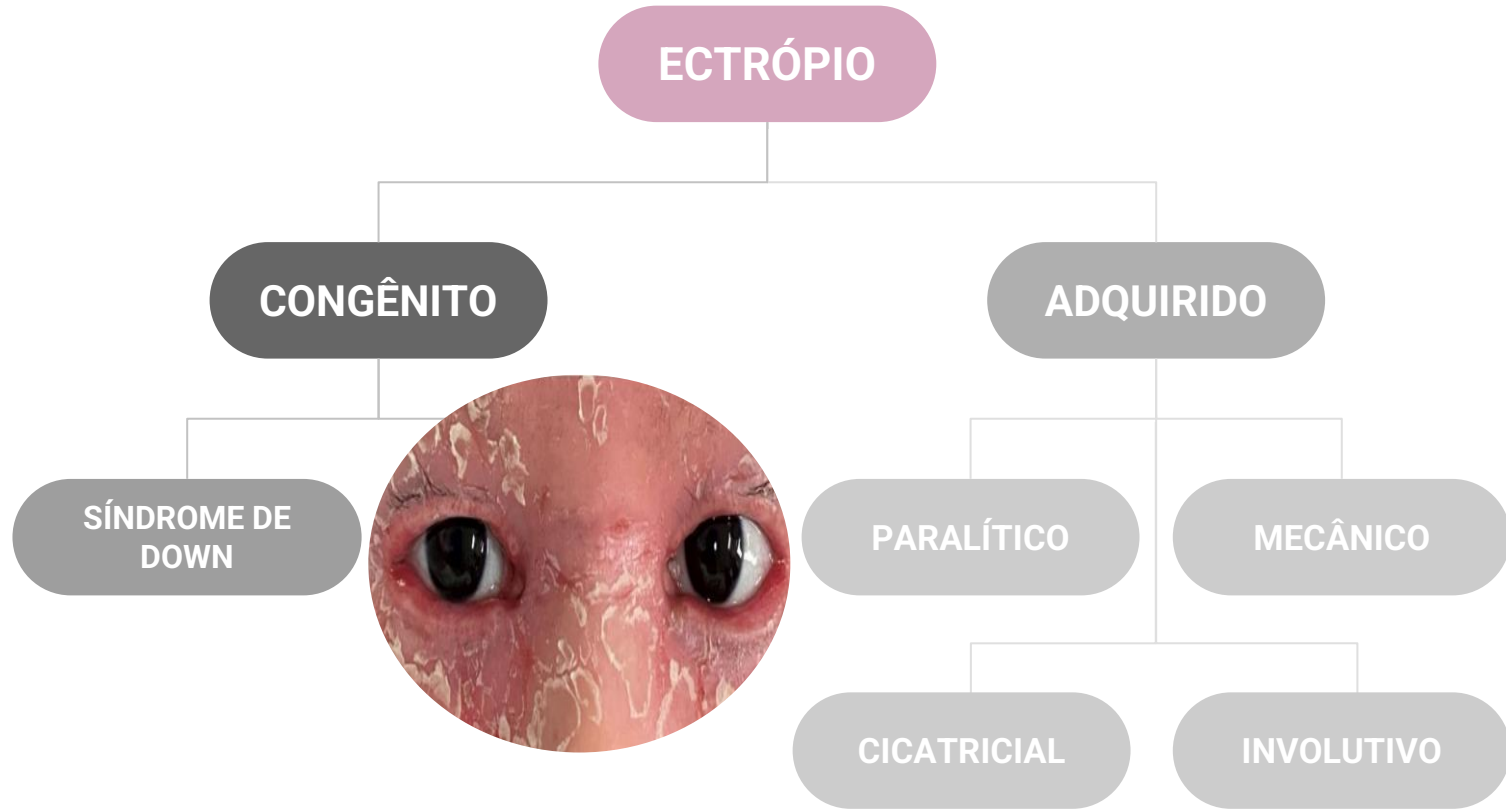

<https://pubmed.ncbi.nlm.nih.gov/32616300/>



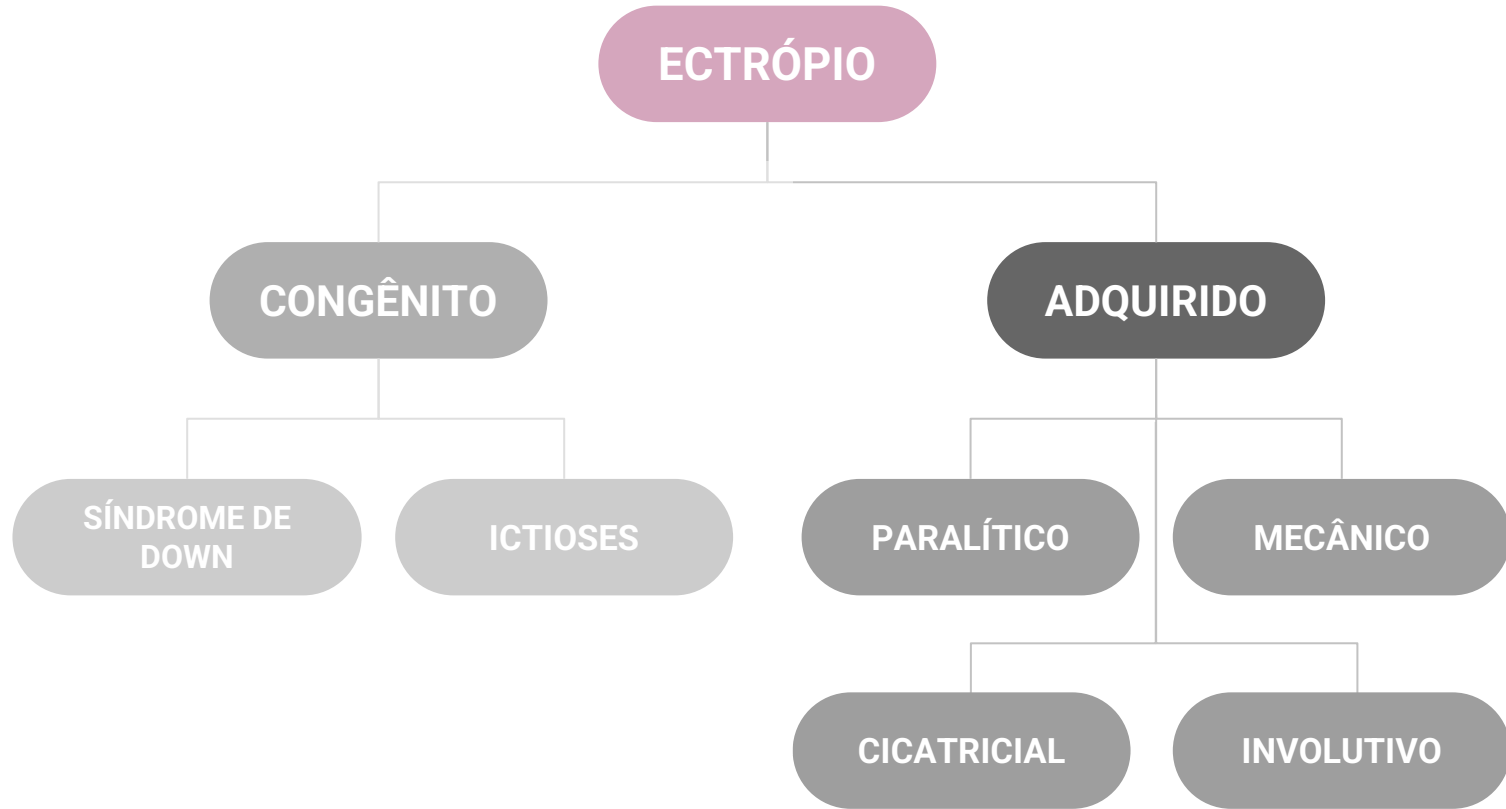

<https://pubmed.ncbi.nlm.nih.gov/32616300/>



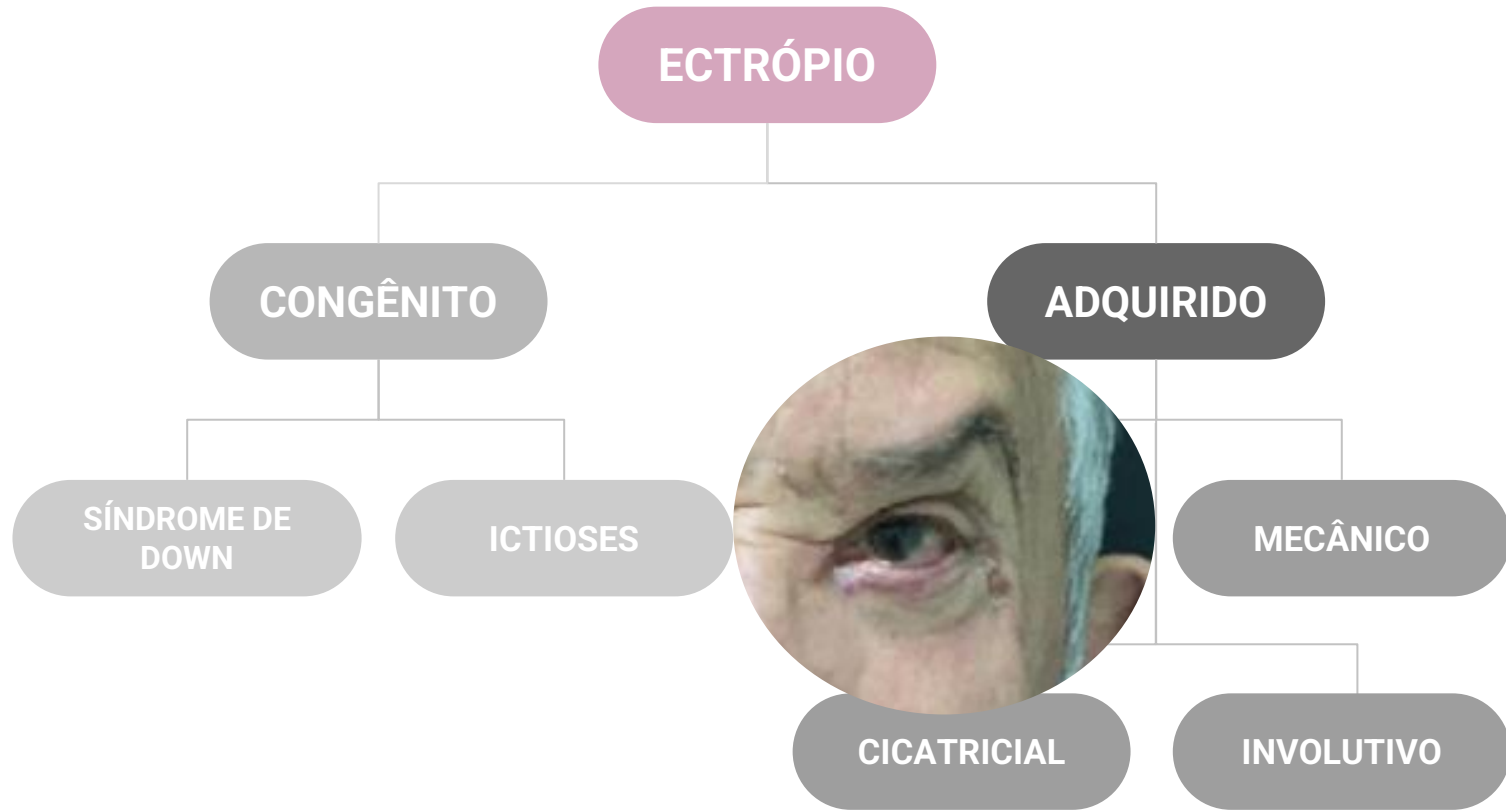

<https://pubmed.ncbi.nlm.nih.gov/32616300/>



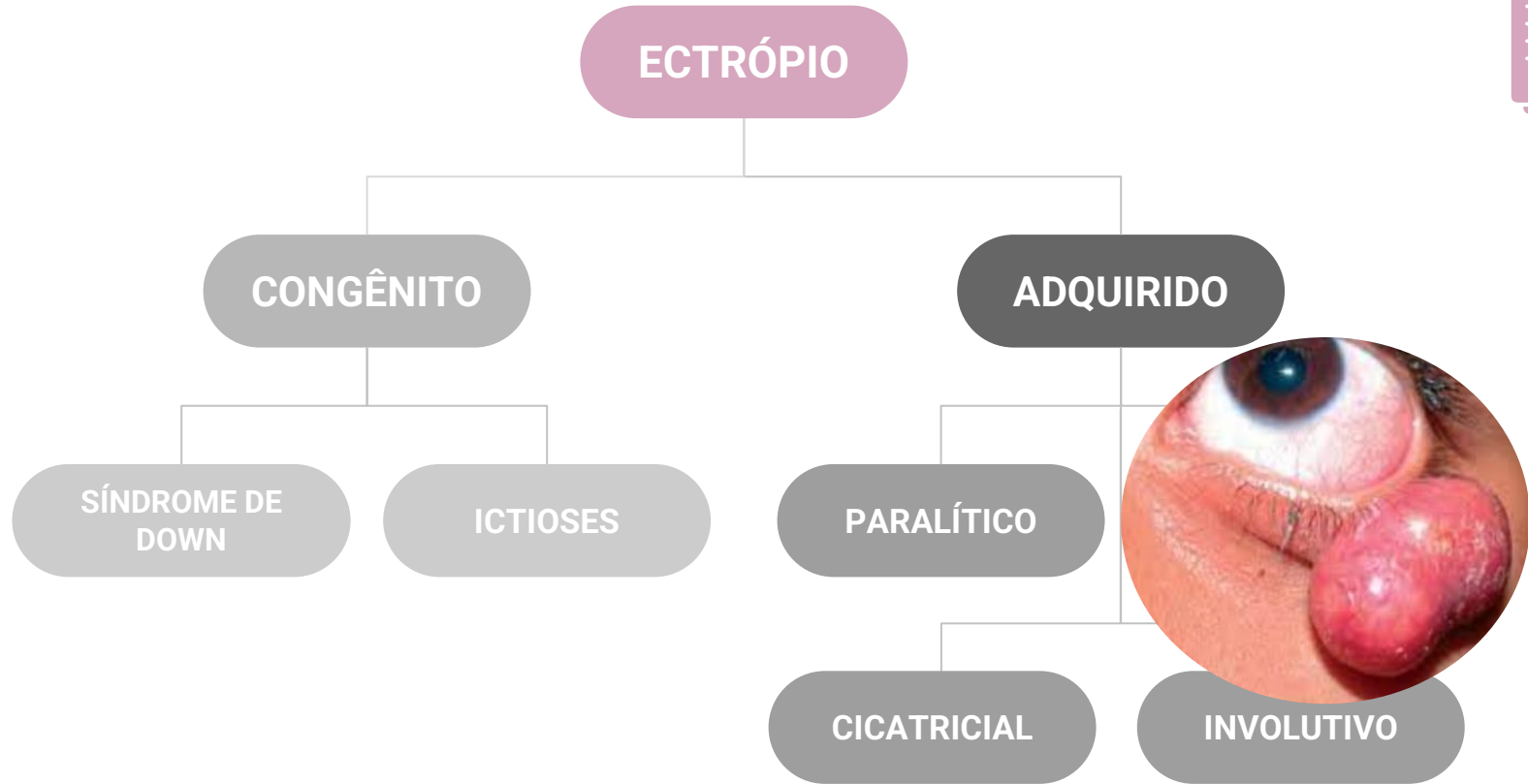

<https://pubmed.ncbi.nlm.nih.gov/32616300/>

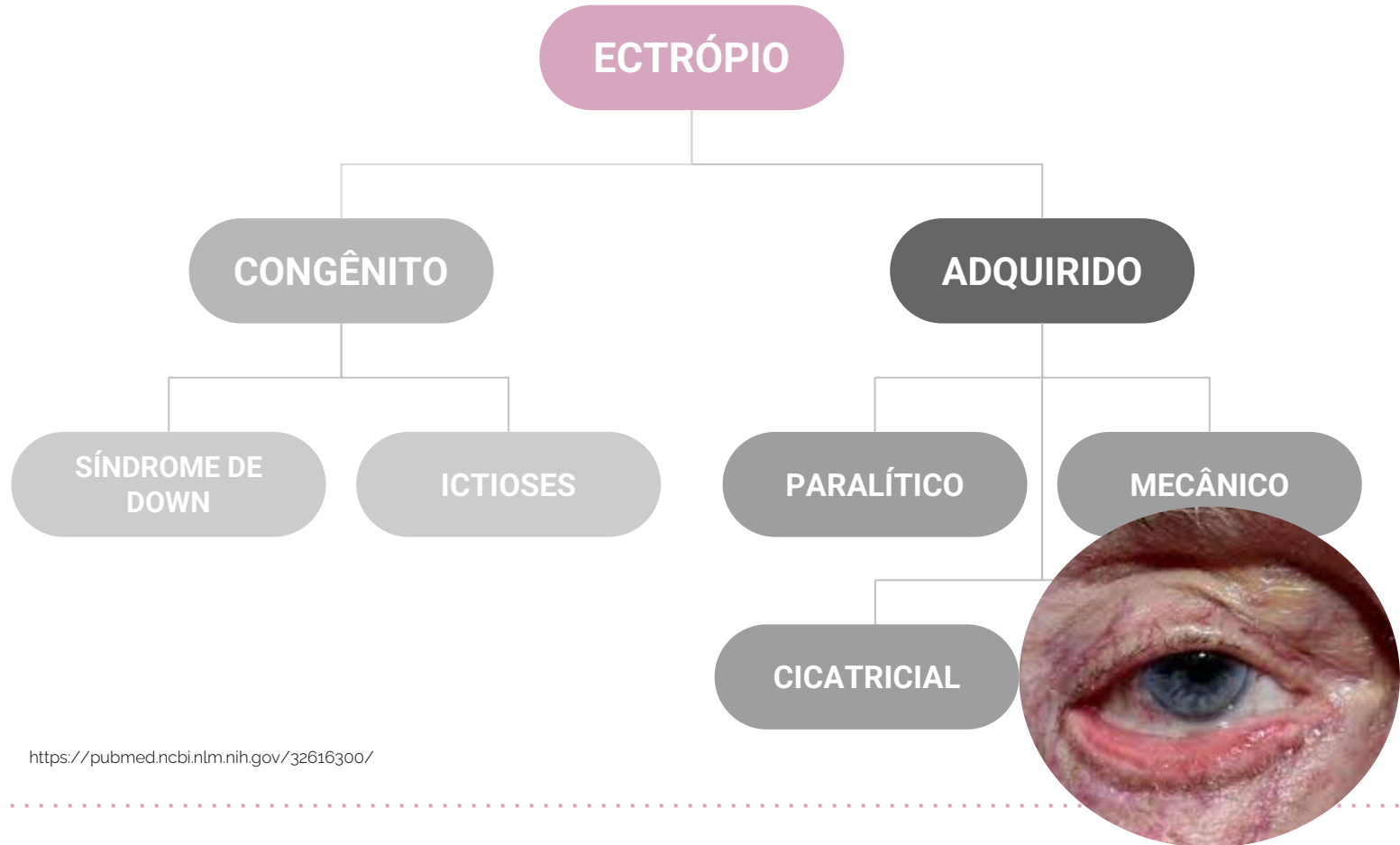

<https://pubmed.ncbi.nlm.nih.gov/32616300/>



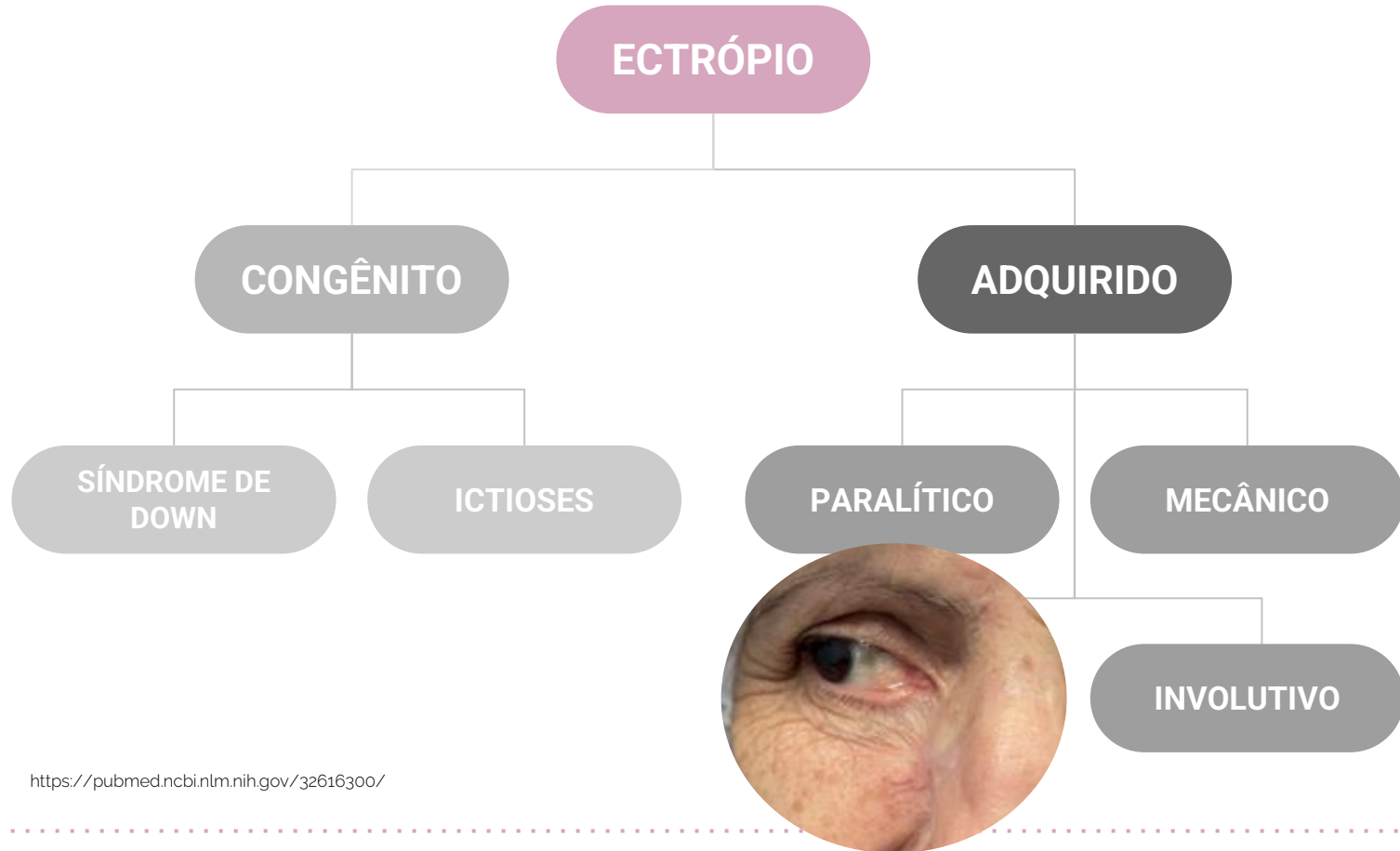

<https://pubmed.ncbi.nlm.nih.gov/32616300/>

Como evitar ECTRÓPIO CICATRICAL?

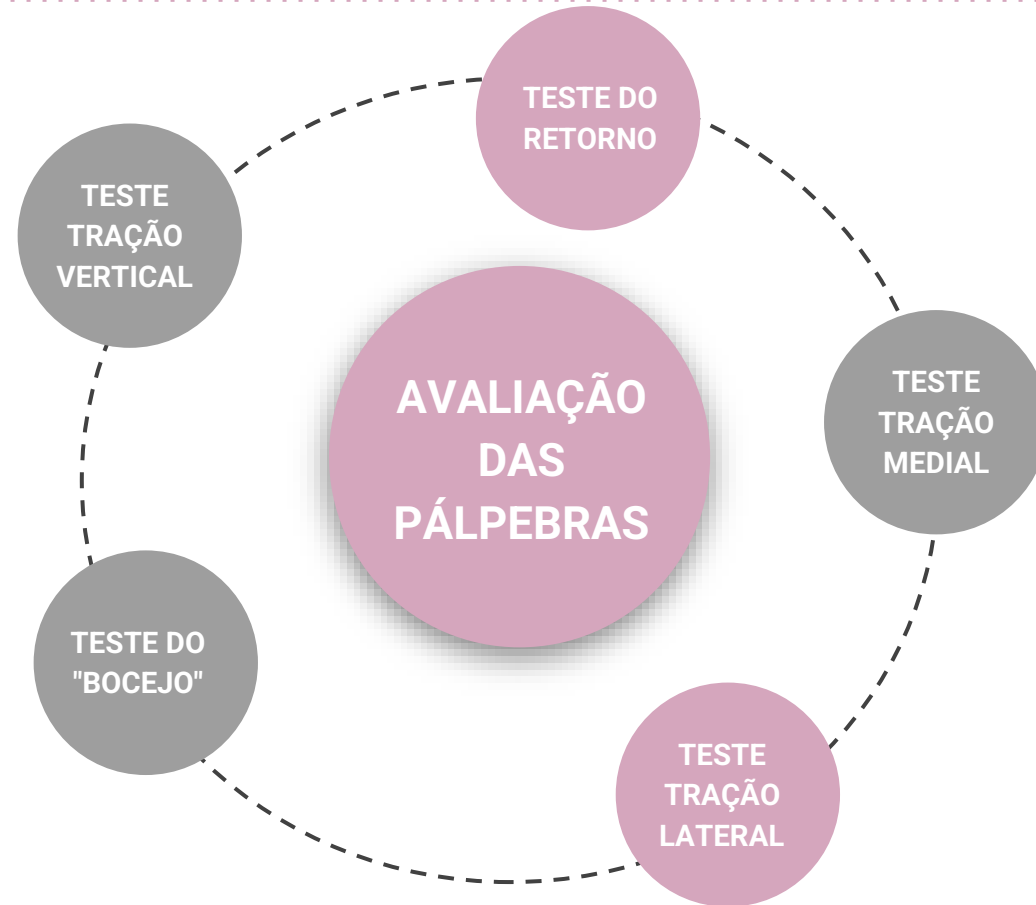

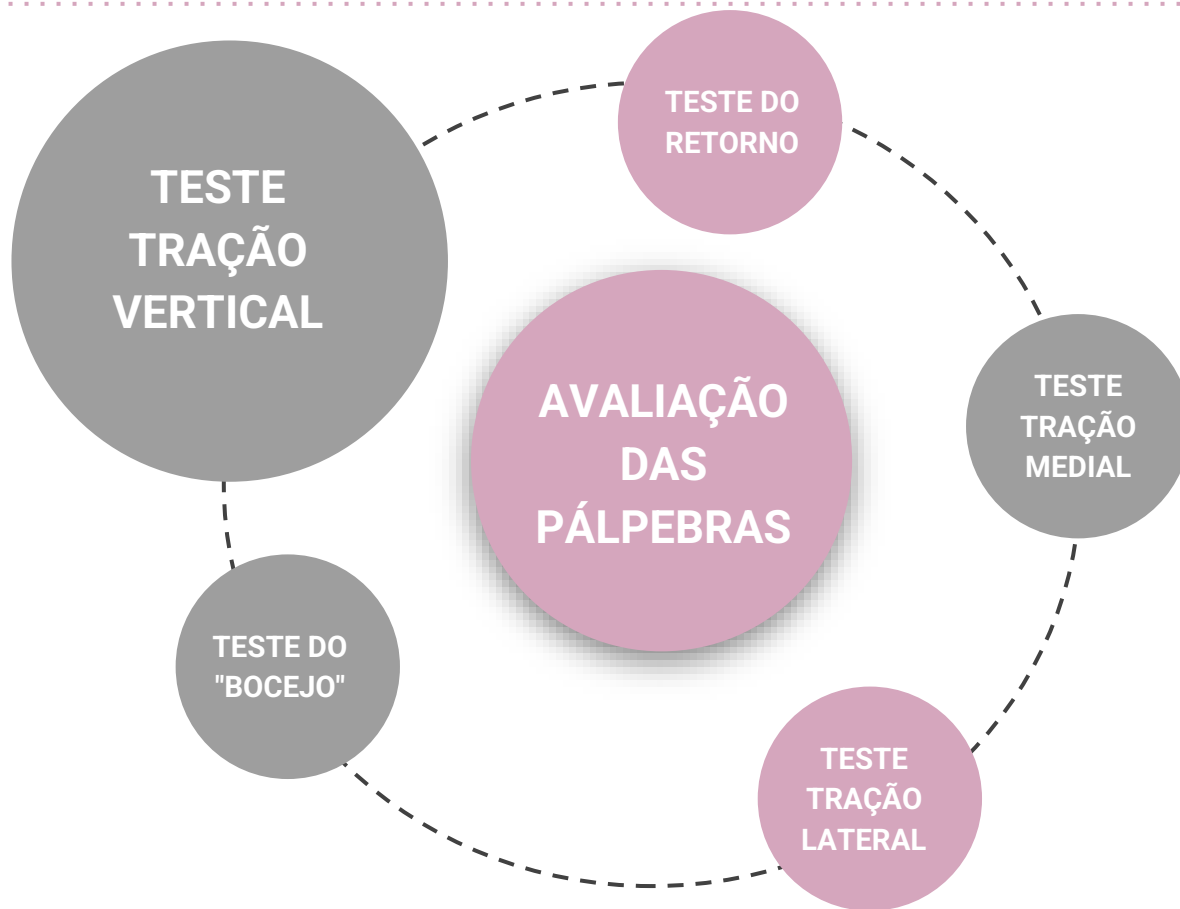

TESTE
TRAÇÃO
VERTICAL

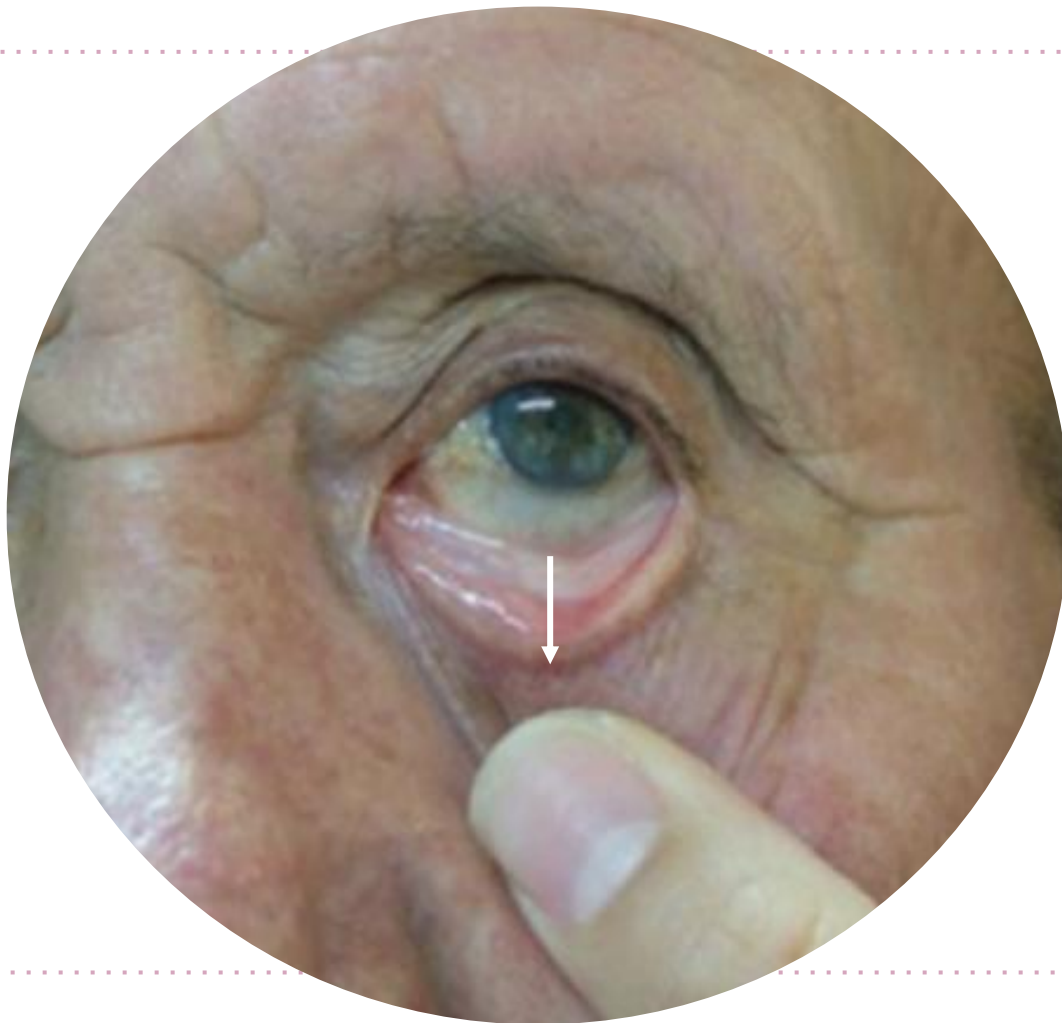

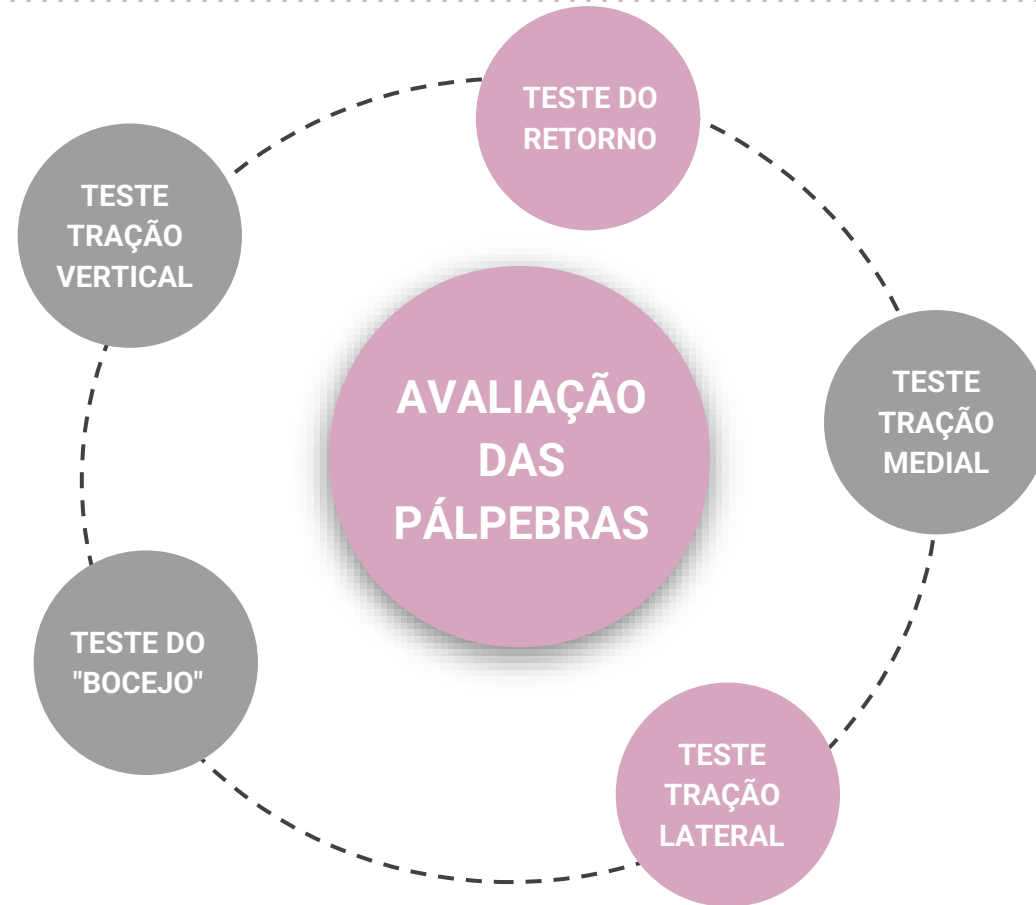

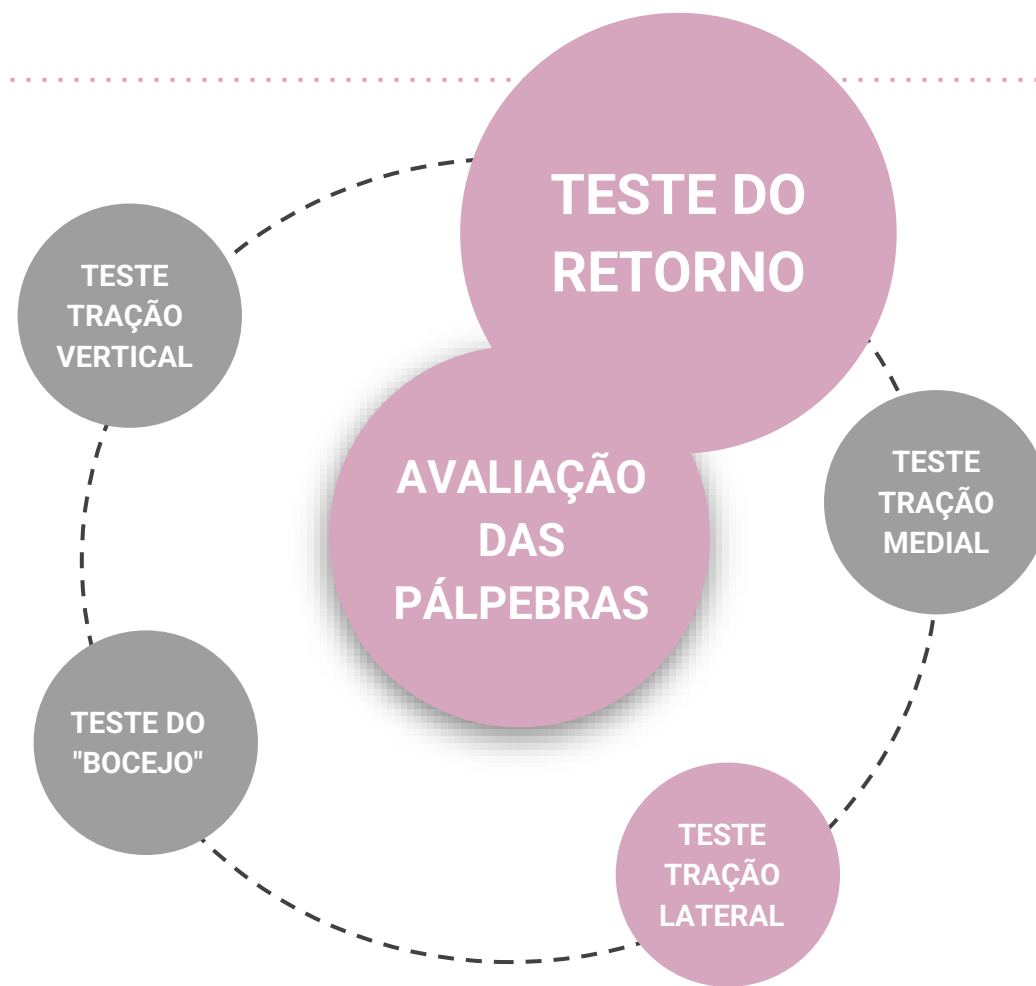

TESTE DO
RETORNO

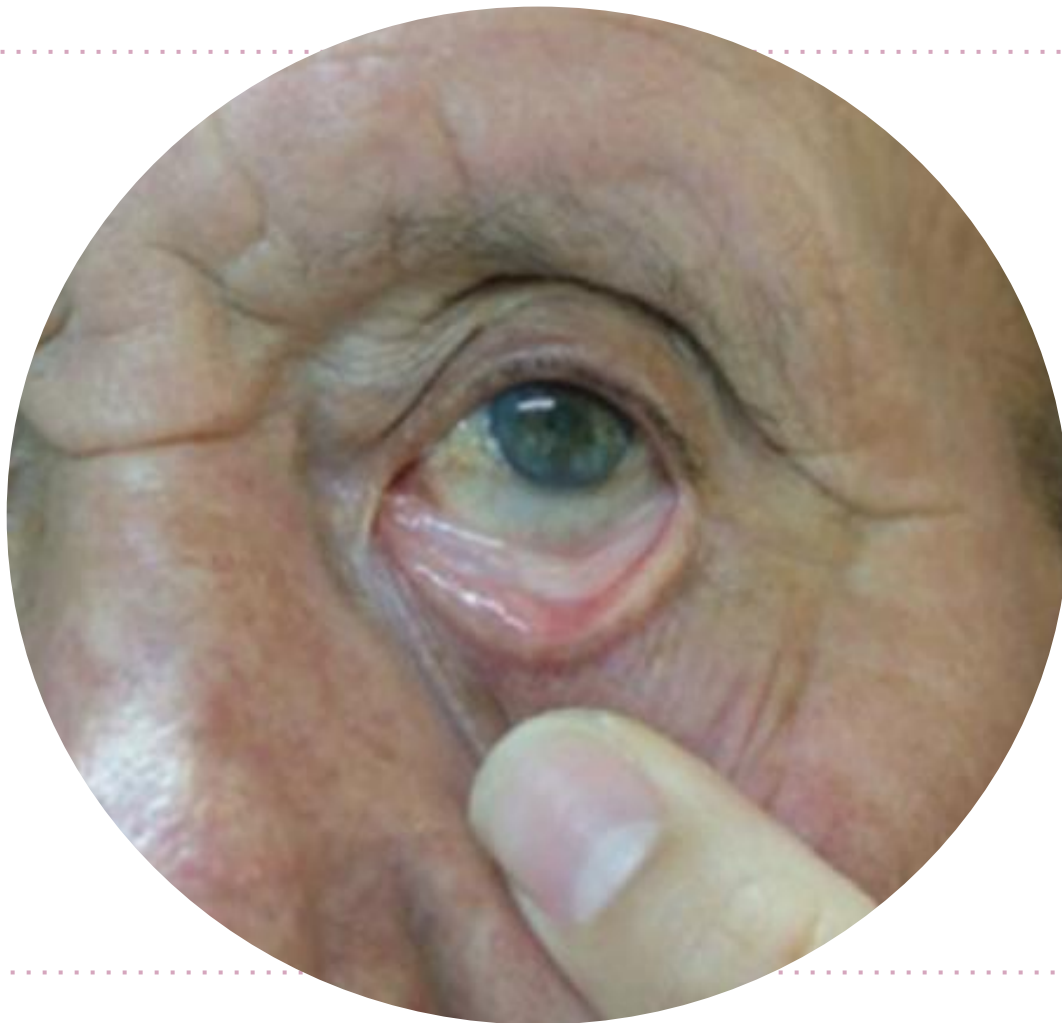

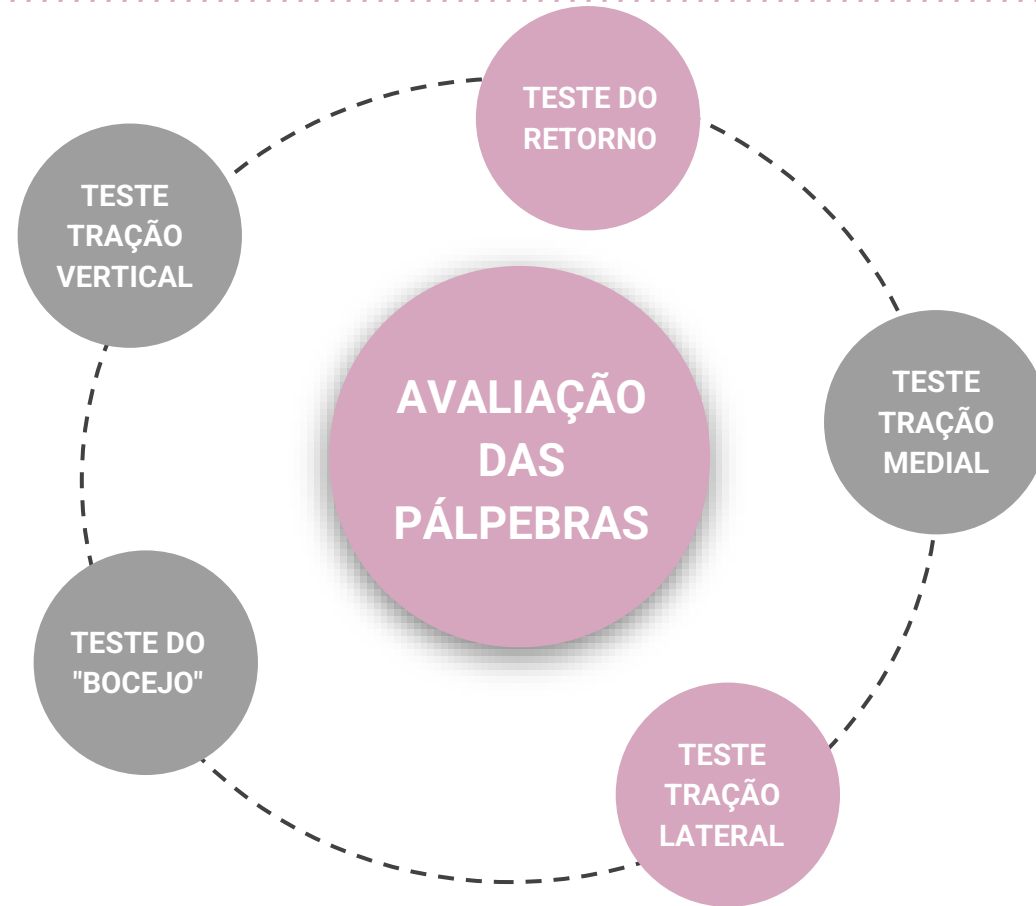

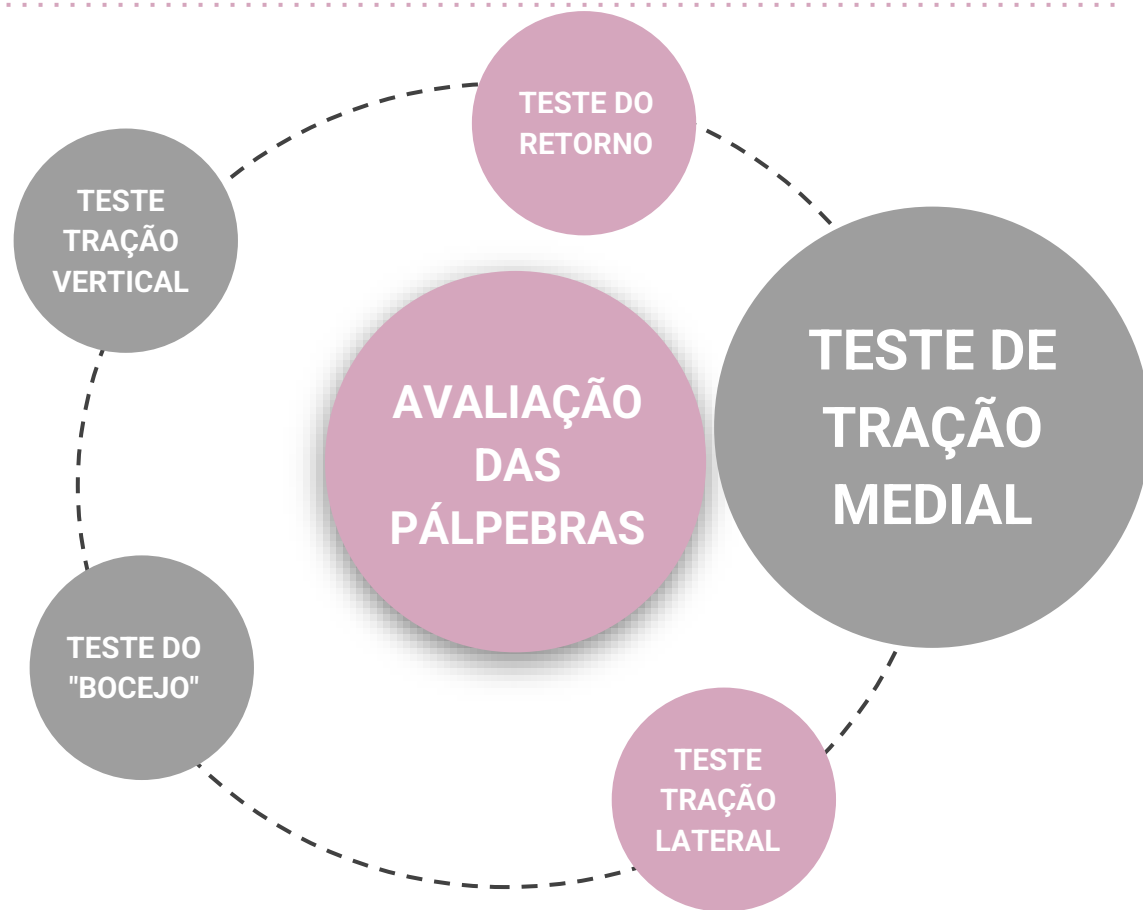

TESTE DE
TRAÇÃO
MEDIAL

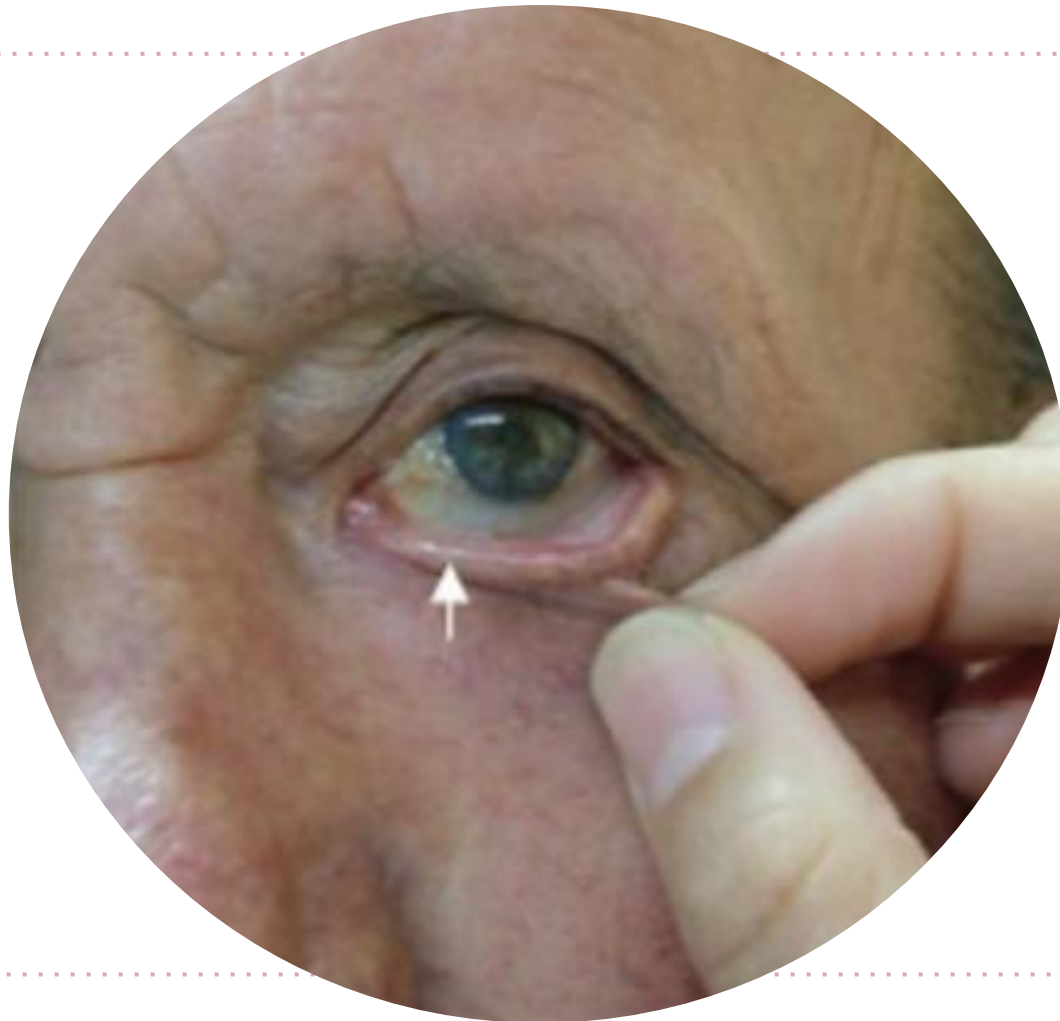

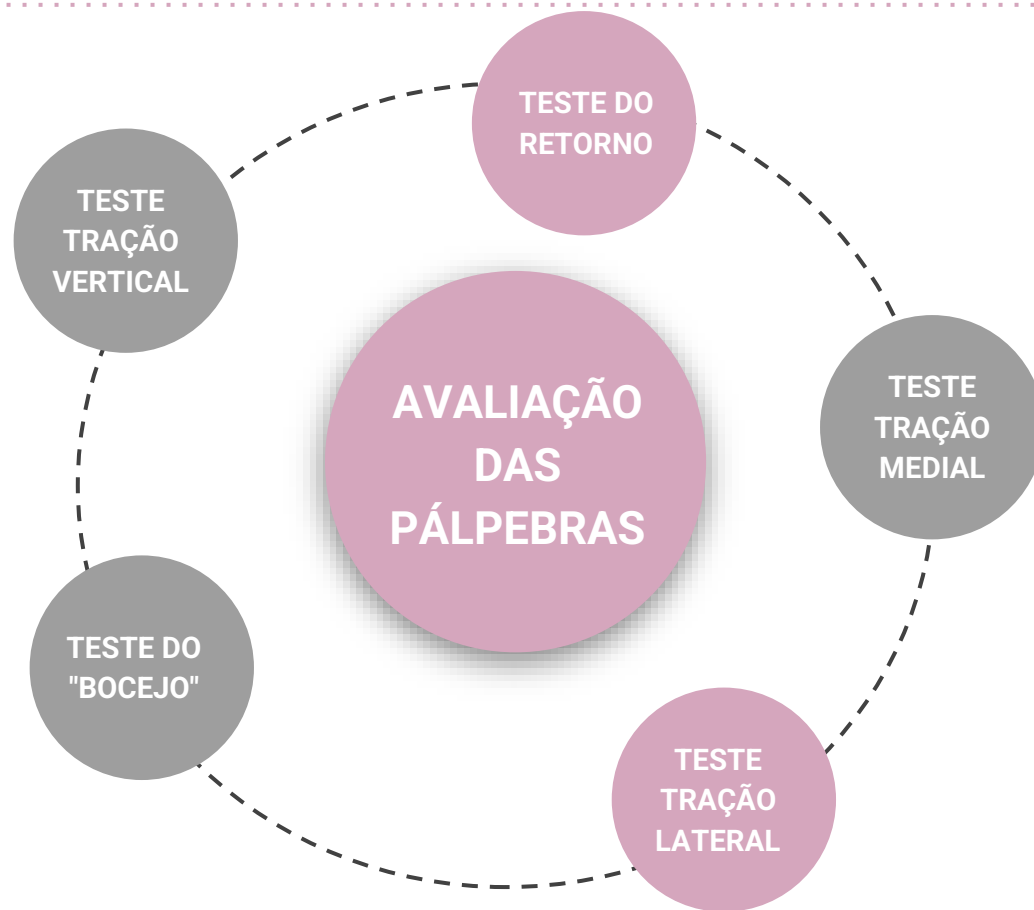

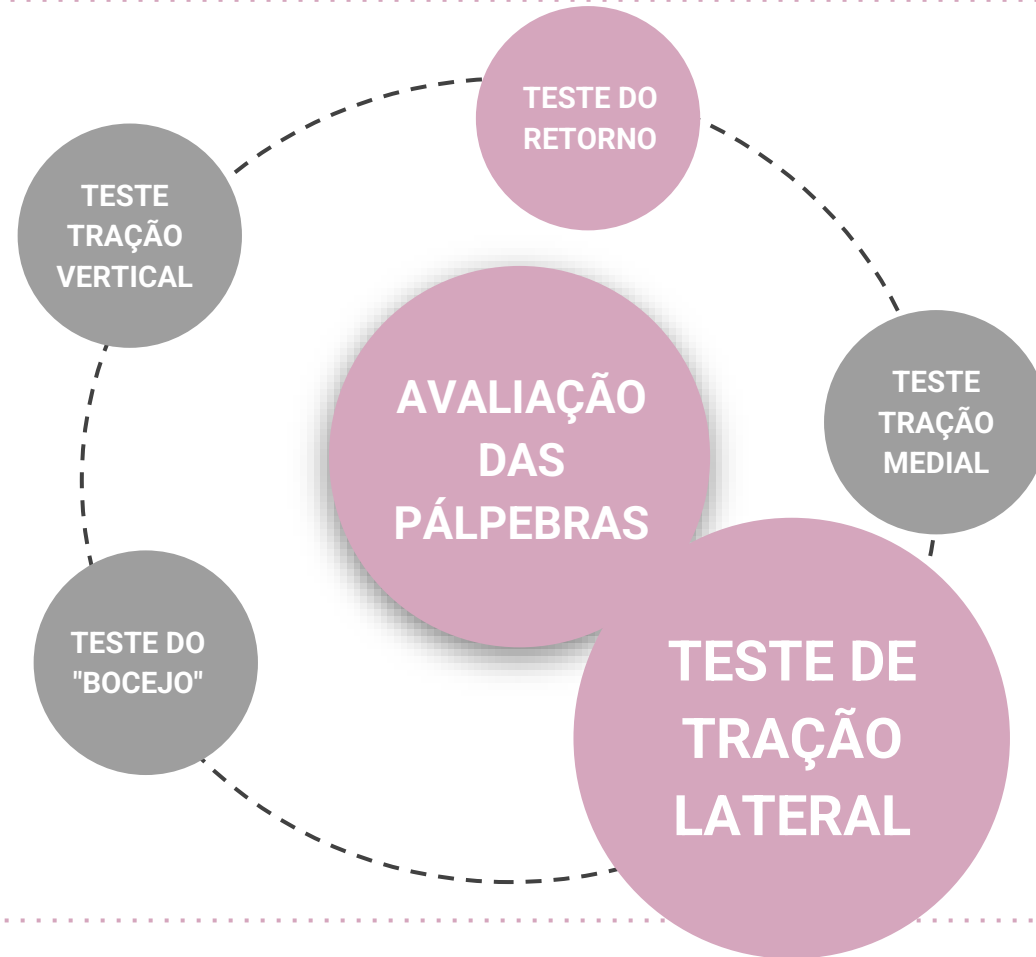

TESTE DE
TRAÇÃO
LATERAL







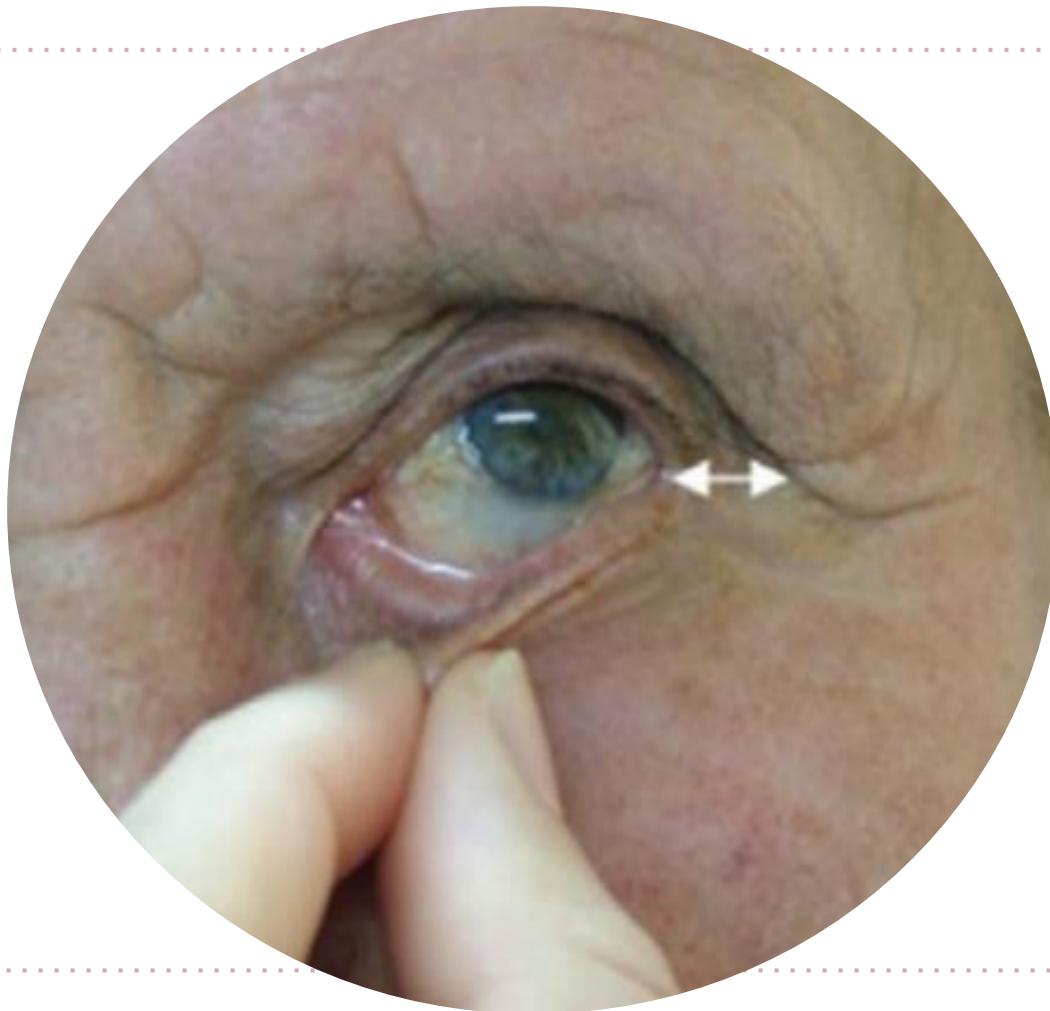

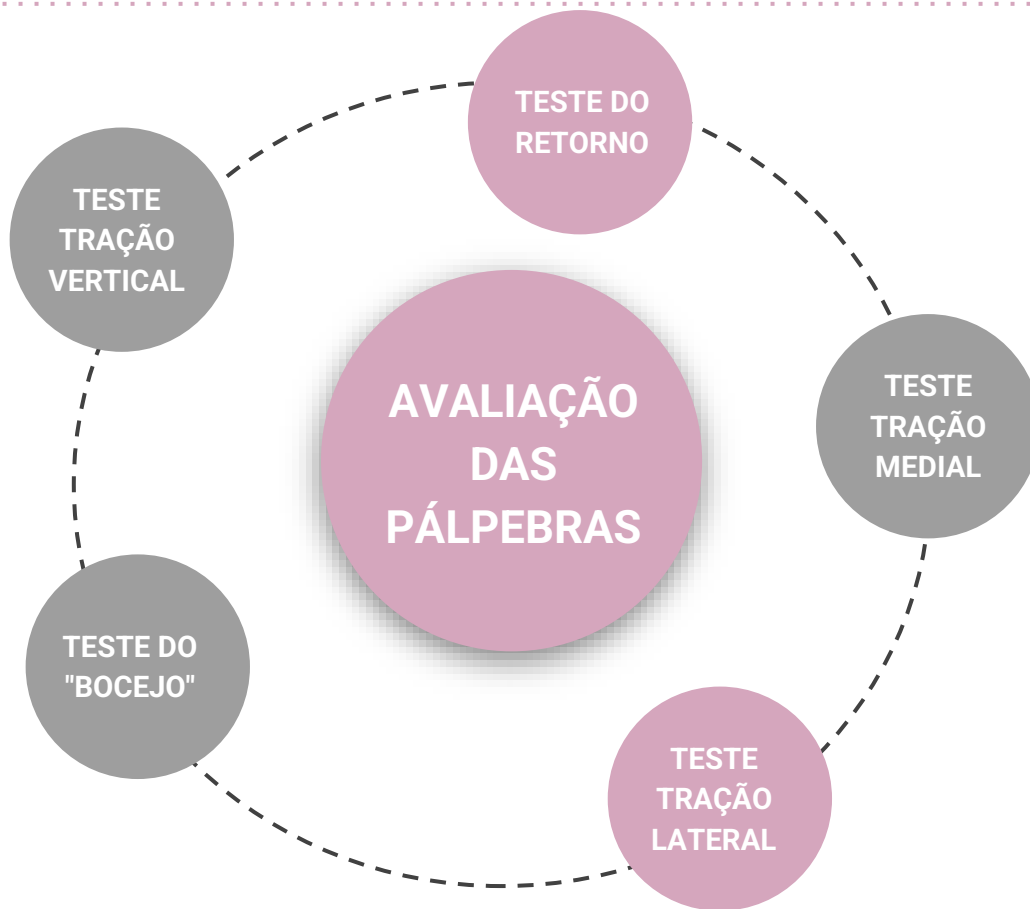

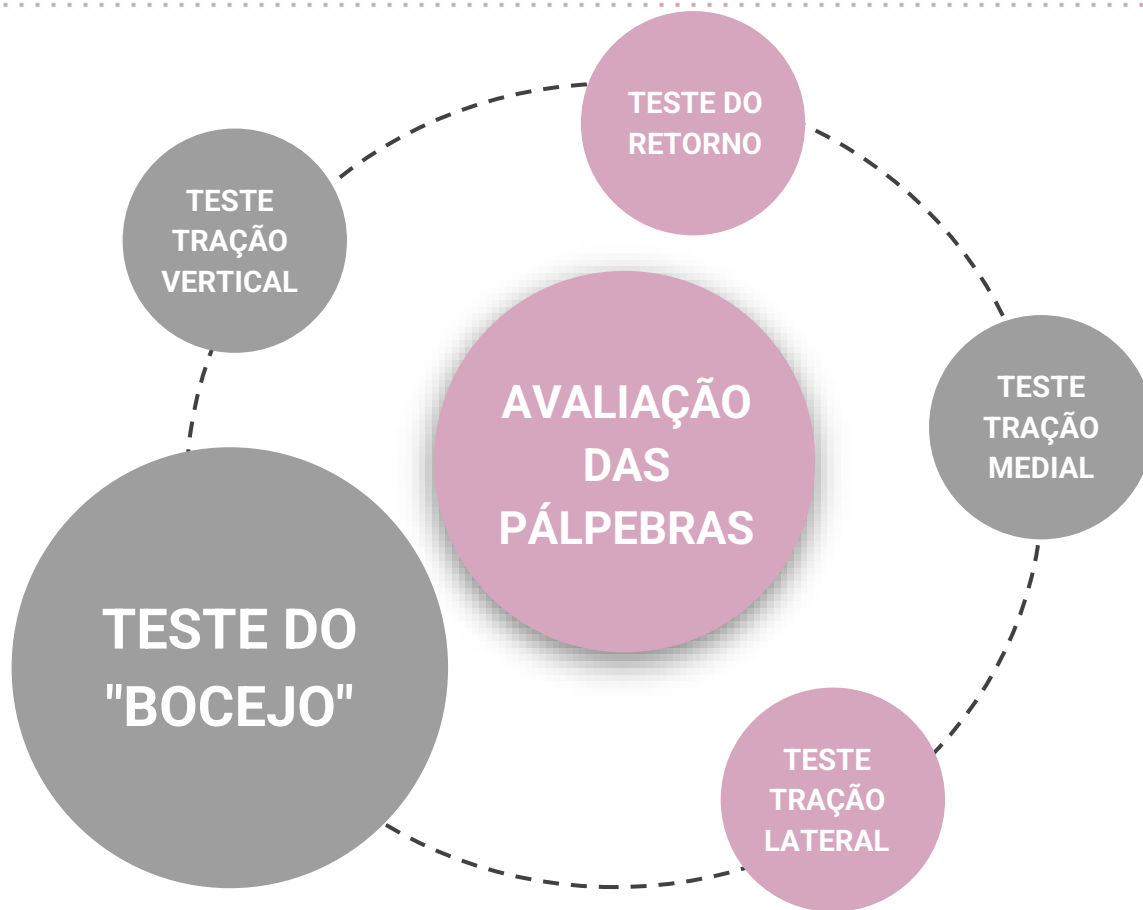

TESTE DO
"BOCEJO"



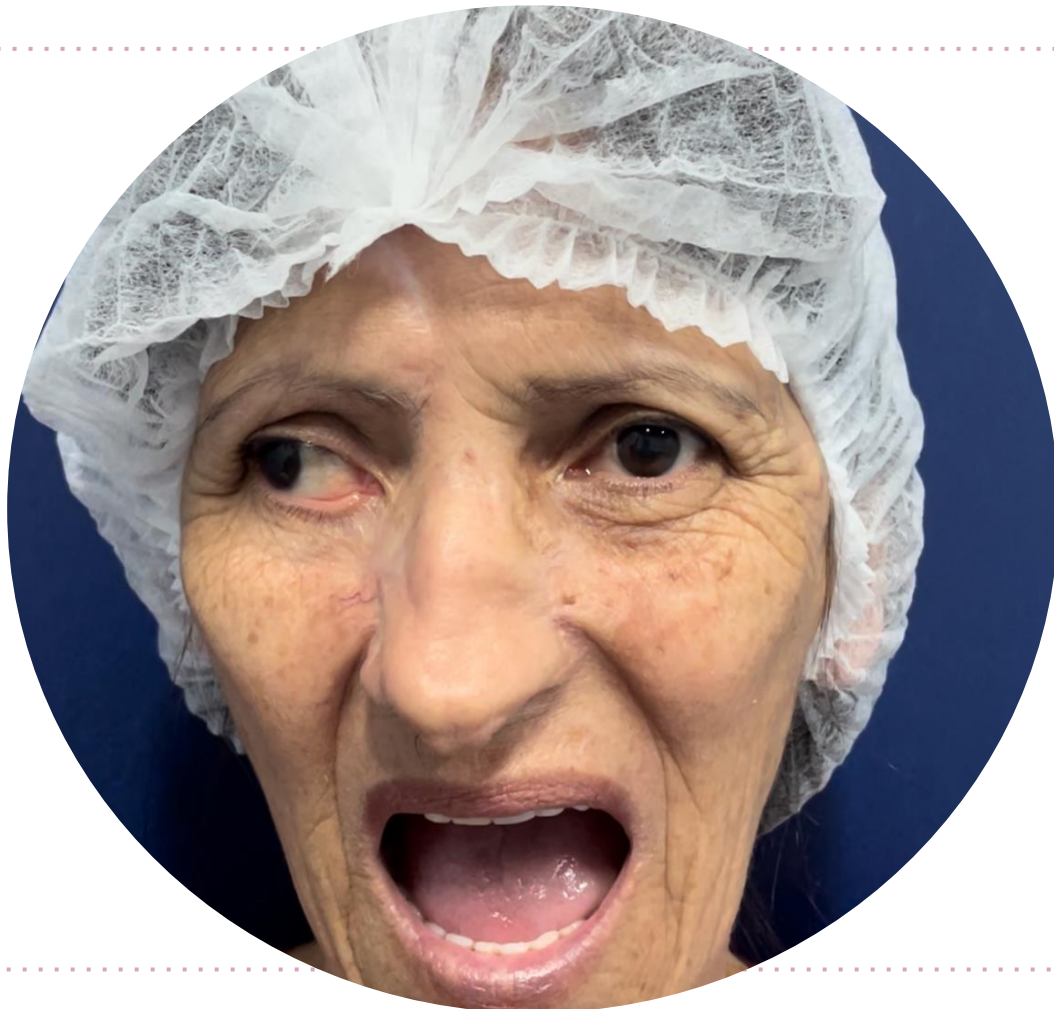

Teste do "bocejo"



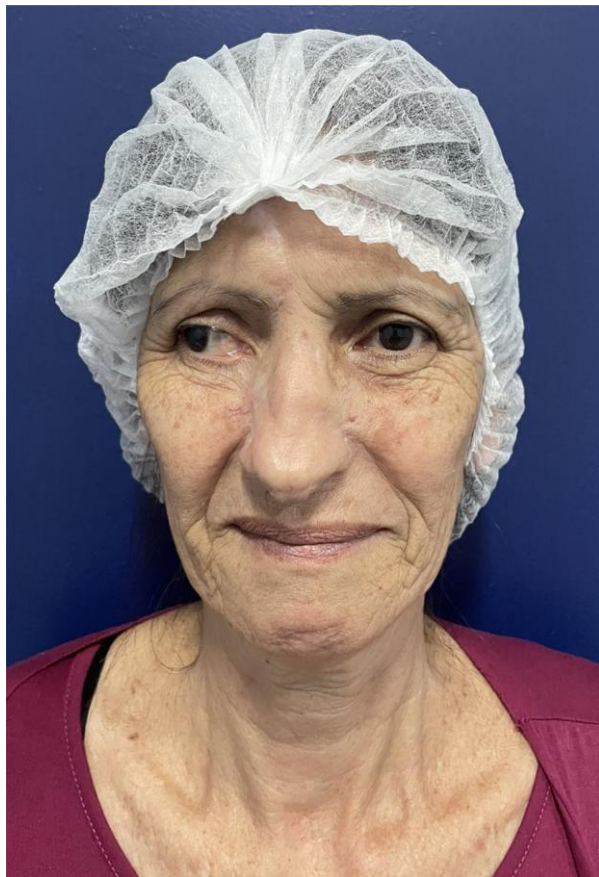

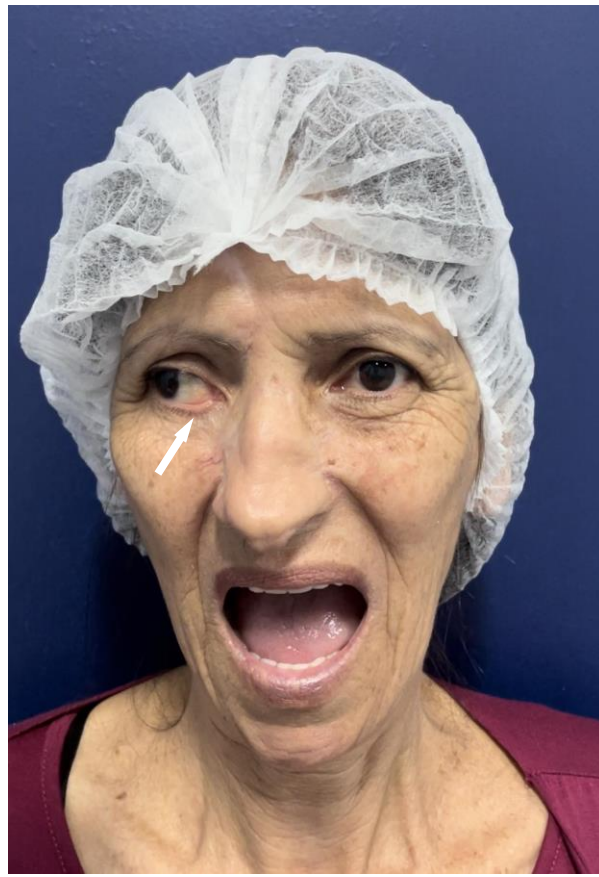

Teste do "bocejo"

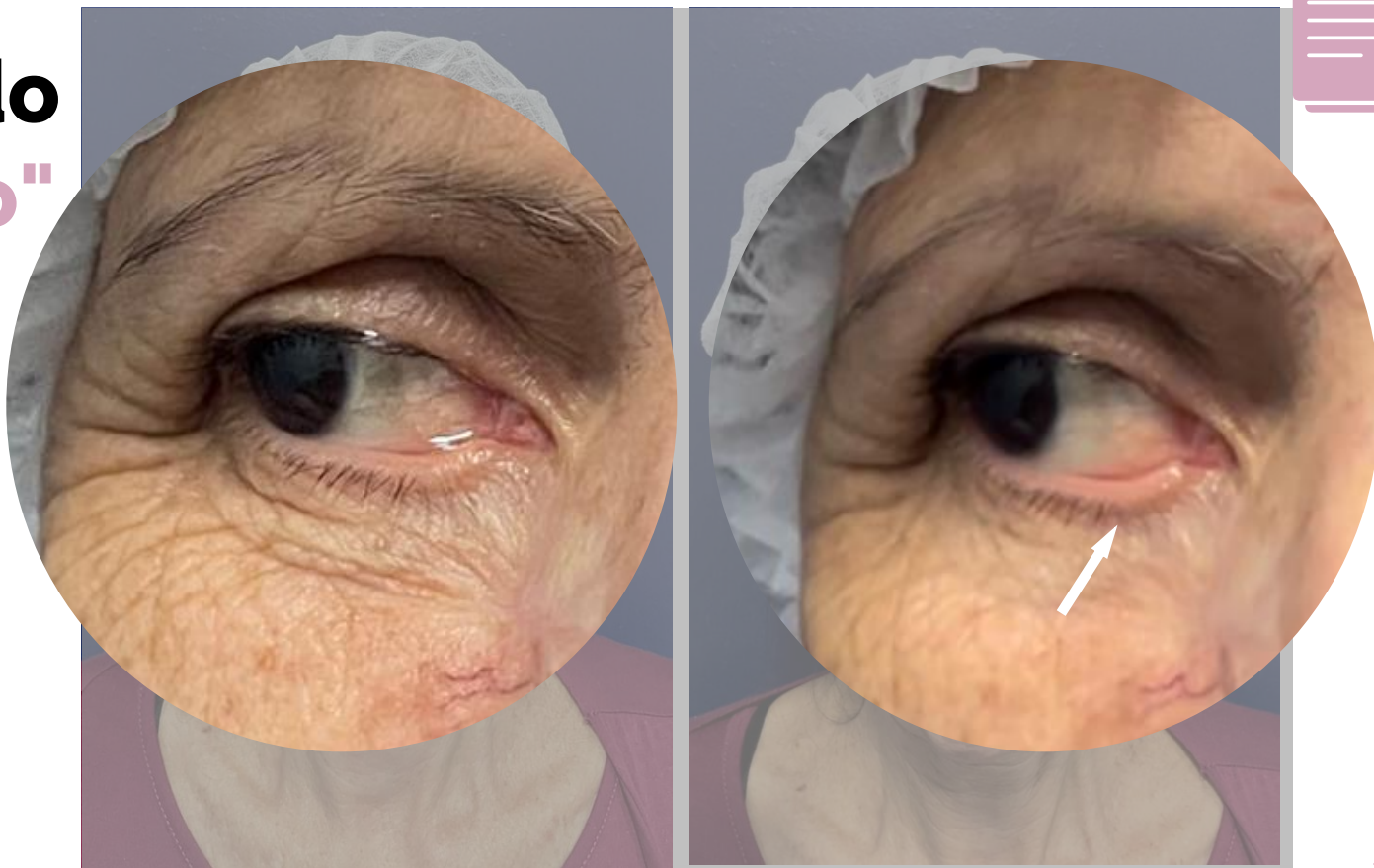

Como tratamos o ECTRÓPIO CICATRICIAL?





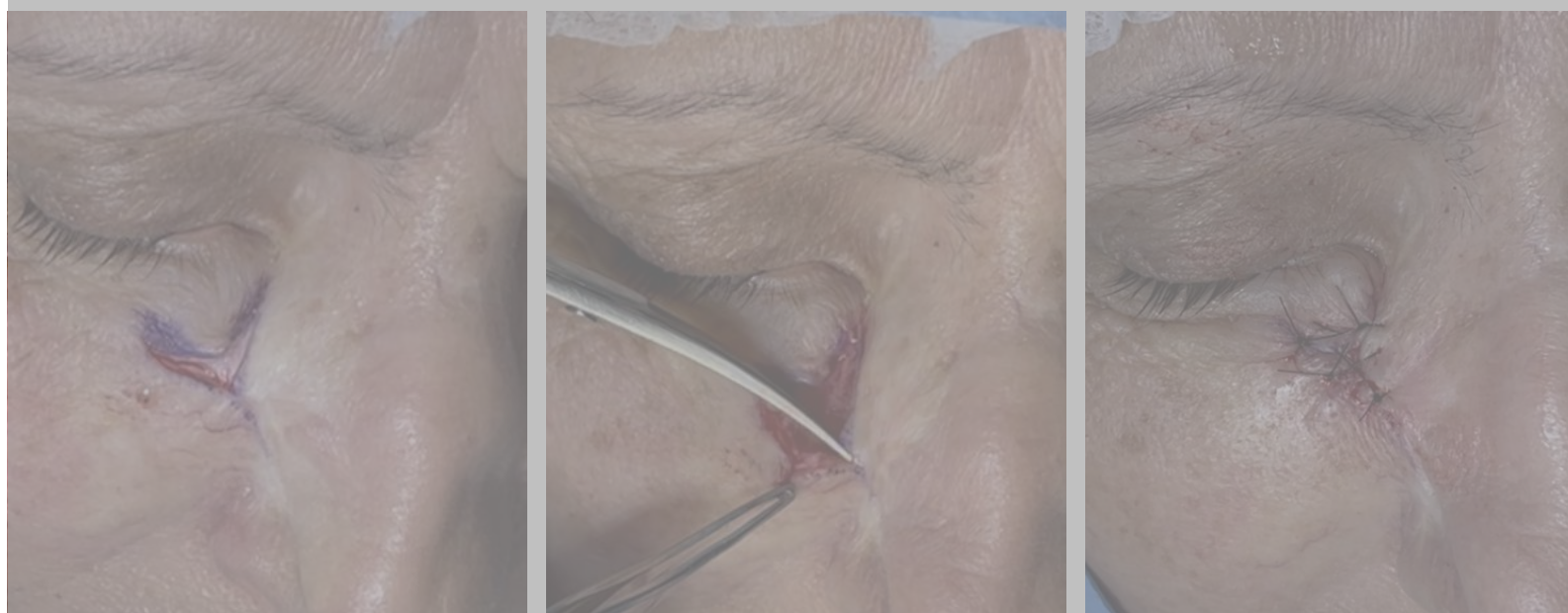

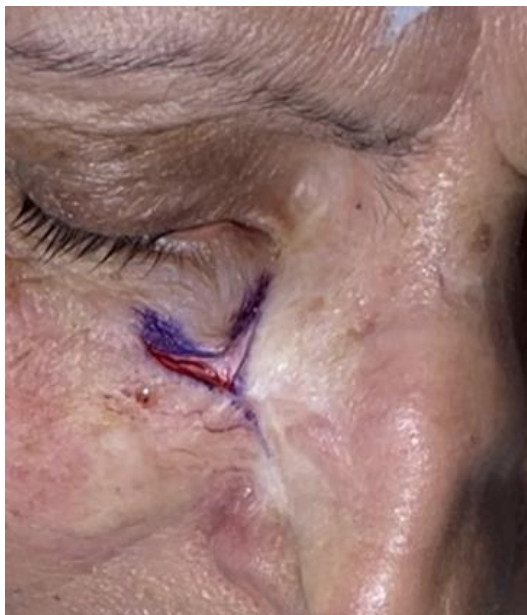

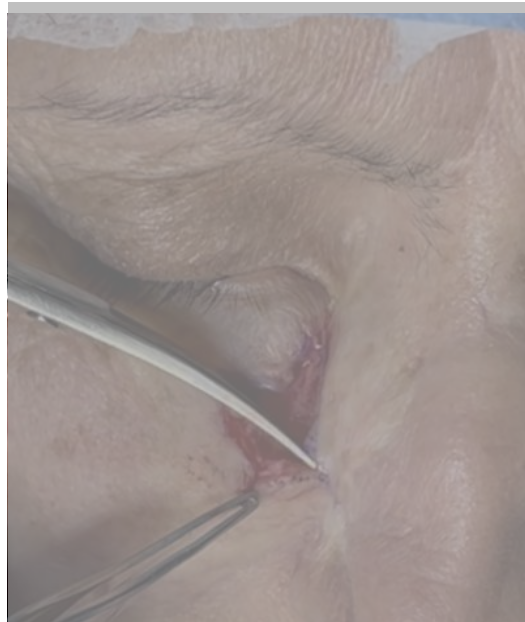

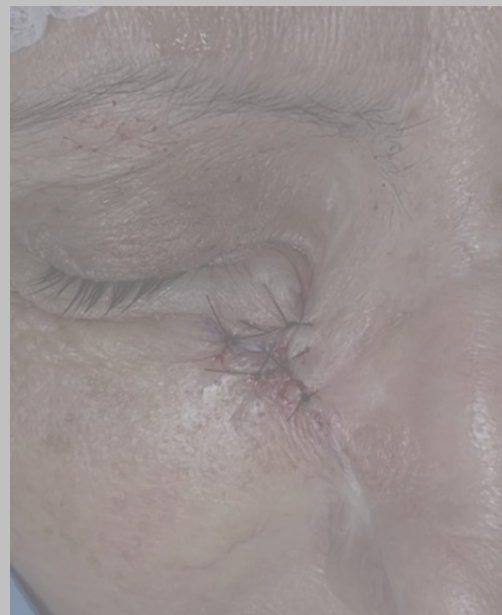

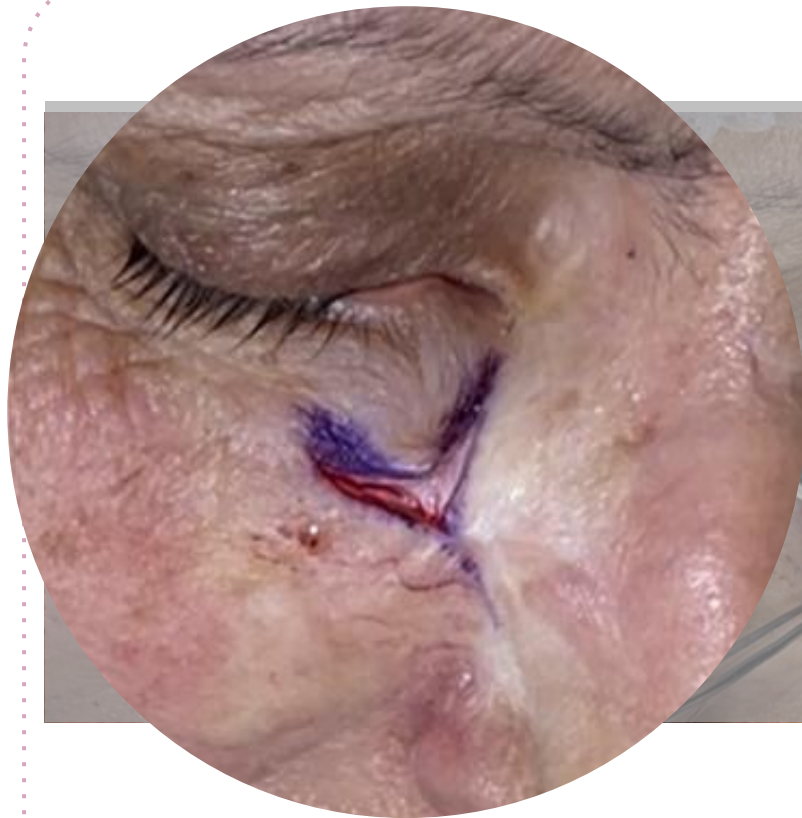

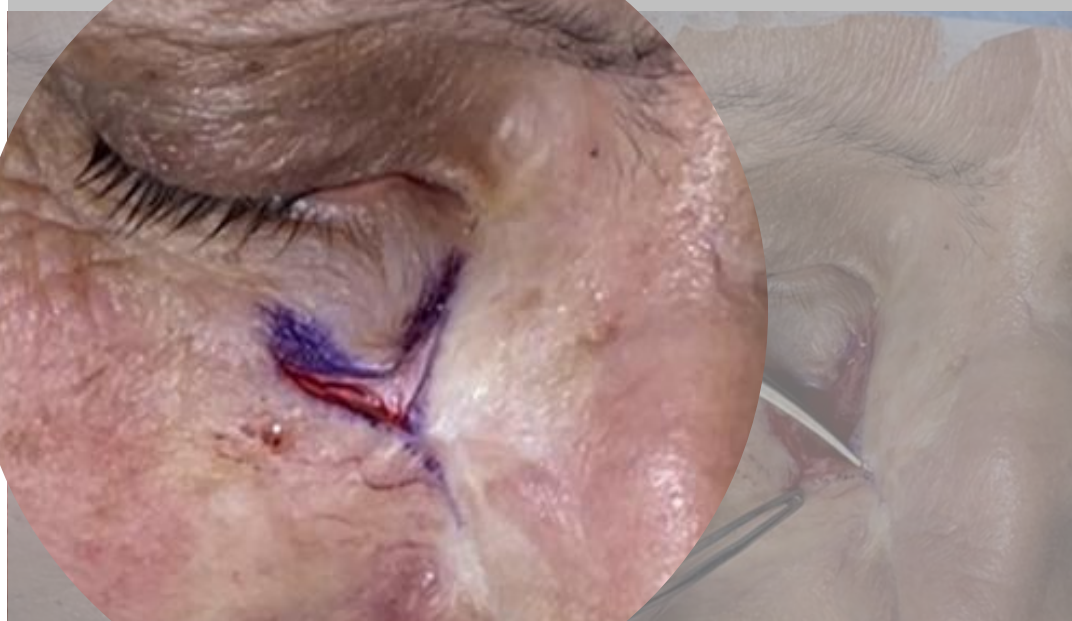

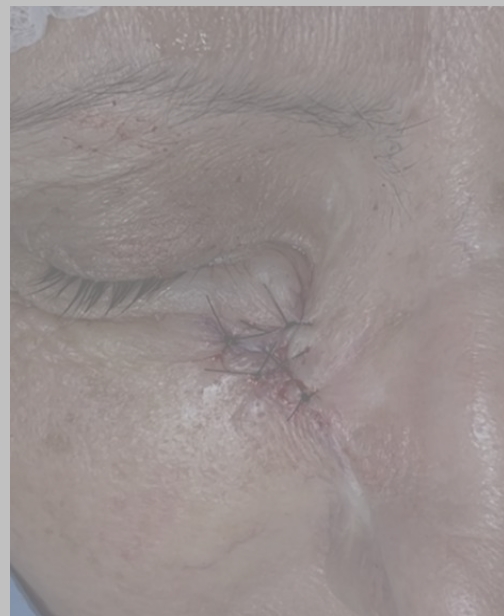

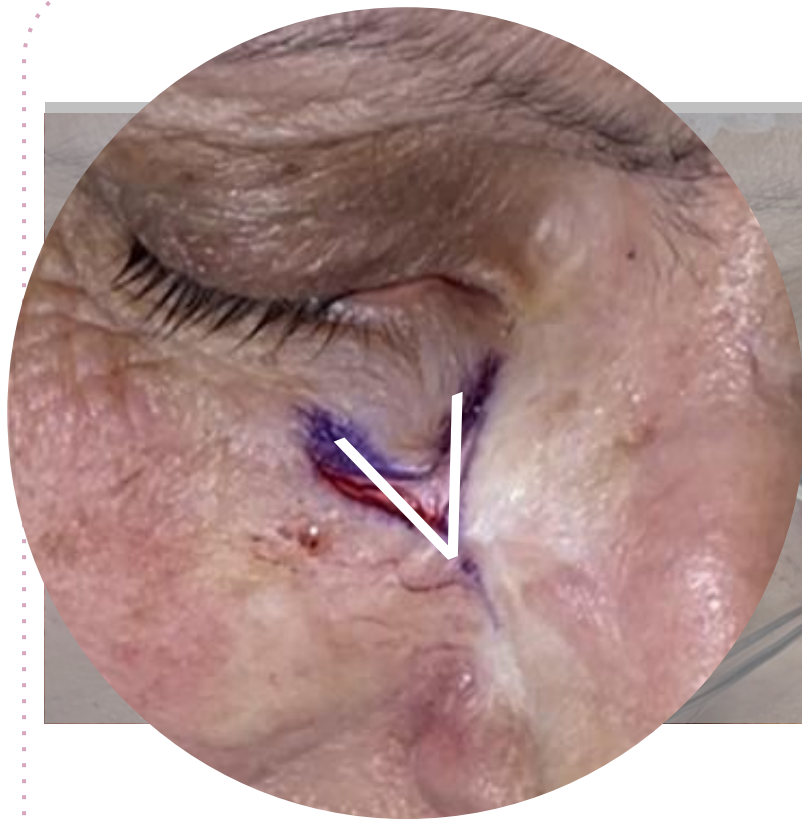

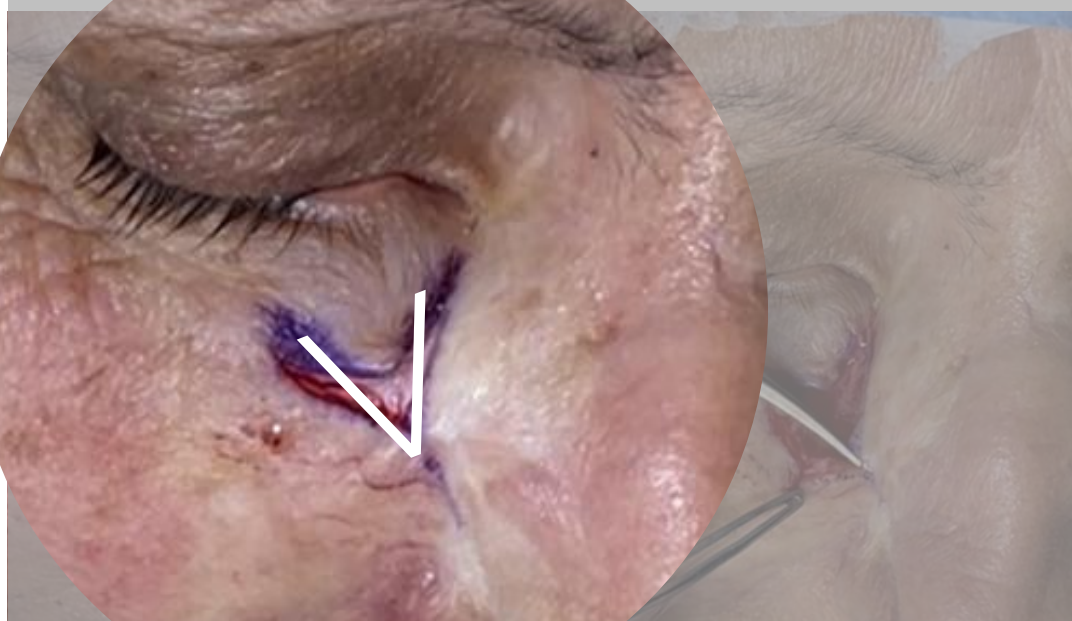

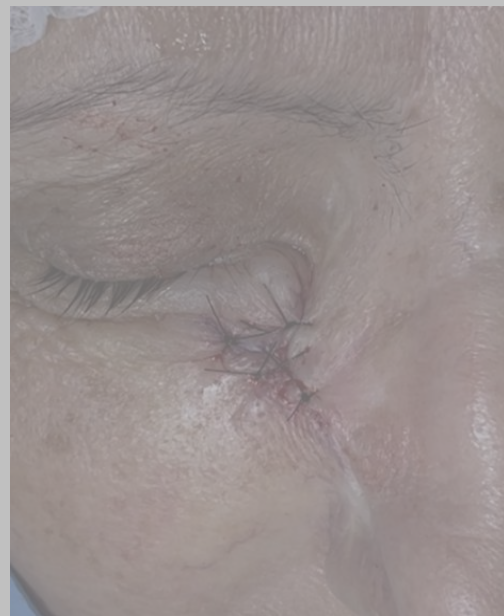

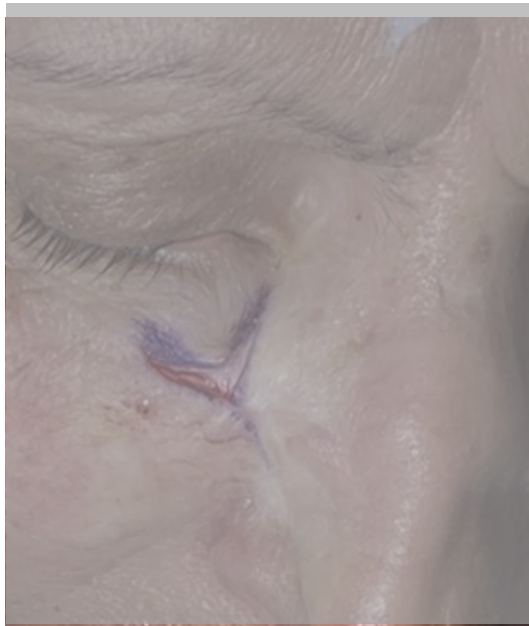

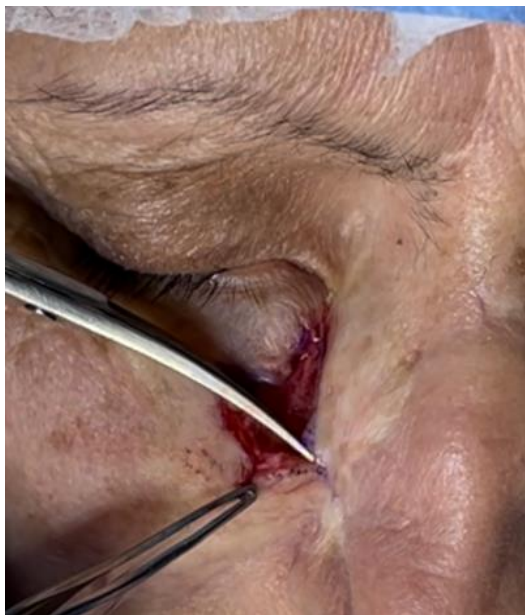

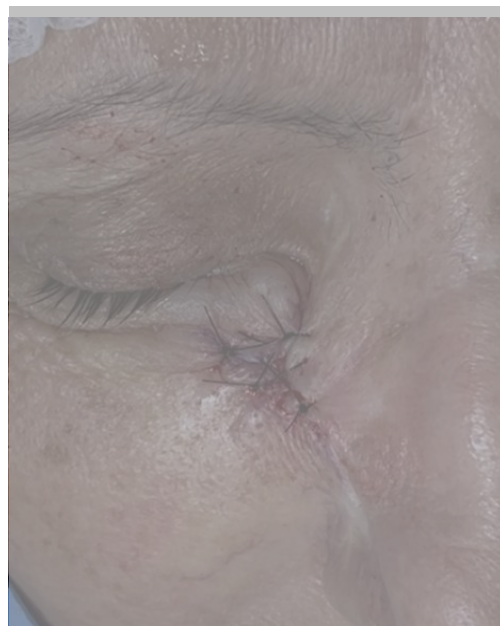

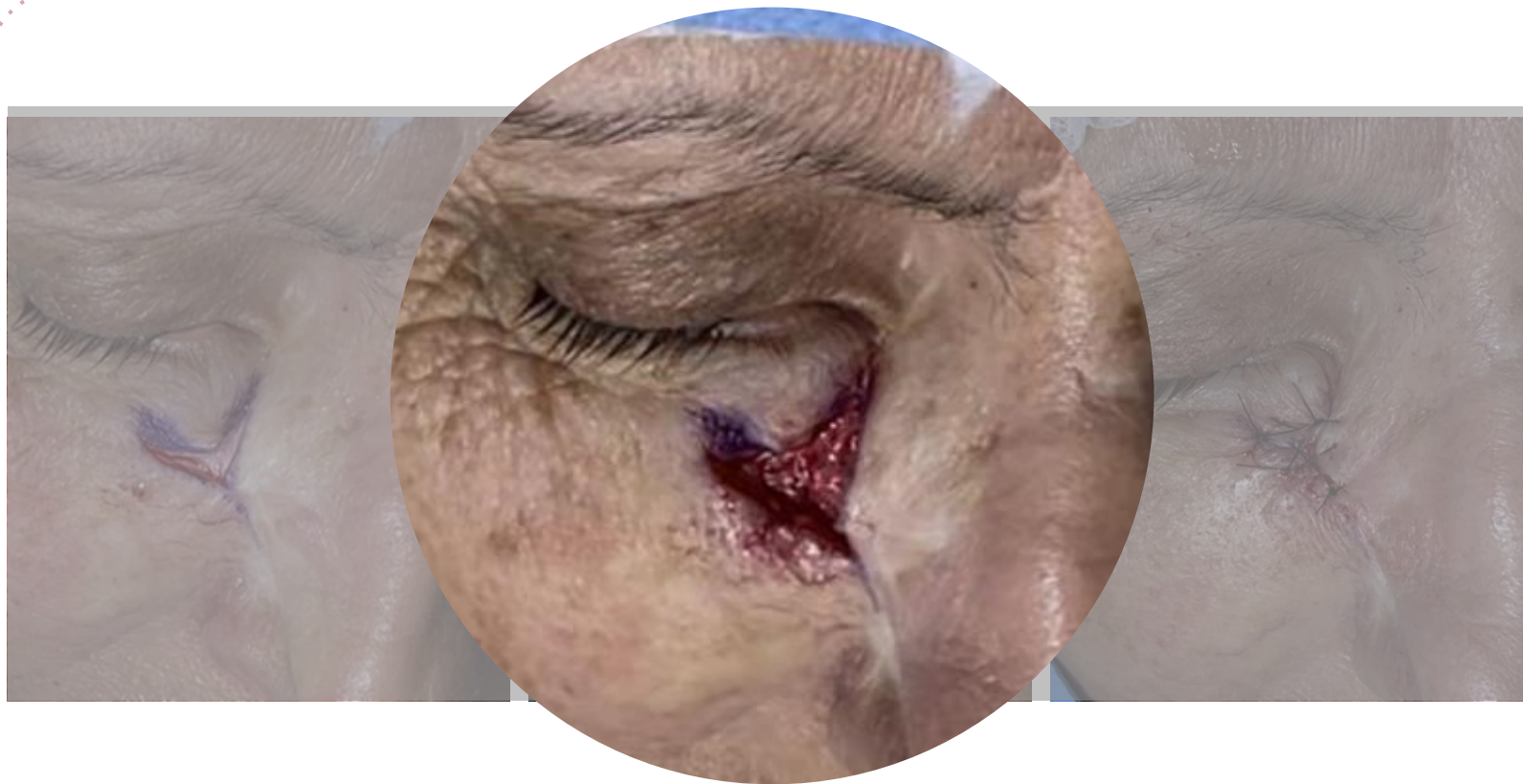

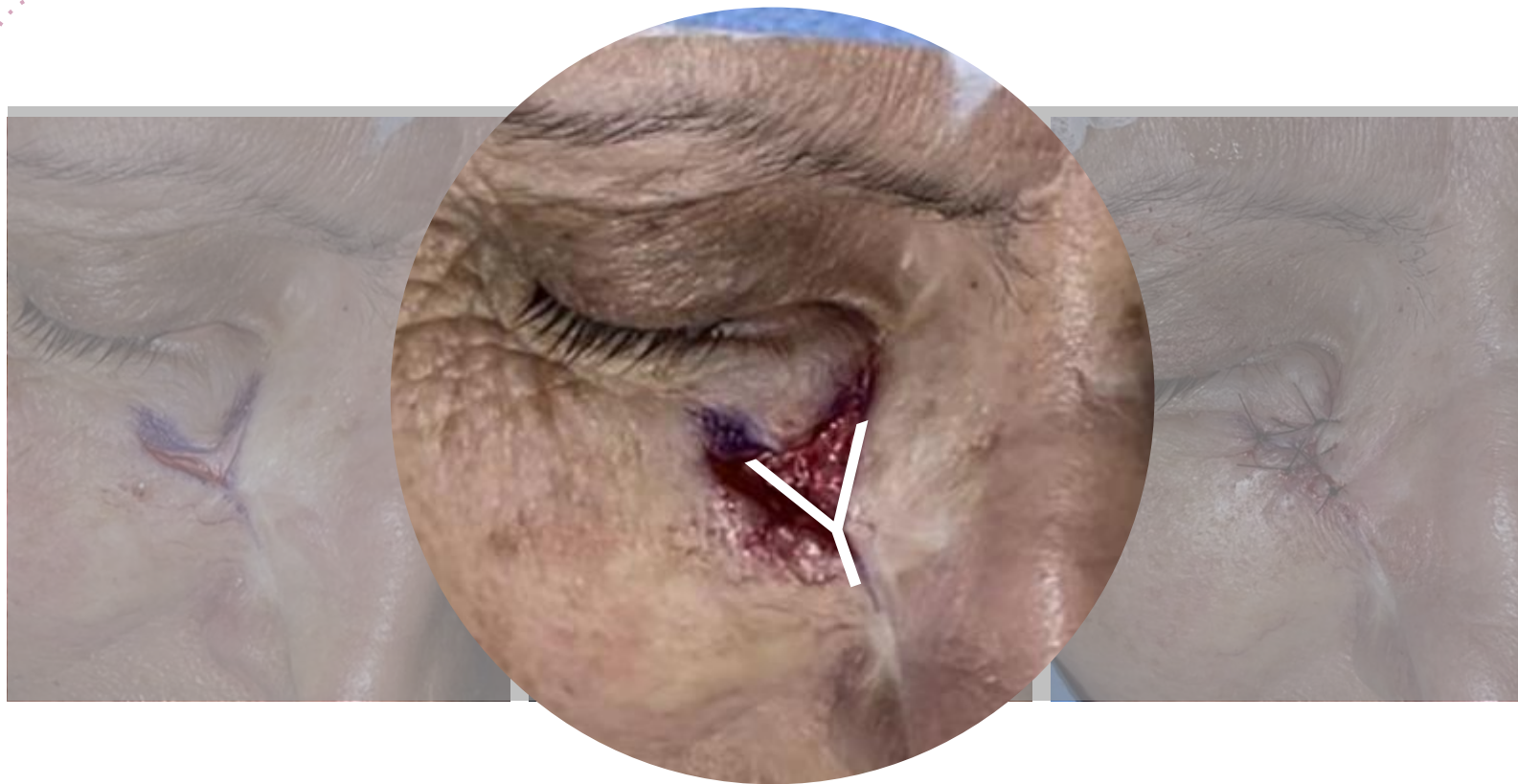

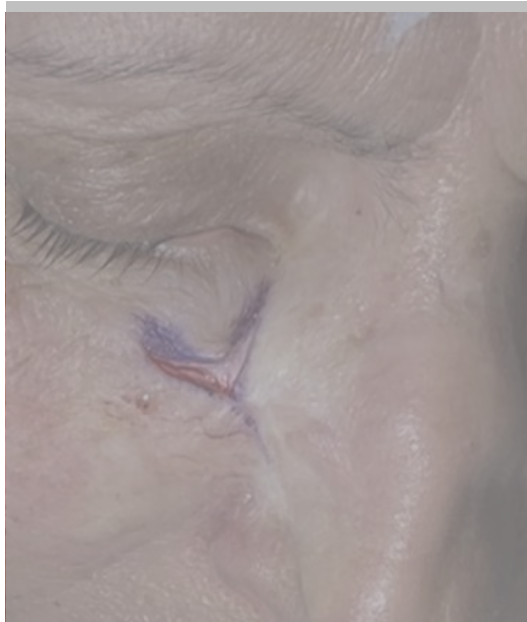

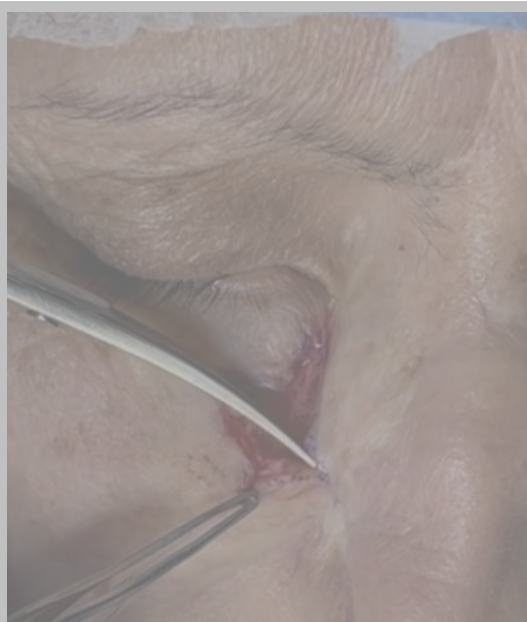

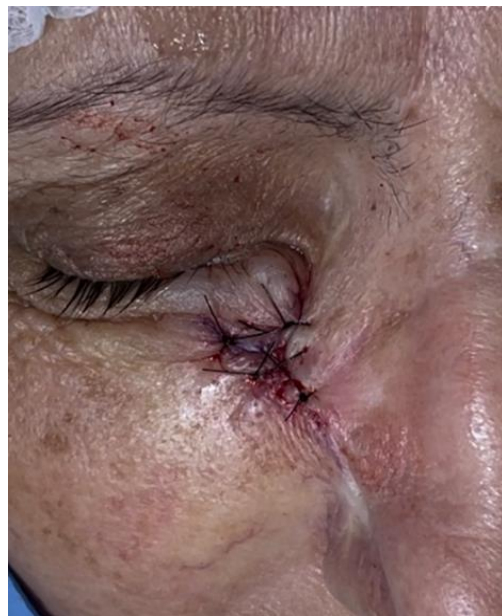

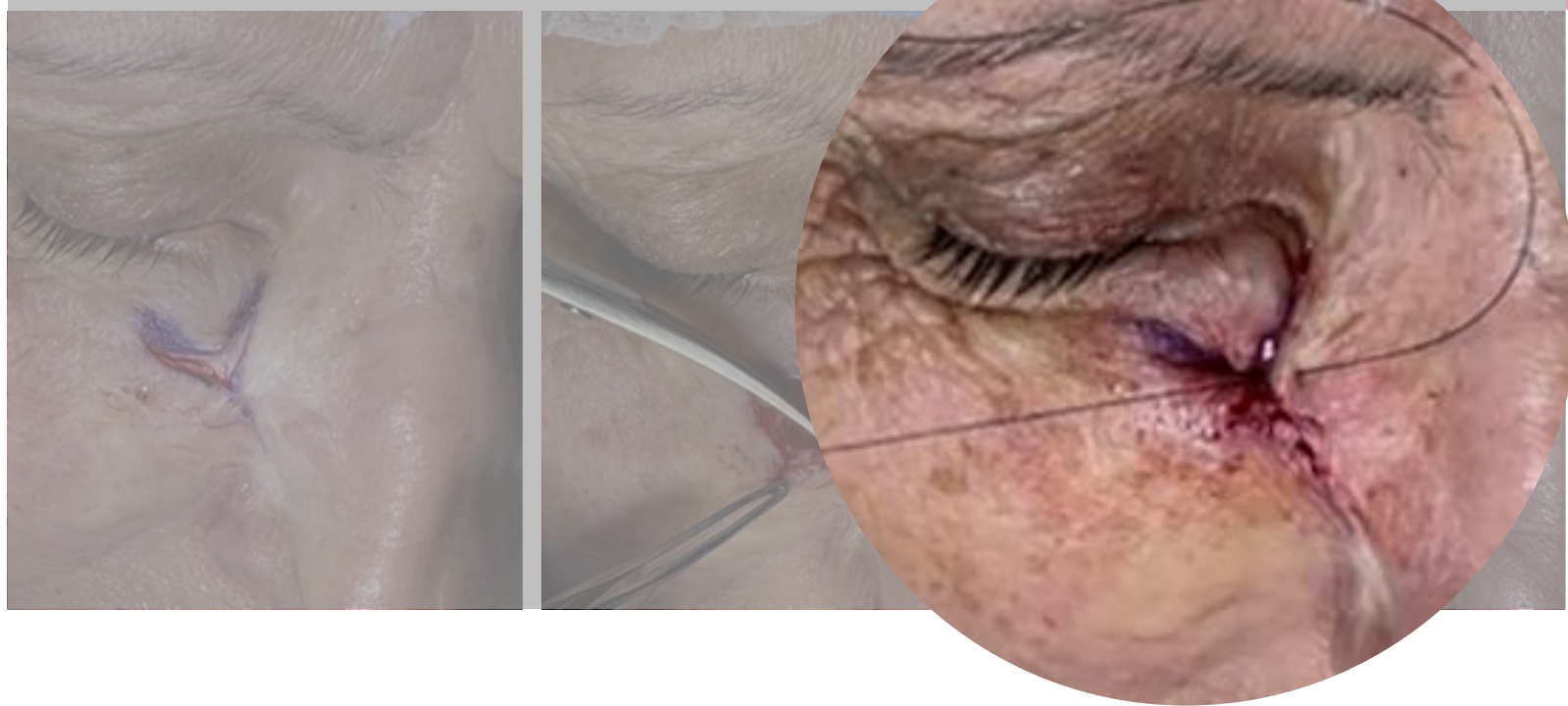

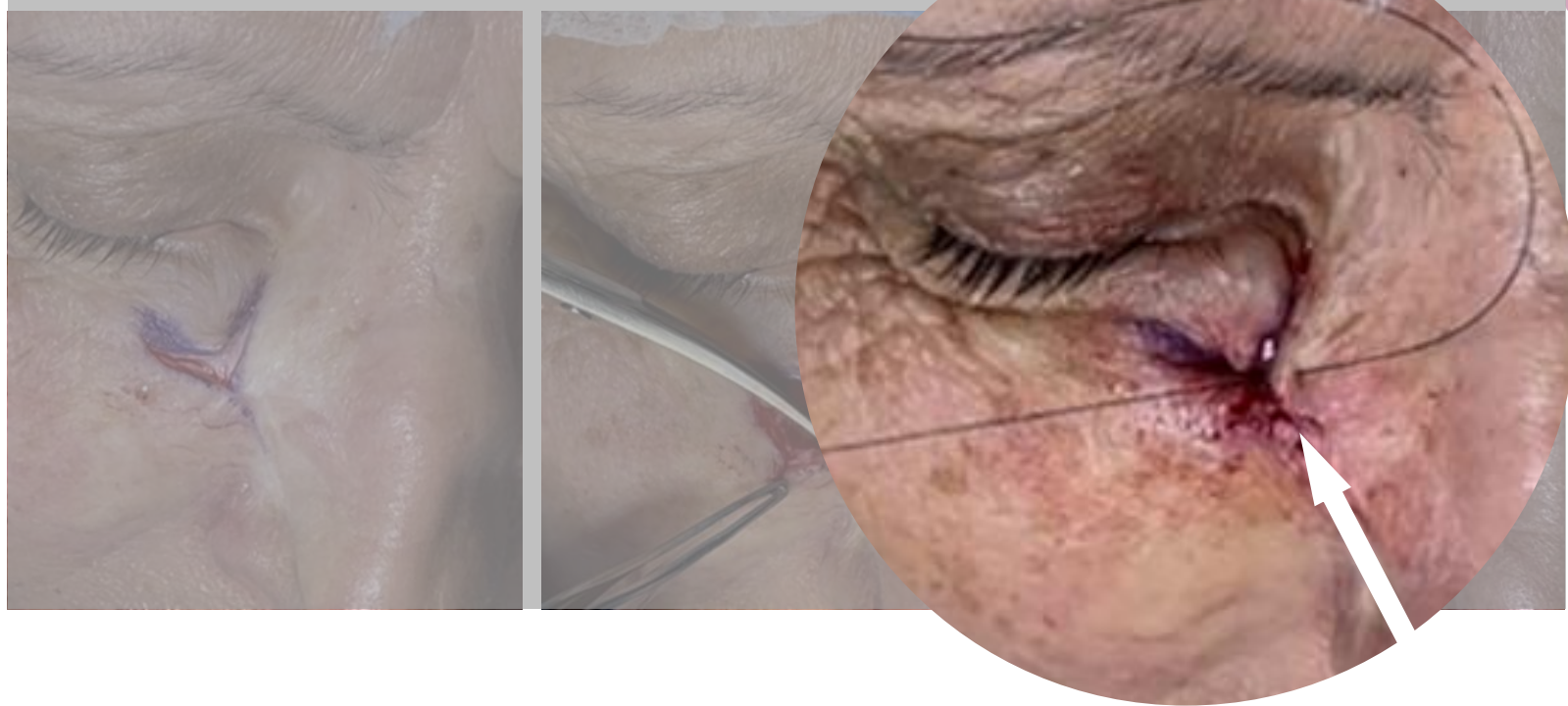

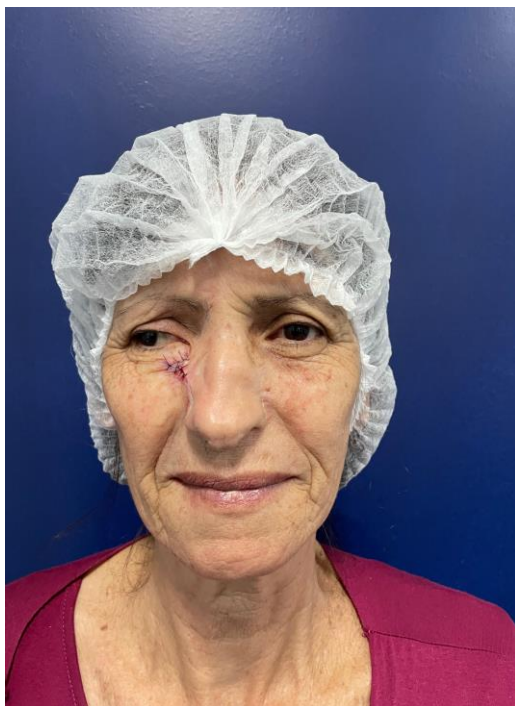

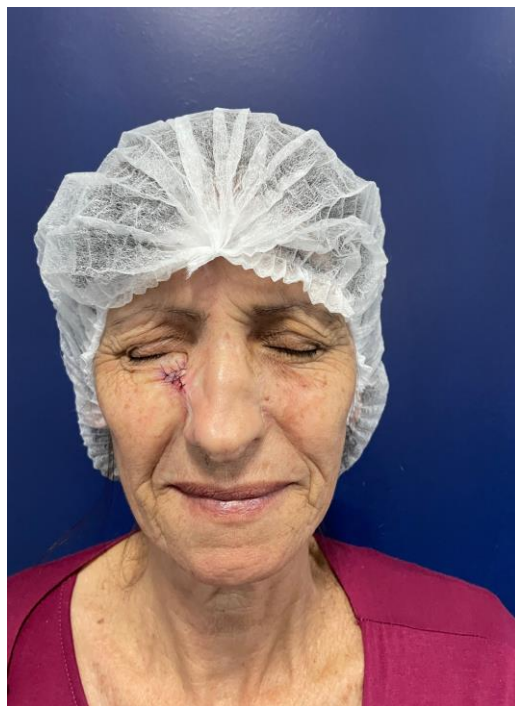

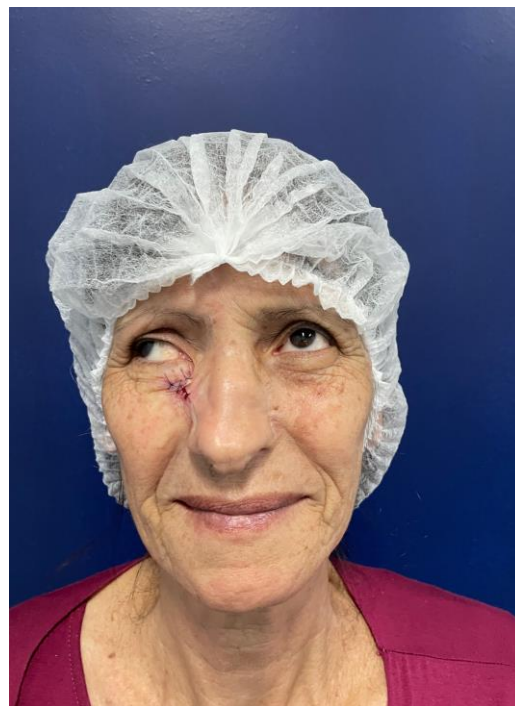

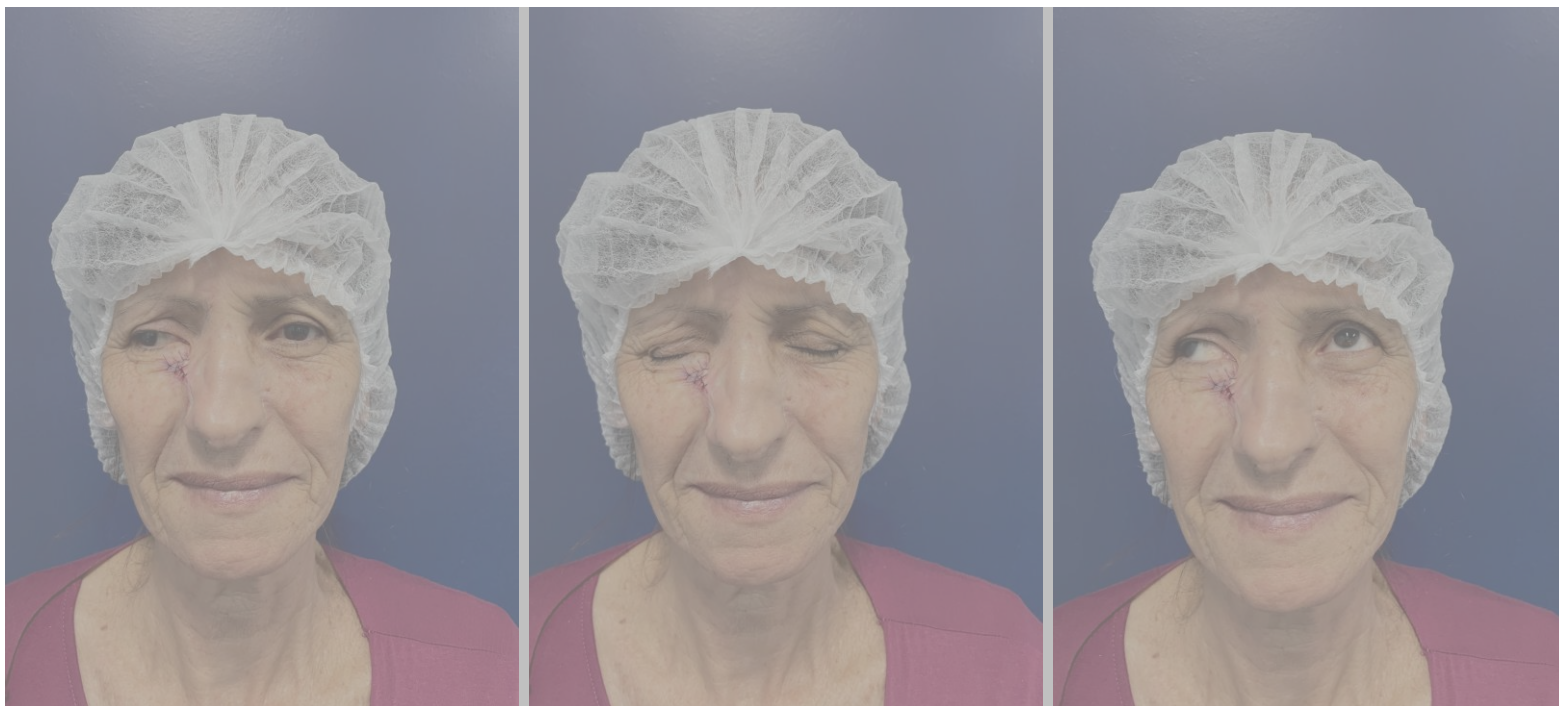

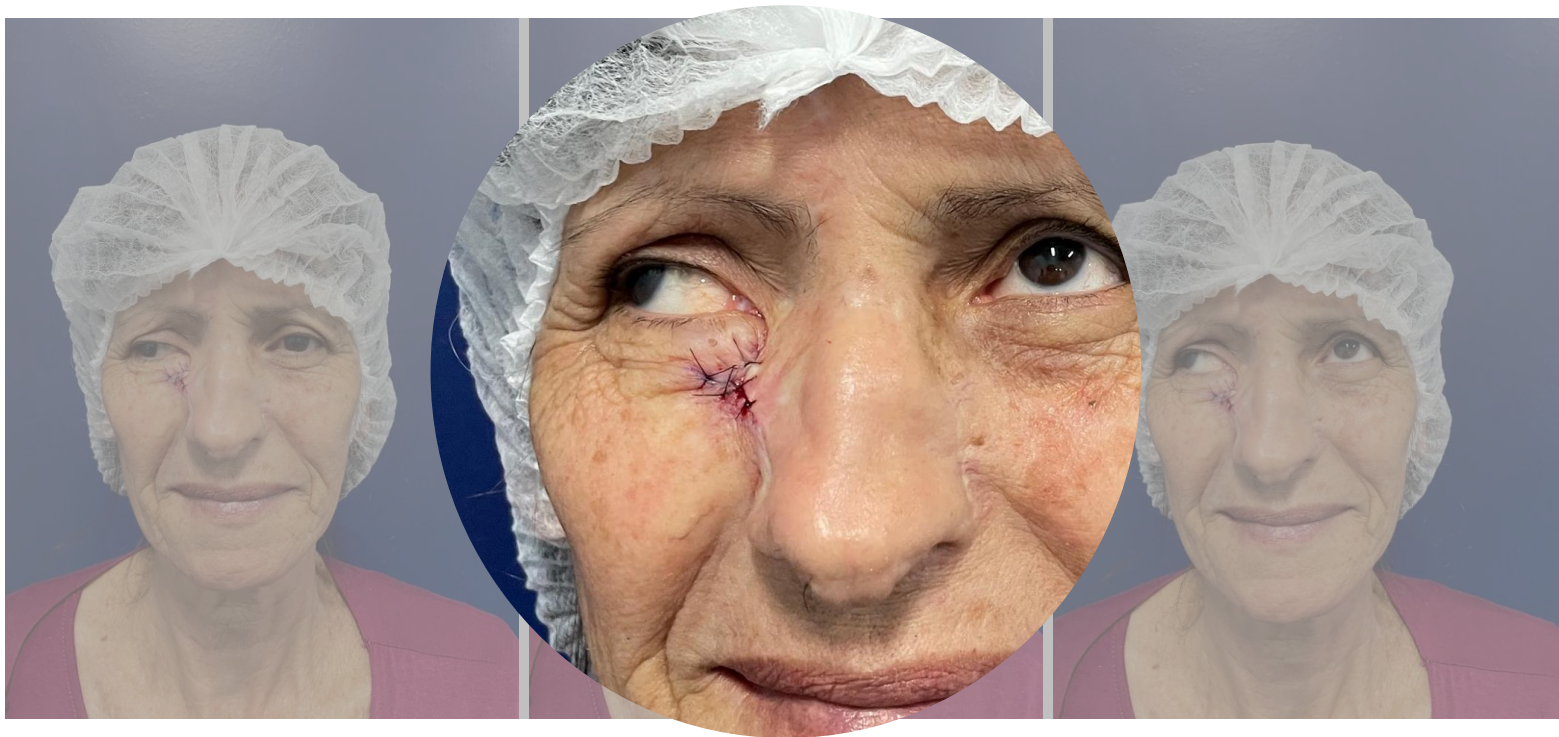

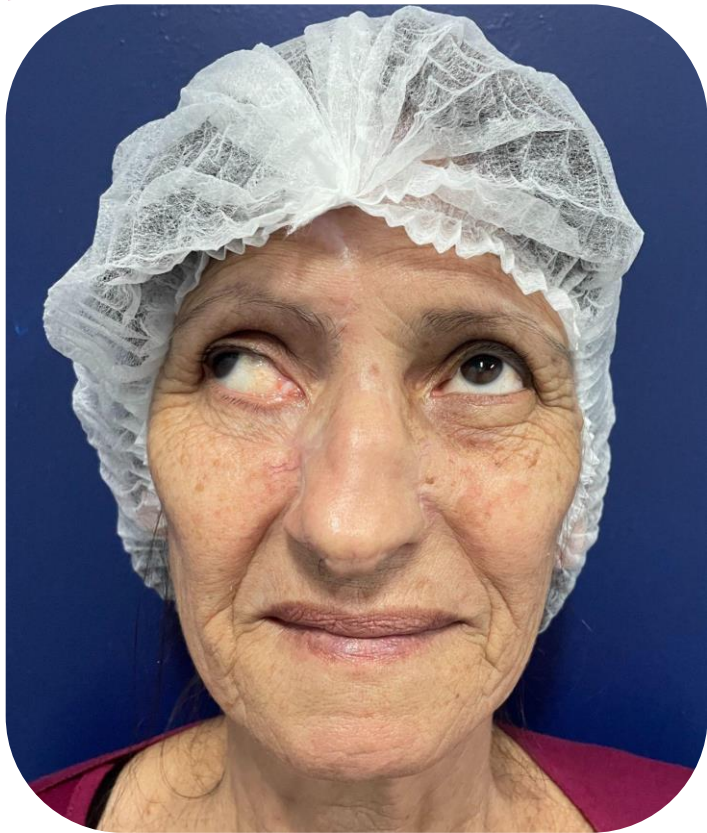

D0



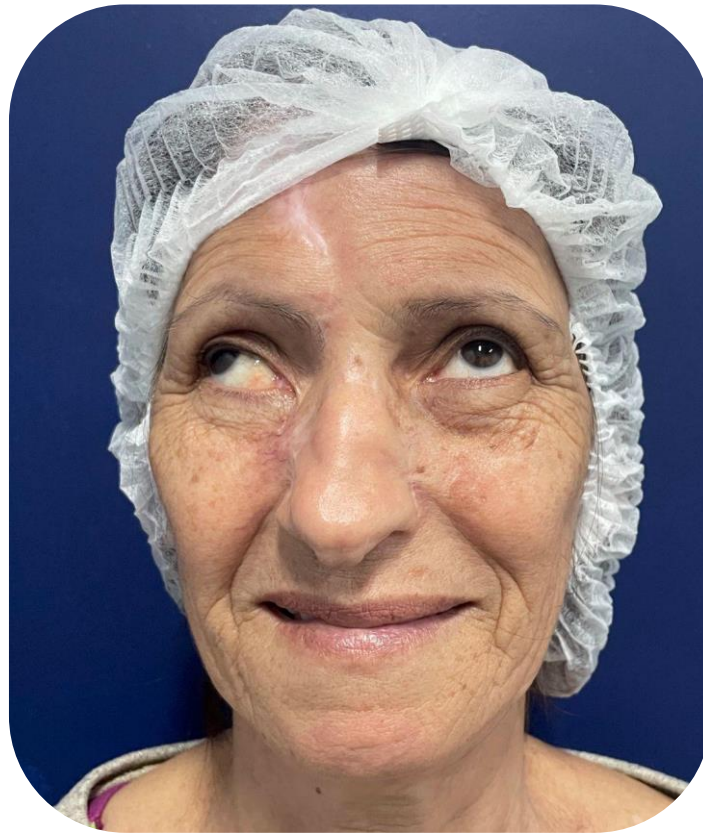

D7





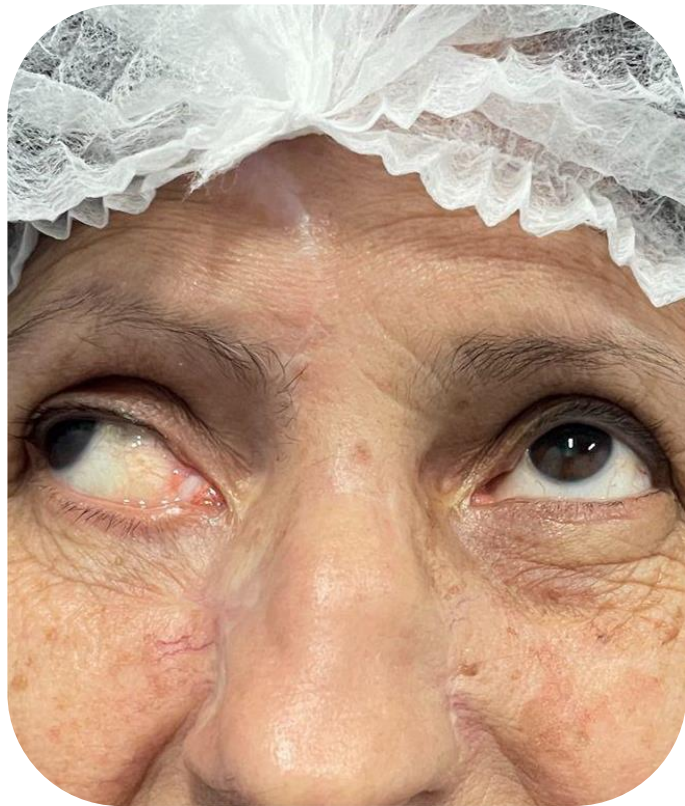

D0



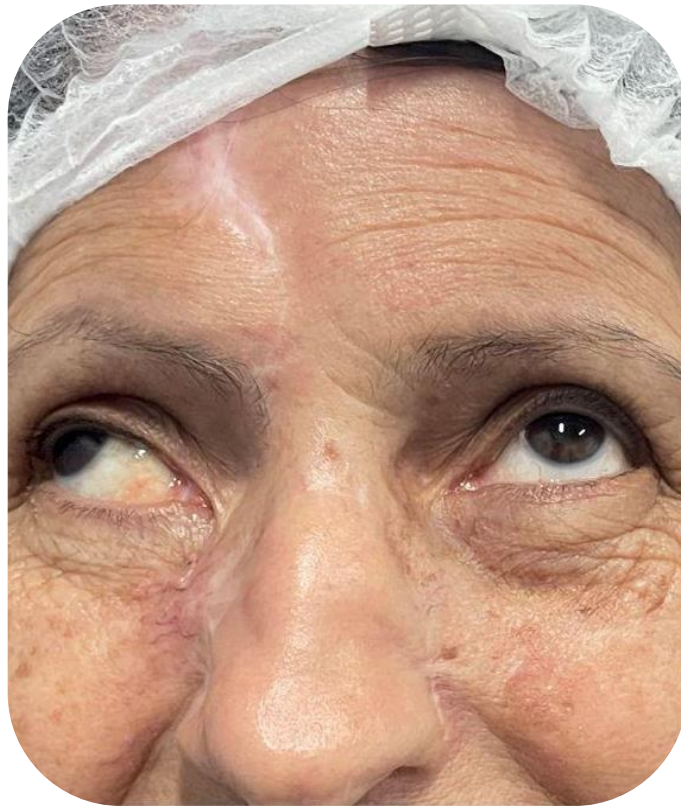

D7



Motivos da apresentação

- Importância do conhecimento da anatomia facial
- Manobras clínicas - prevenção de complicações cirúrgicas, como o ectrópio.
- **"Teste do bocejo"** - pré, **intra** e pós operatório.







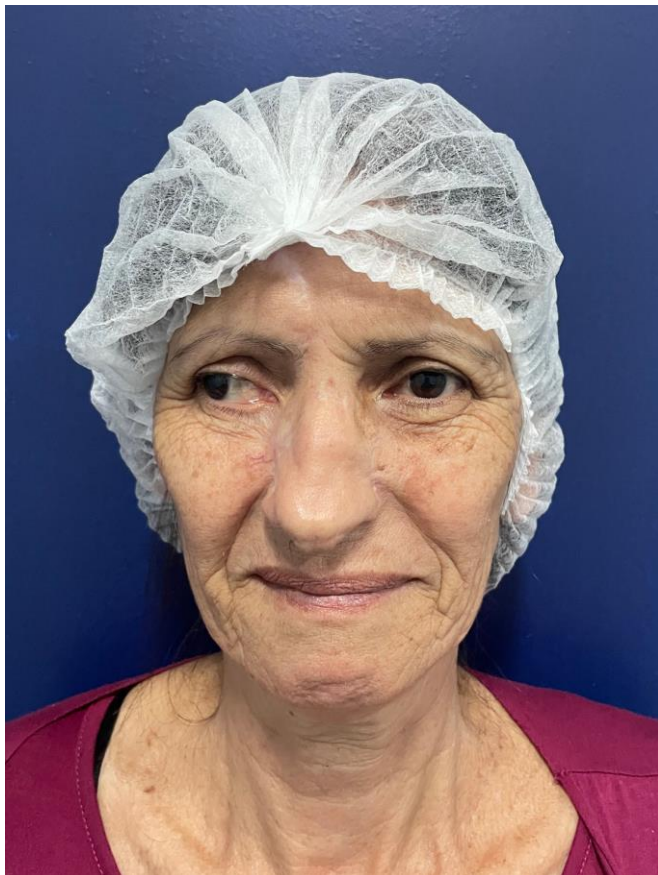

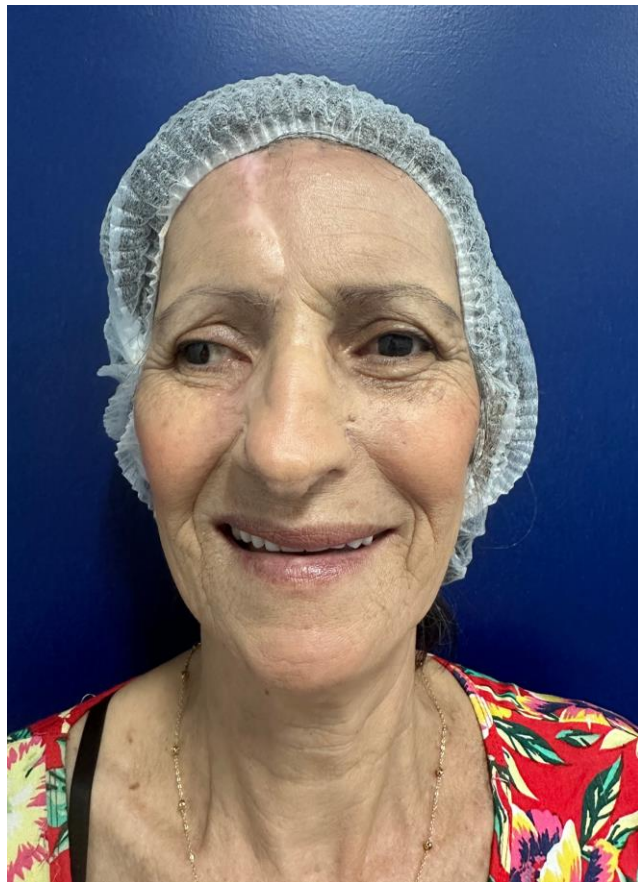

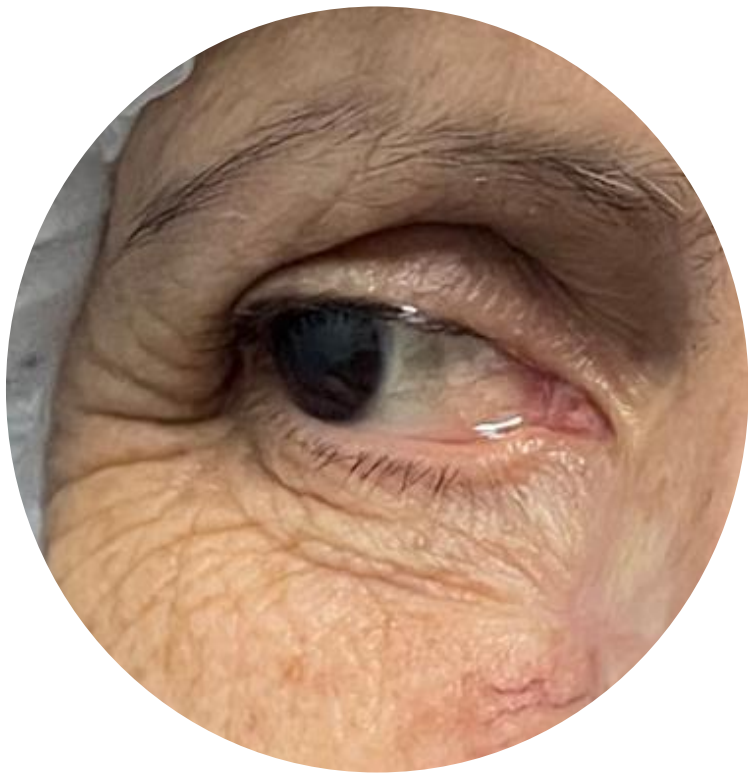

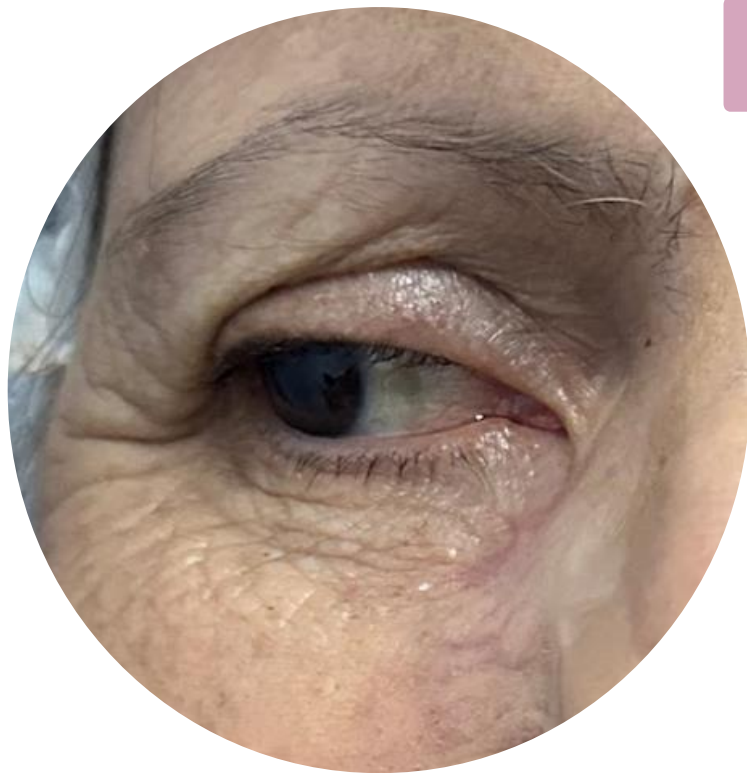

Bibliografia

- Fernández Canga P, Varas Meis E, Castiñeiras González J, Prada García C, Rodríguez Prieto MÁ. Ectropion in Dermatologic Surgery: Exploration and Reconstruction Techniques. *Actas Dermosifiliogr* (Engl Ed). 2020 Apr;111(3):229-235. English, Spanish. doi: 10.1016/j.ad.2019.06.004. Epub 2020 Feb 6. PMID: 32033770.
- Hubail R, Karaidi N, Al Awadhi A. Idiopathic Atrophoderma of Pasini and Pierini: A Case Report and Literature Review. *Cureus*. 2022 Jul 5;14(7):e26571. doi: 10.7759/cureus.26571. PMID: 35936167; PMCID: PMC9351397.
- Chambers CB, Moe KS. Periorbital Scar Correction. *Facial Plast Surg Clin North Am*. 2017 Feb;25(1):25-36. doi: 10.1016/j.fsc.2016.08.007. PMID: 27888891.
- Reich W, Heichel J, Fugiel E, Eckert AW. Lower eyelid ectropion as a sequela of different underlying diseases in maxillo-facial surgery: Diagnostics and treatment approaches. *J Craniomaxillofac Surg*. 2019 Dec;47(12):1952-1962. doi: 10.1016/j.jcms.2019.11.011. Epub 2019 Nov 29. PMID: 31812306.
- Song CX, Zhang YT, Tan C. Dermoscopic and Reflectance Confocal Microscopy Features of Superficial Morphea on Preexisting Atrophoderma of Pasini and Pierini. *Dermatol Pract Concept*. 2022 Apr 1;12(2):e2022048. doi: 10.5826/dpc.1202a48. PMID: 35646456; PMCID: PMC9116526.
- Rohrer, T. E. *Flaps and Grafts in Dermatologic Surgery*, 1 ed. Bristish: Elsevier, 2007..
- Hakim F, Phelps PO. Entropion and ectropion. *Dis Mon*. 2020 Oct;66(10):101039. doi: 10.1016/j.disamonth.2020.101039. Epub 2020 Jun 29. PMID: 32616300.
- Honda M, Oyama N, Uesugi S, Katoh T, Hasegawa M. Successful treatment with oral minocycline in a case with a long-standing idiopathic atrophoderma of Pasini and Pierini: Histopathological comparison with the contralateral normal skin. *J Dermatol*. 2019 Dec;46(12):e472-e474. doi: 10.1111/1346-8138.15064. Epub 2019 Aug 28. PMID: 31463968.



Obrigada