



UNIVERSIDADE DO ESTADO DO RIO DE JANEIRO
HOSPITAL UNIVERSITÁRIO PEDRO ERNESTO
SERVIÇO DE DERMATOLOGIA
CENTRO DE ESTUDOS EM TRICOLOGIA



Espectro fenotípico foliculite decalvante – liquen plano pilar: afinal, o que é?

André Donda

Thiago Jeunon

Daniel Obadia

Marcela Benez

Luciana Lemes

Daniel Fernandes

Caso clínico

- ID: ♀, 16 anos, Fitzpatrick V
- HDA:
 - alopecia em placa desde os 7 anos
 - hiperalgesia, prurido e exsudação purulenta
 - foliculite decalvante?
- HPP: sobrepeso





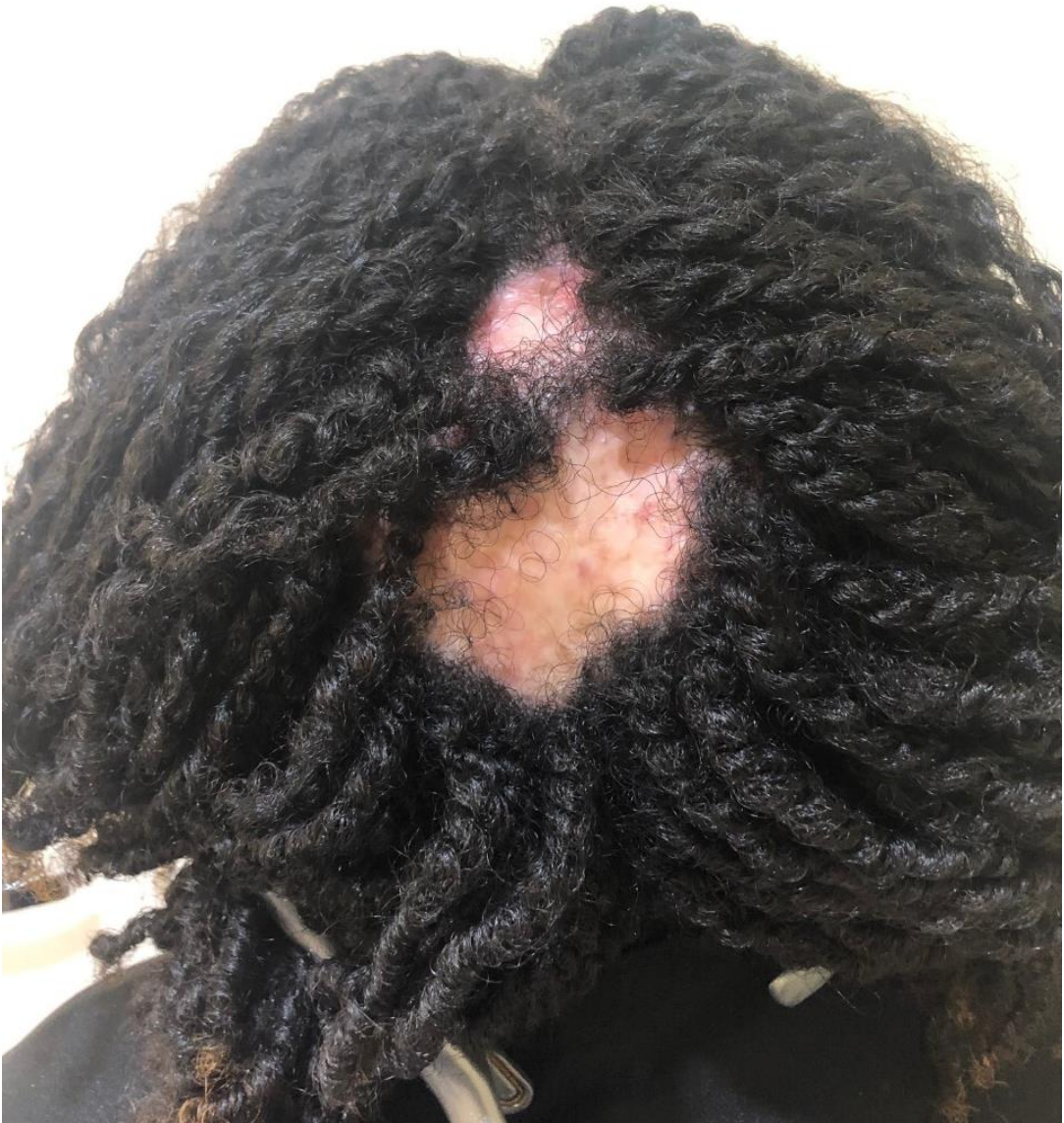

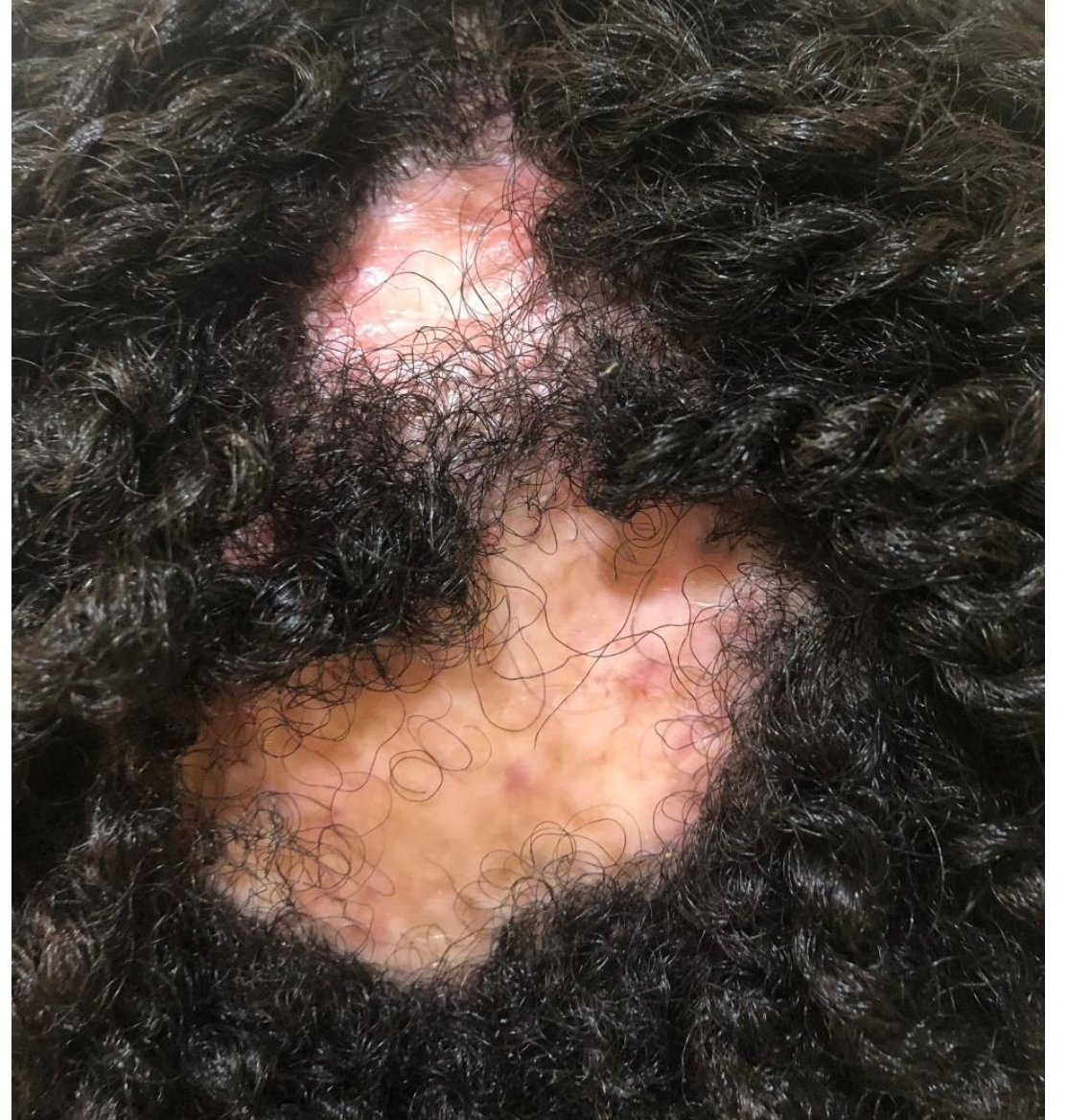

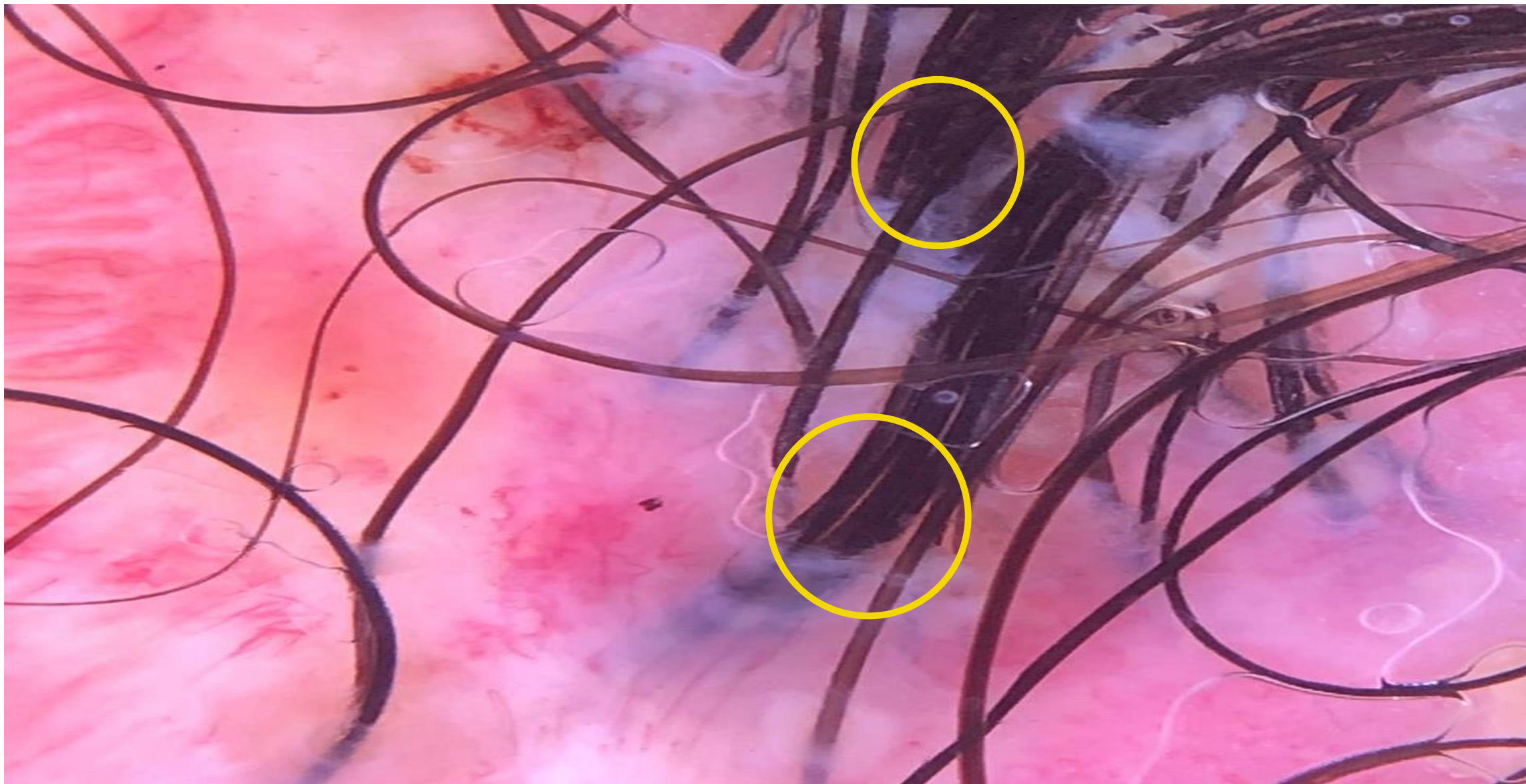

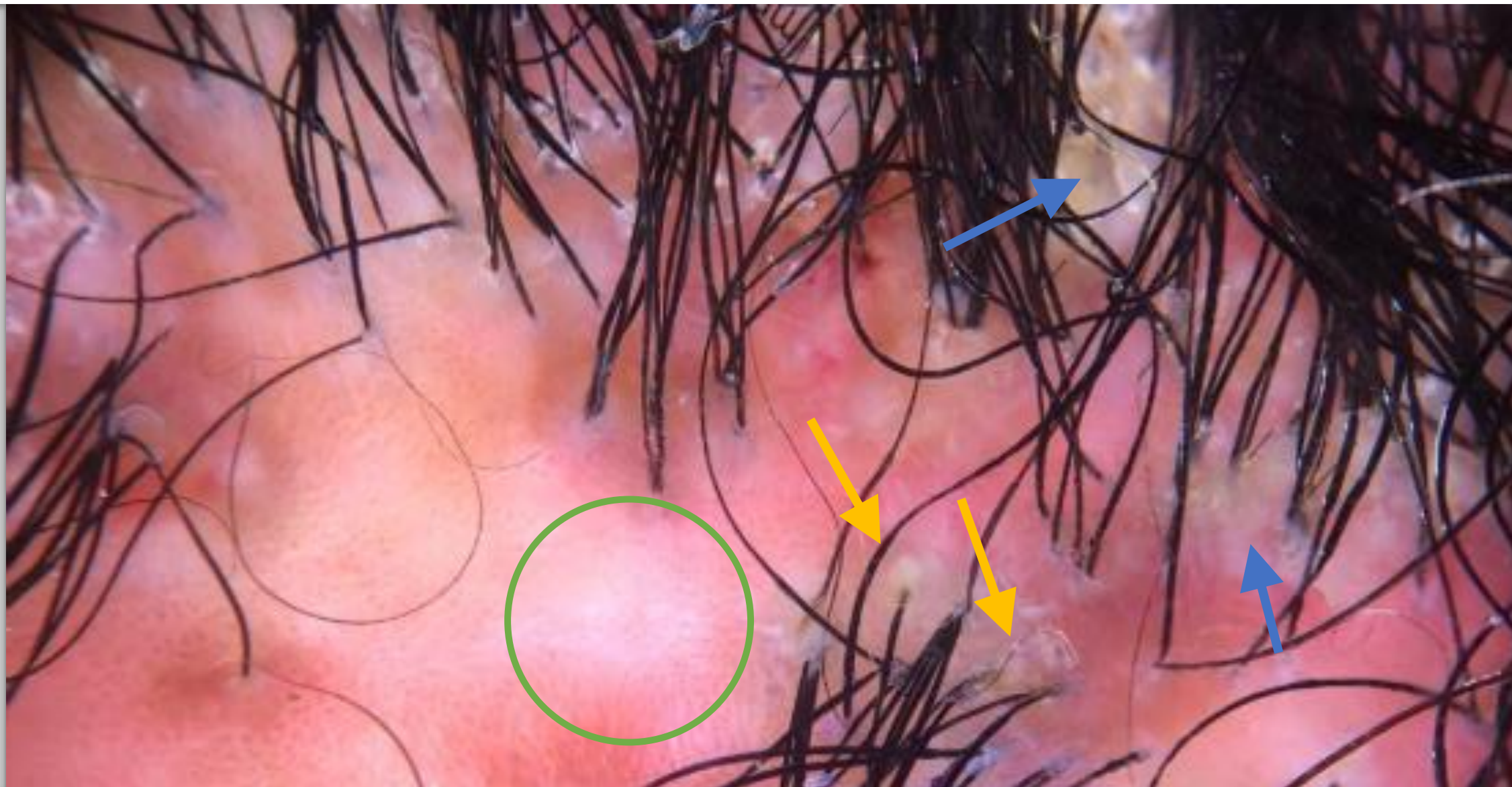

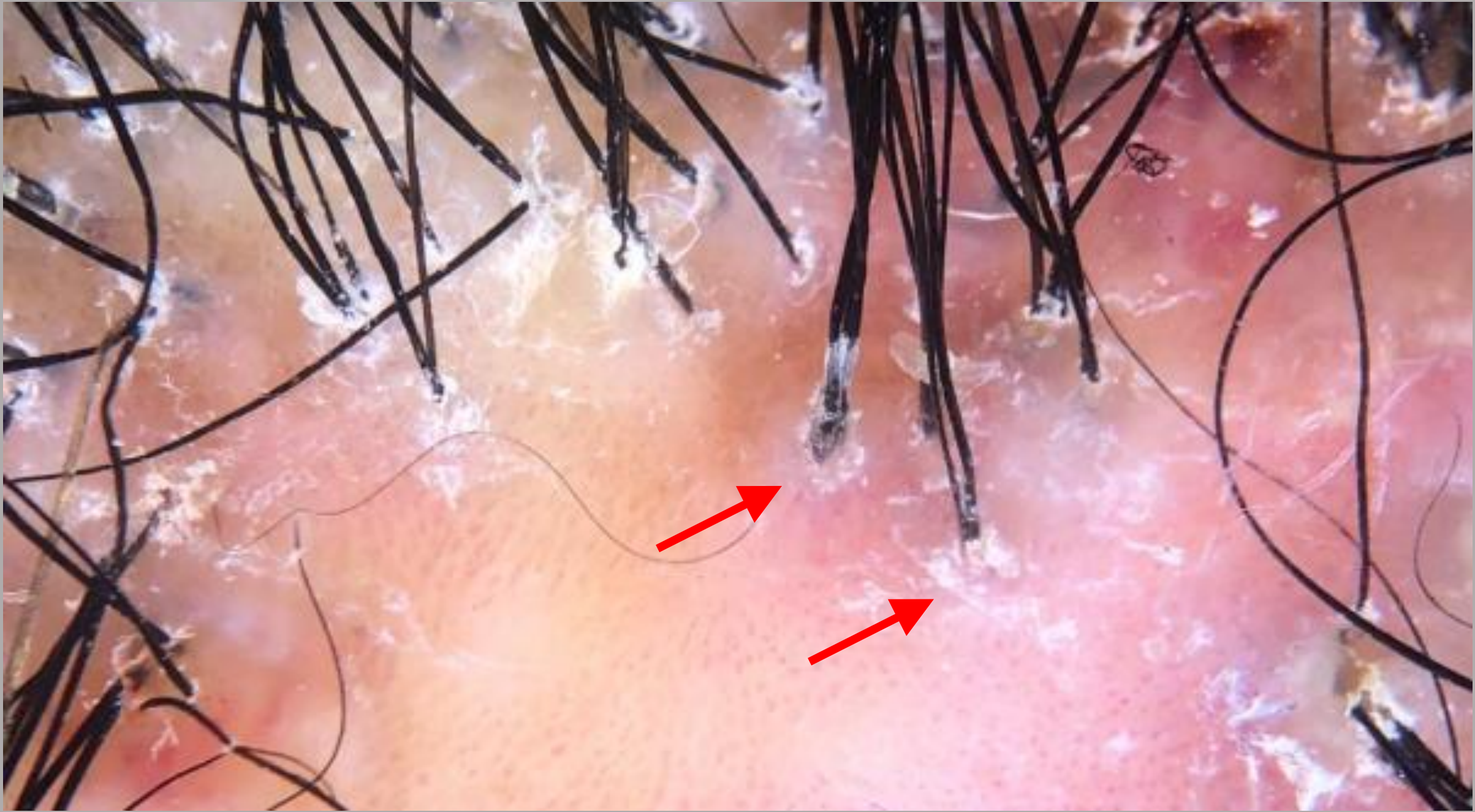

?





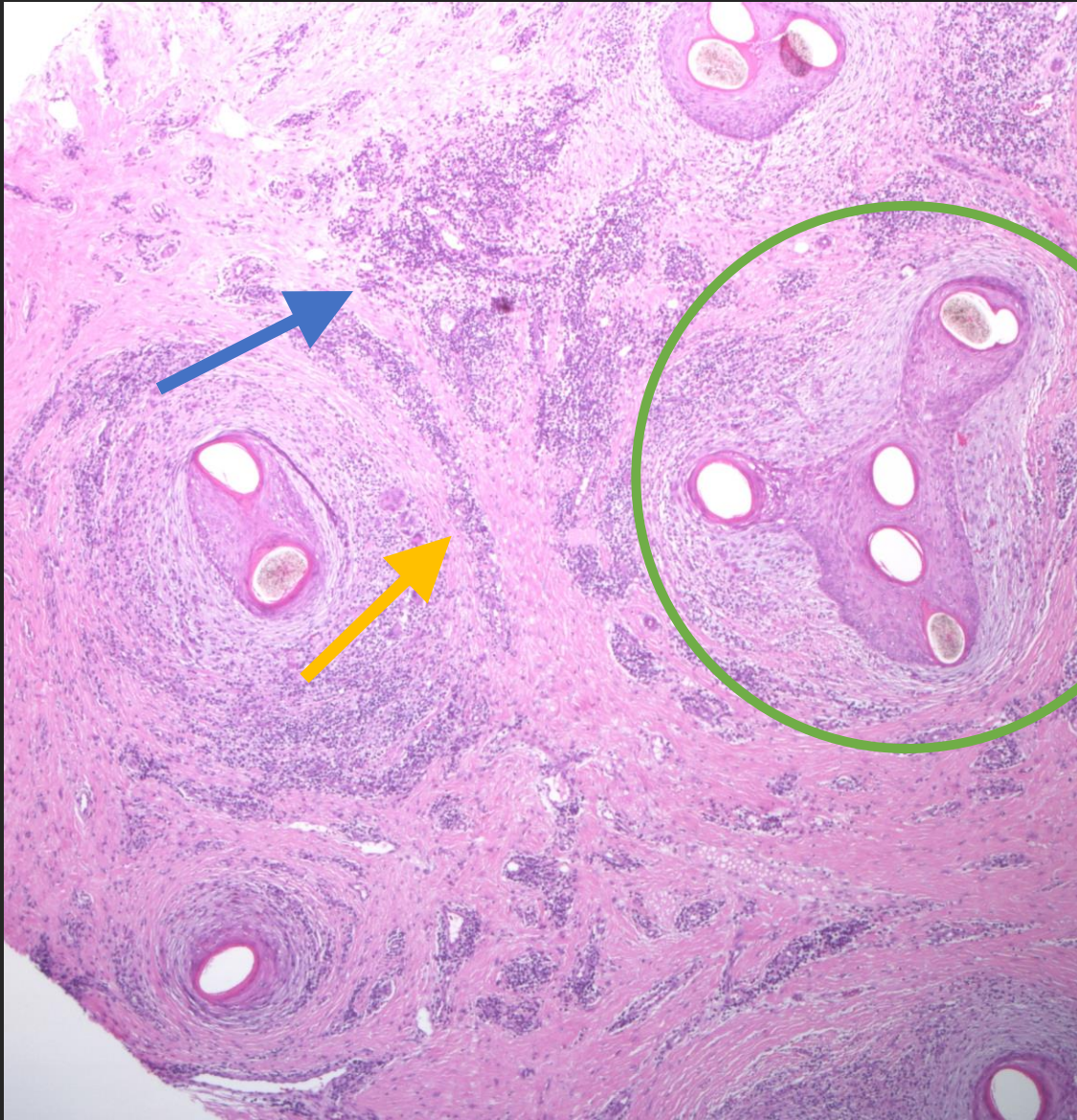

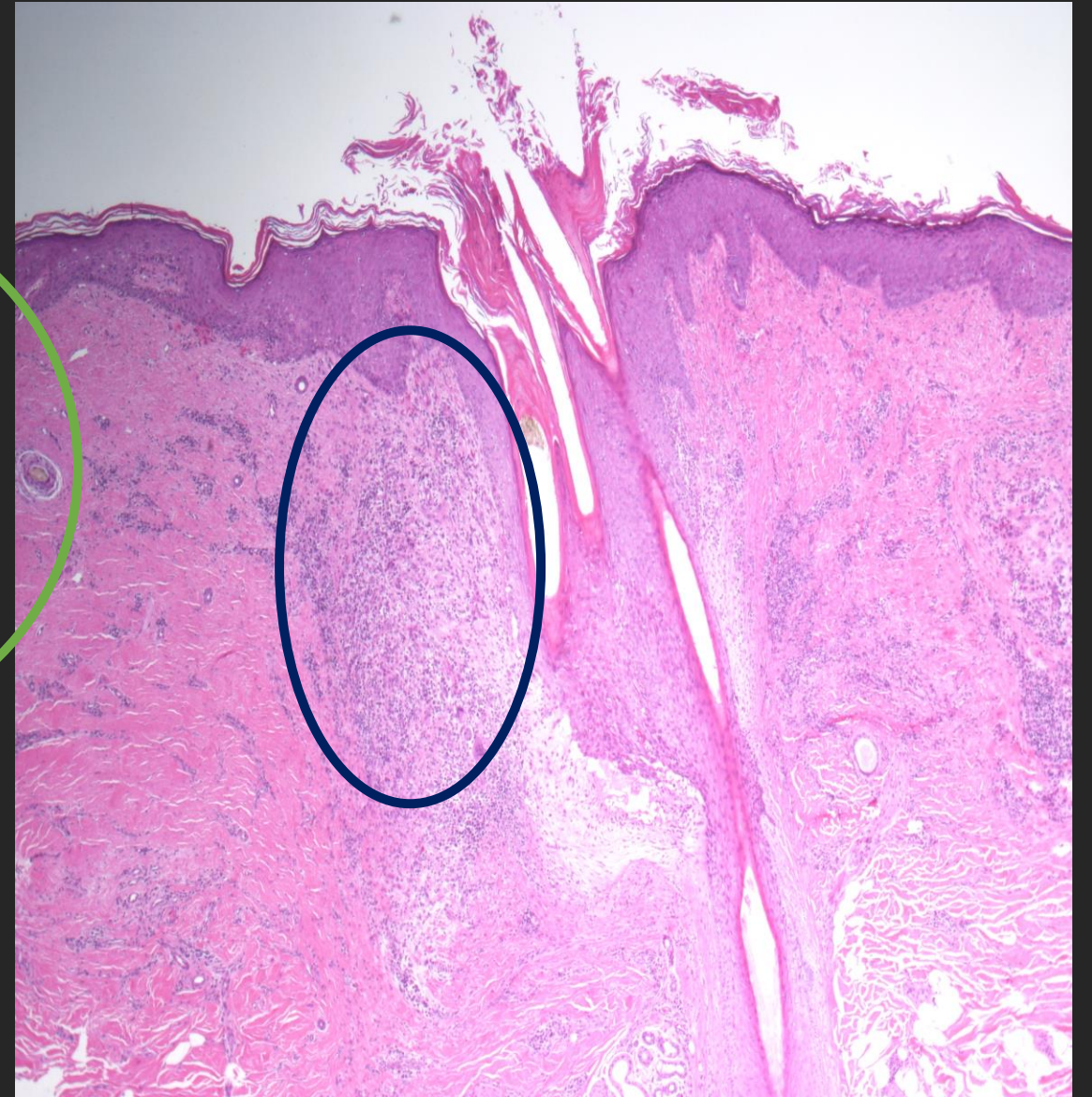

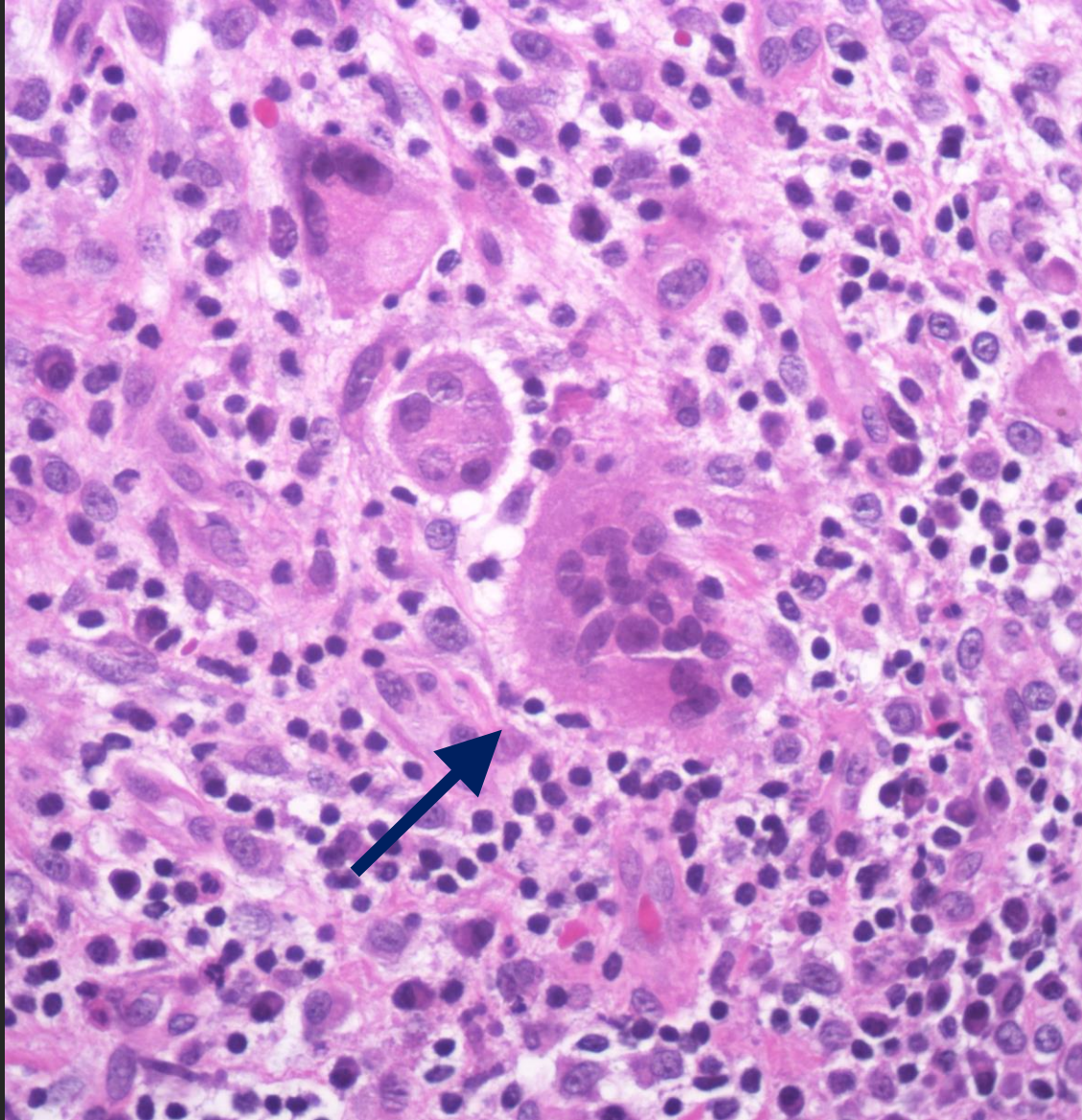

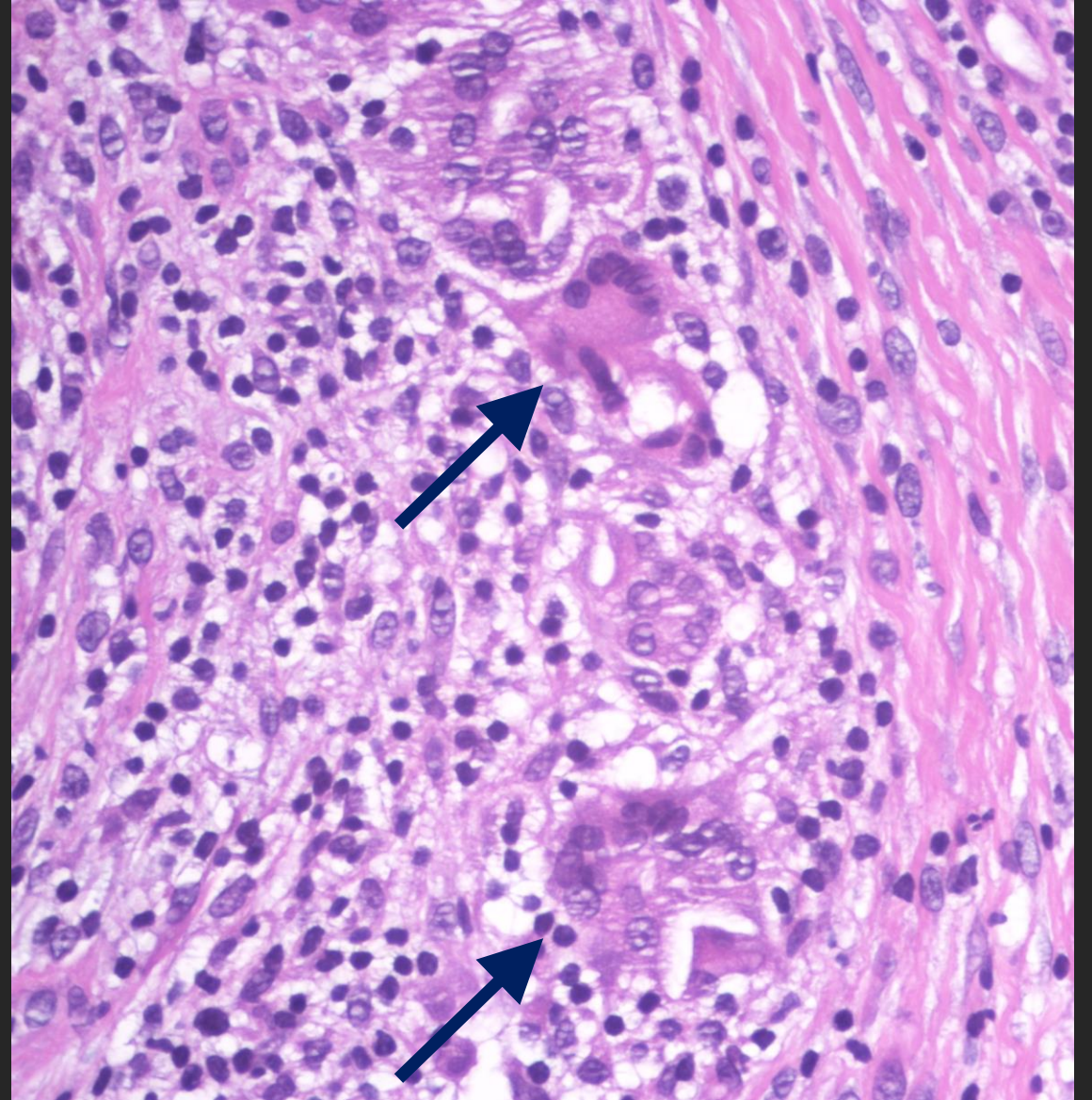

Espectro fenotípico

Foliculite decalvante e

Liquen plano pilar



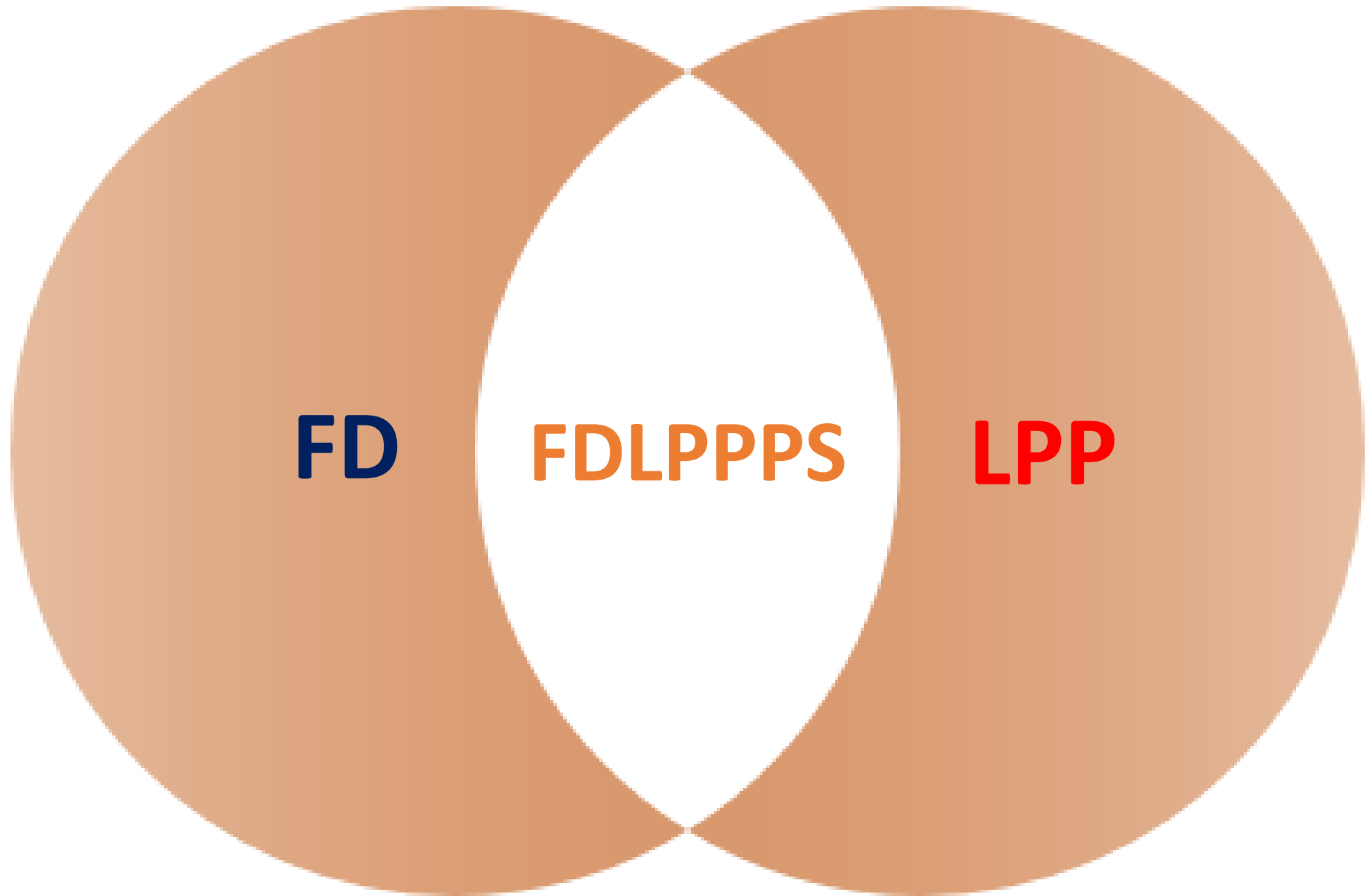

Concise report

Folliculitis decalvans and lichen planopilaris phenotypic spectrum: a case series of biphasic clinical presentation and theories on pathogenesis

L. Yip  , T. H. Barrett, M. J. Harries

First published: 24 April 2019 | <https://doi.org/10.1111/ced.13989> | Citations: 14



The American Journal
of Dermatopathology

THE JOURNAL OF THE INTERNATIONAL SOCIETY OF DERMATOPATHOLOGY

ORIGINAL STUDY

Folliculitis Decalvans and Lichen Planopilaris Phenotypic Spectrum—A Series of 7 New Cases With Focus on Histopathology

Andjela Egger, BS, Olivera Stojadinovic, MD, and Mariya Miteva, MD

FDLPPPS

FD

LPP

FDLPPPS

FDLPPPS

Apresentação
bifásica de FD e LPP
não é incomum

FD → LPP

Patogênese

Staphylococcus aureus



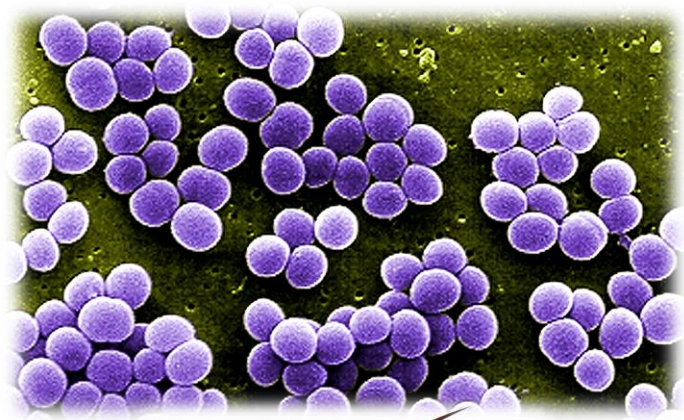

**Imunidade
inata**



**Imunidade
celular**



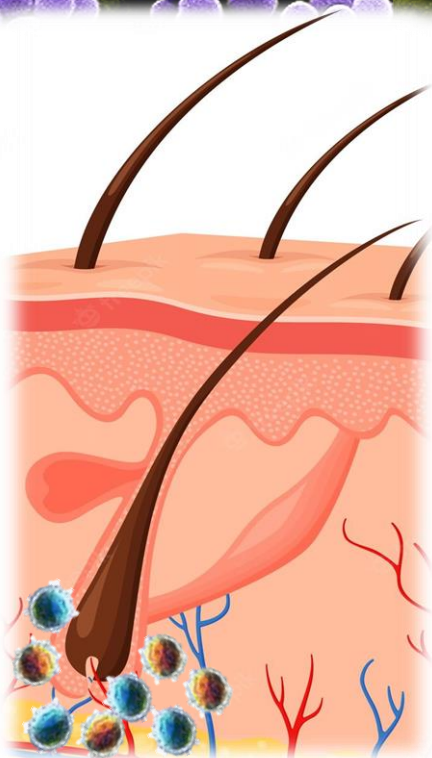

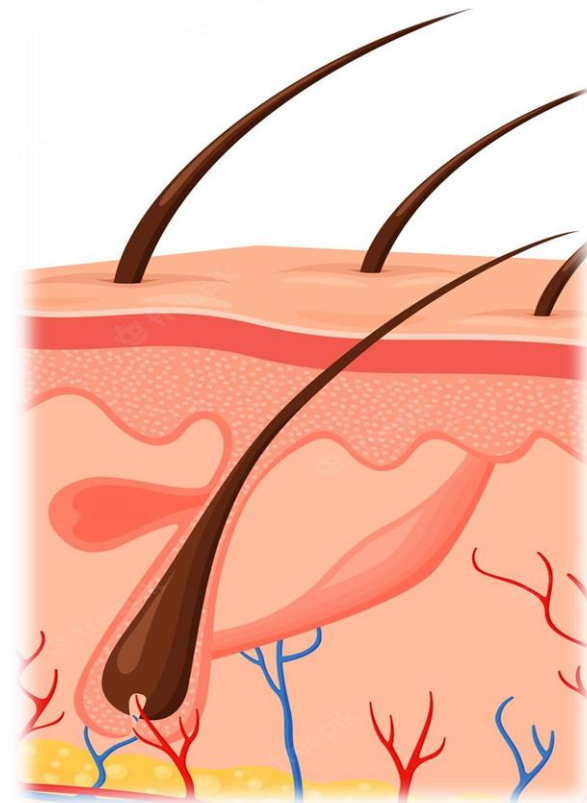

FDLPPPS

Hipóteses alternativas

LPP induzido
por f. Koebner

LPP prévio
não identificado

Alopecias cicatriciais



LPP



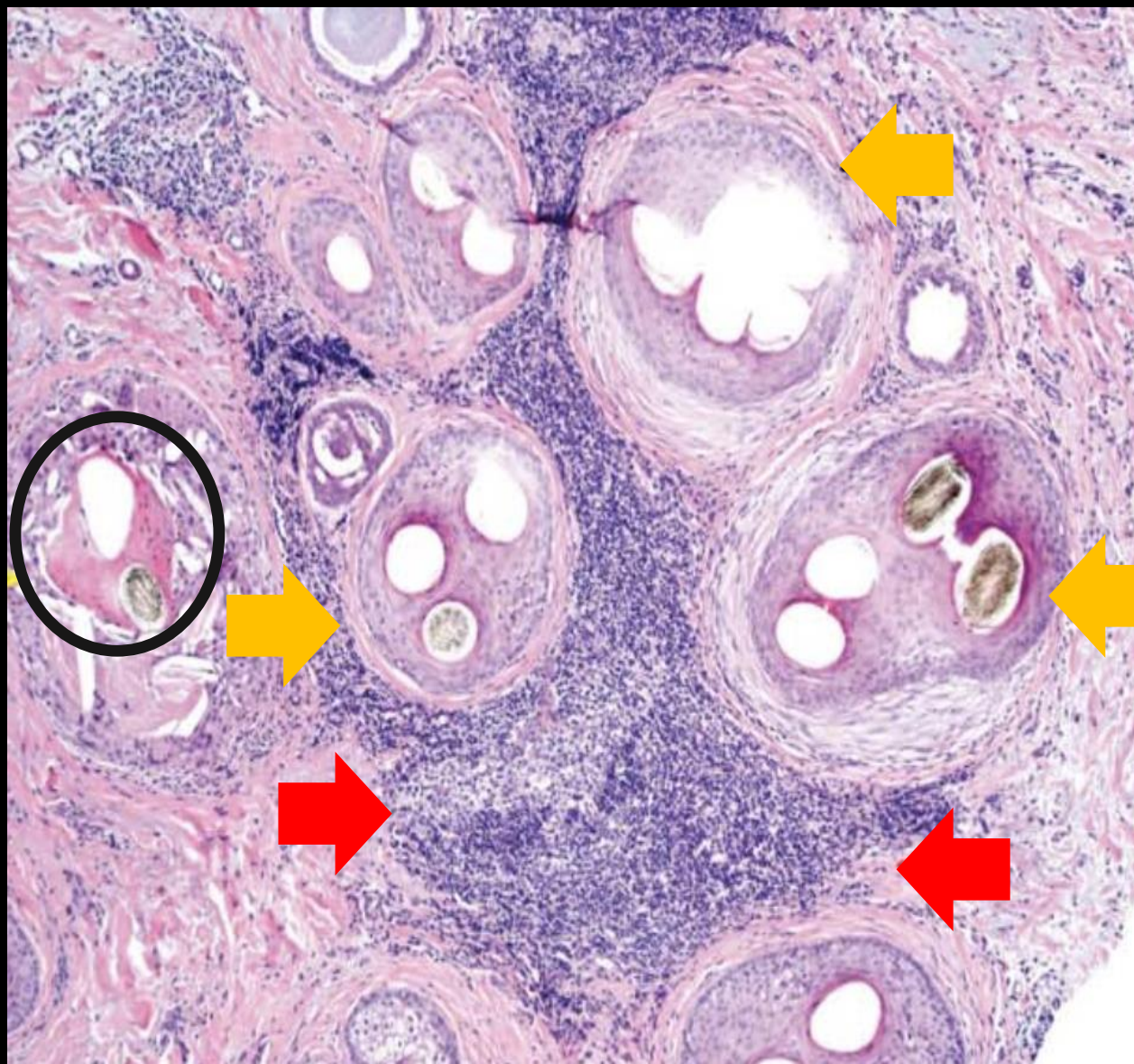

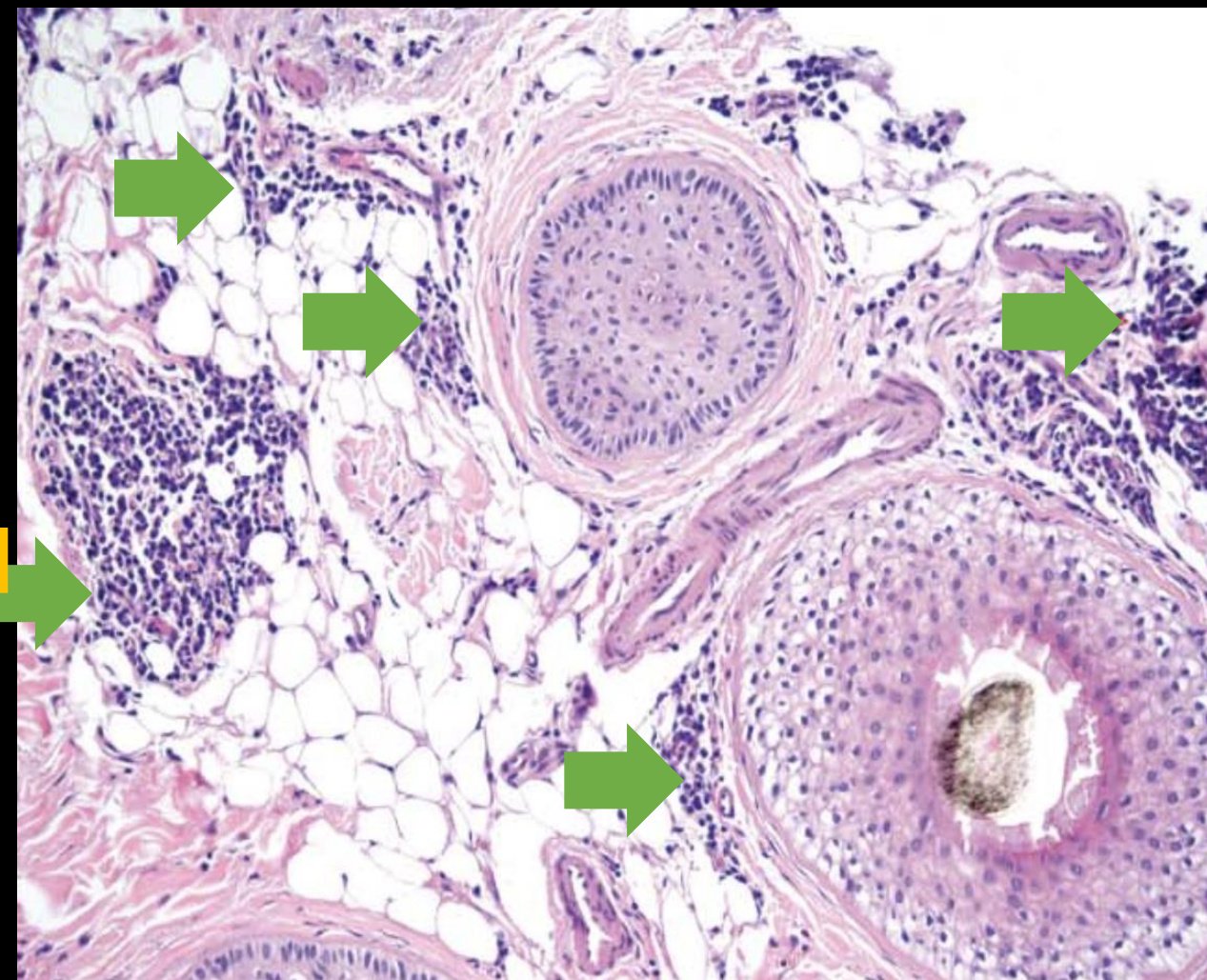

Egger A, Stojadinovic O, Miteva M. Folliculitis Decalvans and Lichen Planopilaris Phenotypic Spectrum-A Series of 7 New Cases With Focus on Histopathology. *Am J Dermatopathol*. 2020 Mar;42(3):173-177.

➤ Dermatol Ther. 2020 Nov;33(6):e14051. doi: 10.1111/dth.14051. Epub 2020 Aug 13.

Lymecycline as a treatment option for dissecting cellulitis and folliculitis decalvans

Daniel Fernandes Melo¹, Carla Jorge Machado², Naiara Luiza Bordignon³,
Letícia Liberino da Silva⁴, Paulo Müller Ramos⁵

Comment

➤ J Dtsch Dermatol Ges. 2019 Nov;17(11):1177-1178. doi: 10.1111/ddg.13978.

Impressive response of erosive pustular dermatosis of the scalp to lymecycline monotherapy

Roberto Maglie¹, Lavinia Quintarelli¹, Marzia Caproni¹, Emiliano Antiga¹



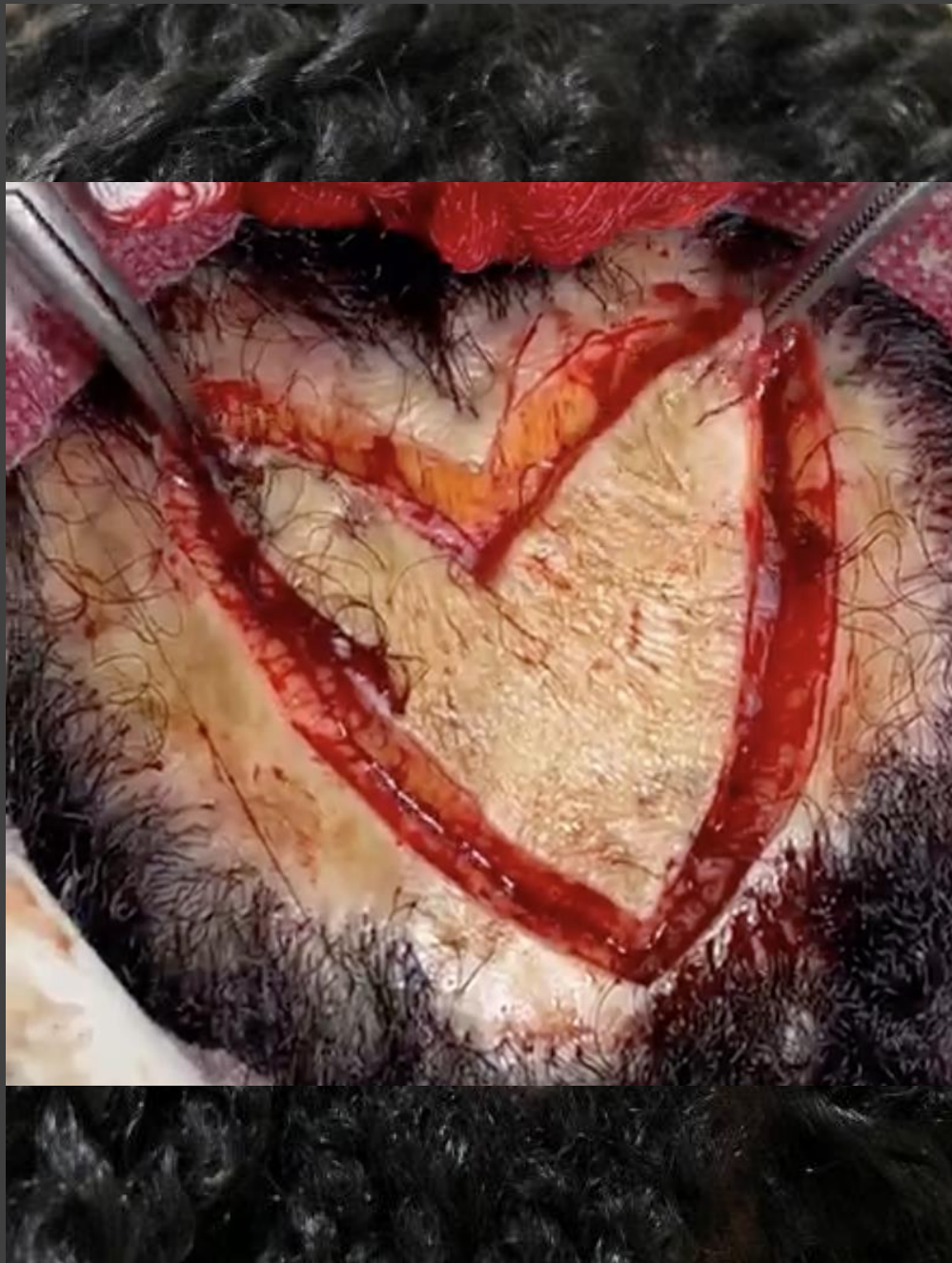

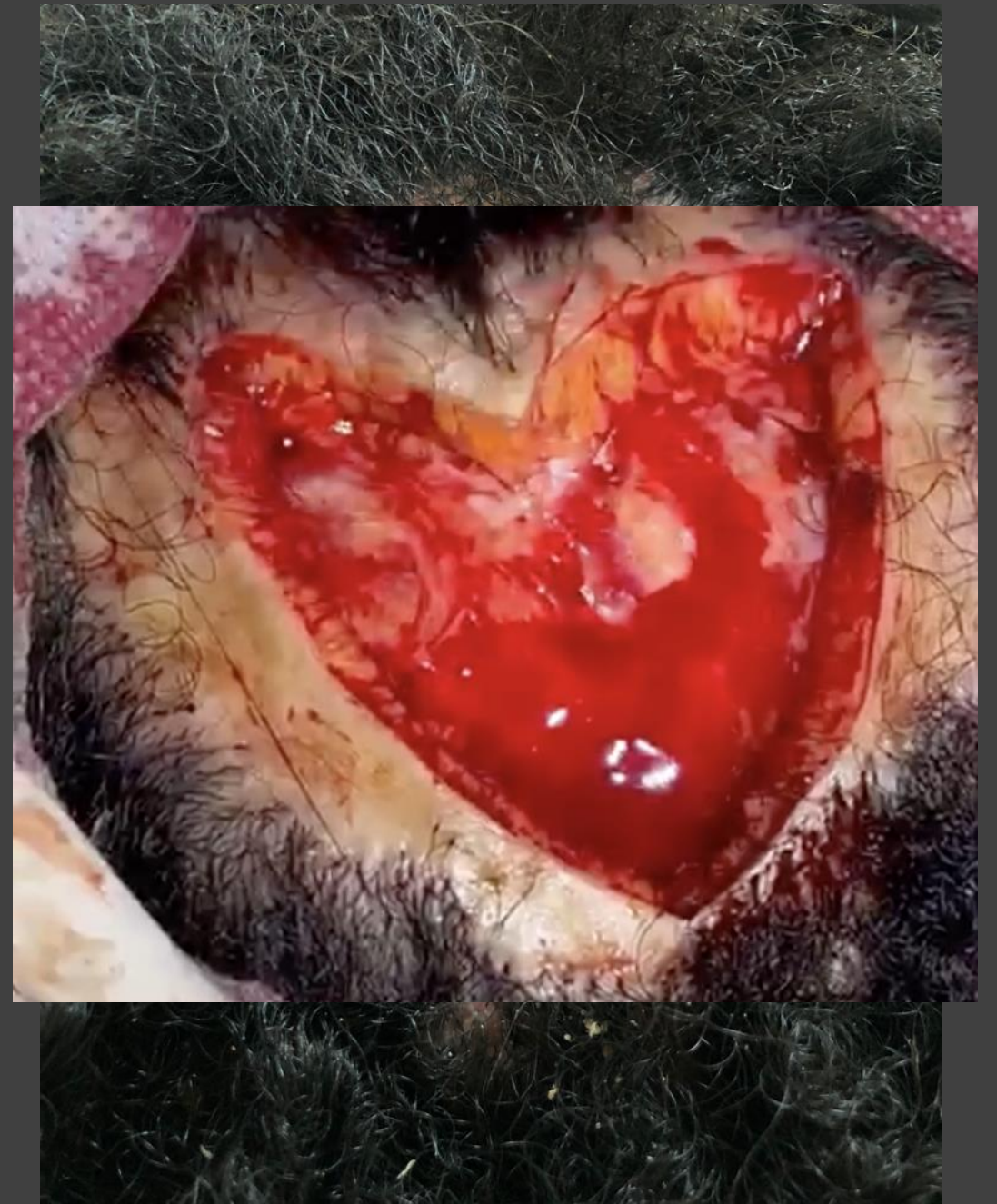

JEADV

Journal of The European Academy of Dermatology and Venereology

EADV

LETTER TO THE EDITOR

Folliculitis decalvans and lichen planopilaris phenotypic spectrum: case report of two pediatric cases

Paulo Müller Ramos✉, Daniel Fernandes Melo, Luciana Rodino Lemes, Giovana Alcantara, Hélio Amante Miot, Marcelo Rosandiski Lyra, Thiago Jeunon de Sousa Vargas

First published: 20 May 2021 | <https://doi.org/10.1111/jdv.17379>

Save

Email

Send to

Sorted by: Best match

Display options ⚙

MY NCBI FILTERS

6 results

Page 1 of 1

RESULTS BY YEAR



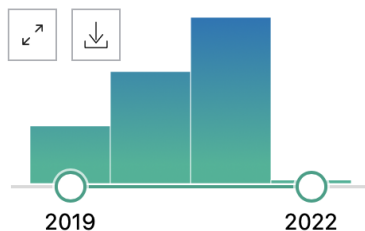

TEXT AVAILABILITY

- ☐ Abstract
- ☐ Free full text
- ☐ Full text

ARTICLE ATTRIBUTE



1

Folliculitis Decalvans and Lichen Planopilaris Phenotypic Spectrum-A Series of 7 New Cases With Focus on Histopathology.

Cite

Egger A, Stojadinovic O, Miteva M.

Share

Am J Dermatopathol. 2020 Mar;42(3):173-177. doi: 10.1097/DAD.0000000000001595.

PMID: 31855586

BACKGROUND: **Folliculitis decalvans** (FD) and **lichen planopilaris** (LPP) are classified as neutrophilic and lymphocytic cicatricial alopecias according to the North American Hair Research Society. Recently, a clinical **phenotype** combining concomitan ...



2

Folliculitis decalvans and lichen planopilaris phenotypic spectrum: case report of two paediatric cases.

Cite

Ramos PM, Melo DF, Lemes LR, Alcantara G, Miot HA, Lyra MR, Vargas TJS.

Share

J Eur Acad Dermatol Venereol. 2021 Oct;35(10):e674-e676. doi: 10.1111/jdv.17379. Epub 2021 Jun 9.

PMID: 34014598 No abstract available.

Agradecimentos

Paulo Muller
Marcelo Lyra



CENTRO DE ESTUDOS
DE TRICOLOGIA - UERJ





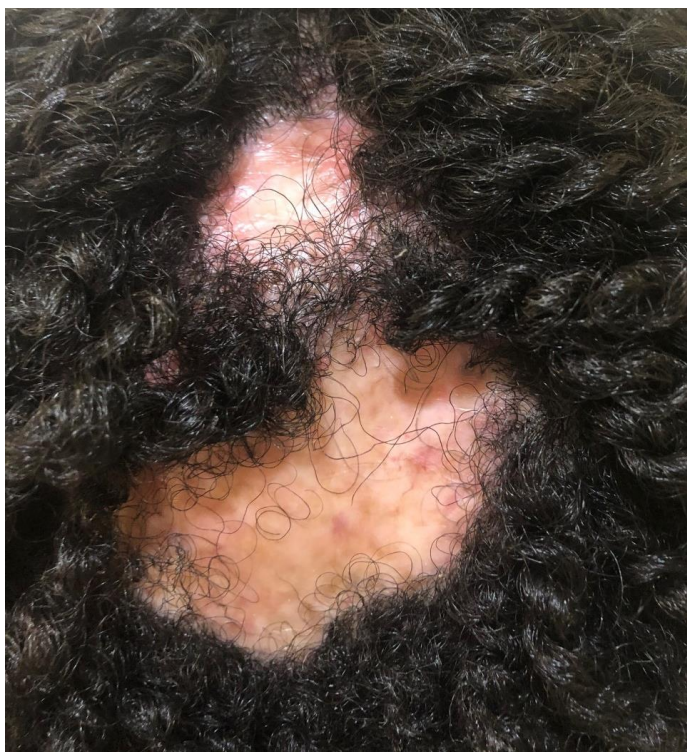

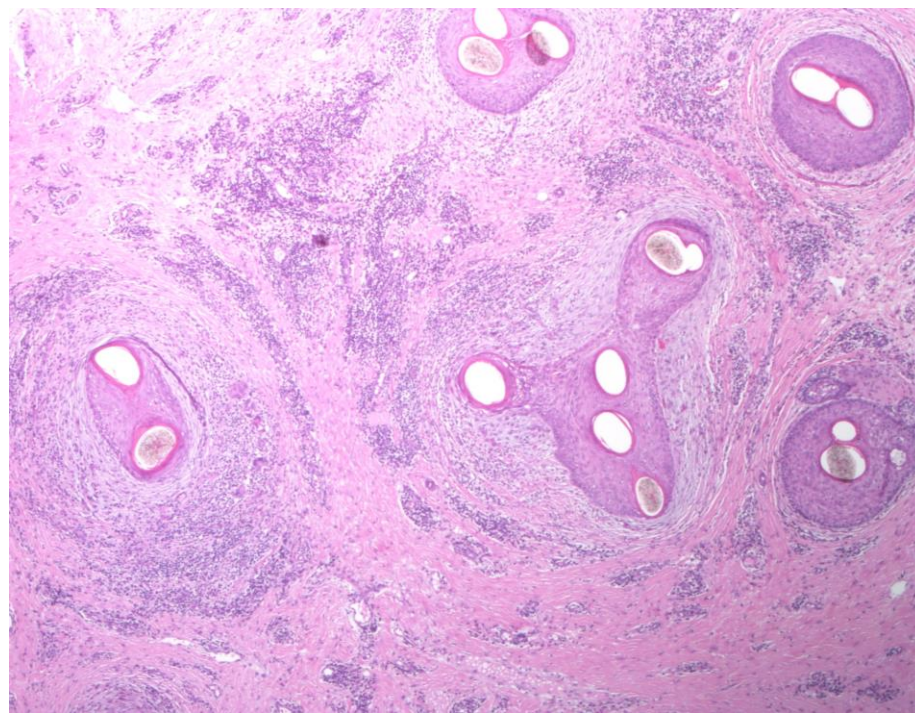

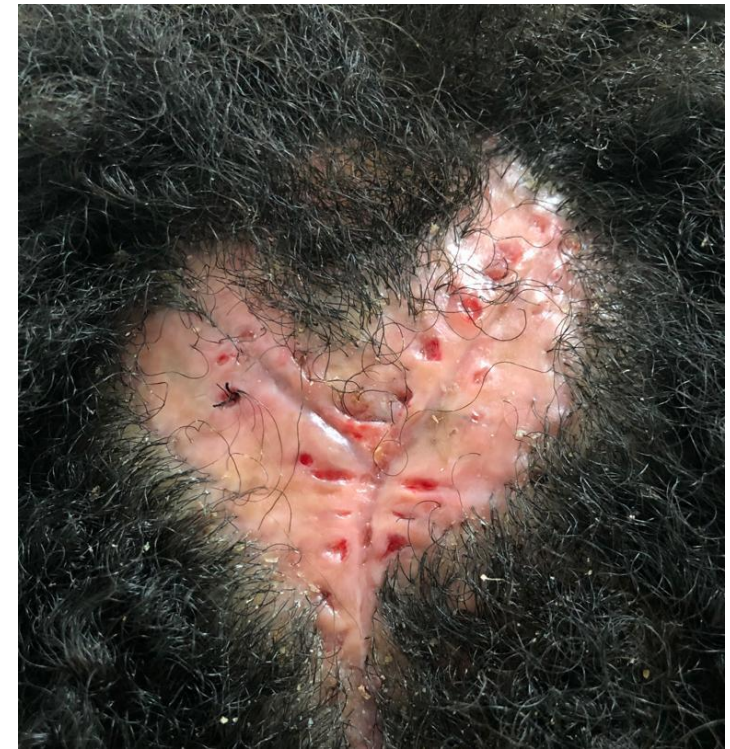

Obrigado!

alvd@live.com